CASE REPORT

Open Access

Basilar artery occlusion presenting as sudden bilateral deafness: a case report



Tomoya Kinouchi^{1*}, Keisuke Ishitani², Shinichi Uyama¹, Tadashi Miyamoto¹, Naomi Fujimoto³ and Hiromi Ueta¹

Abstract

Background: Most sudden-onset hearing loss is due to otolaryngologic- and very rarely to cerebrovascular disease. We report a woman with sudden bilateral sensorineural hearing loss. This case suggests that even in the absence of brainstem or cerebellar signs, magnetic resonance imaging (MRI) and MR angiography (MRA) should be performed since such studies may reveal signs of life-threatening vertebrobasilar artery occlusion.

Case presentation: A 73-year-old Japanese woman with a history of hypertension, hyperlipidemia, and atrial fibrillation who suffered bilateral deafness with vertigo and vomiting was transferred from a local hospital to our department. On admission her consciousness was clear and vertigo was absent. Neurological examination revealed only bilateral sensorineural hearing loss. Head computed tomography (CT) returned no significant findings. The next morning she gradually developed severe drowsiness. Diffusion-weighted MRI demonstrated acute cerebral infarction in the brainstem and bilateral cerebellum; MRA showed basilar artery occlusion due to a cardioembolic thrombus. Revascularization was obtained by endovascular treatment. However, her condition worsened progressively during the following hours. CT revealed new brainstem lesions, massive cerebellar swelling, and obstructive hydrocephalus. She died on the second day after her admission.

Conclusions: When hearing loss is due to vertebrobasilar occlusive disease, the prognosis is very poor. We suggest that vertebrobasilar stroke be suspected in patients with bilateral sensorineural hearing loss who present with risk factors for stroke such as atrial fibrillation and other neurologic signs.

Keywords: Sudden bilateral deafness, Bilateral sensorineural hearing loss, Vertebrobasilar artery occlusion, Endovascular treatment

Introduction

The prognosis of patients with sudden-onset sensorineural hearing loss, an inner ear disorder, is relatively good. It tends to be due to idiopathic sudden deafness, Meniere's disease, or a perilymphatic fistula. More rarely it is attributable to vertebrobasilar ischemia. The incidence of vertebrobasilar ischemia in sudden sensorineural hearing loss is approximately 1.2% [1]. The anterior-inferior

Kitajyosanjima-cho, Tokushima 770-0812, Japan

Full list of author information is available at the end of the article



cerebellar artery (AICA) which originates from the basilar artery (BA) is implicated in acute audiovestibular dysfunction. Sudden bilateral deafness due to AICA ischemia is associated with multiple brainstem signs or symptoms and rarely with a single factor.

When hearing loss is due to vertebrobasilar occlusion, the prognosis is very poor. We report a woman who presented with only bilateral hearing loss without vertigo and vomiting. Consequently, initially we did not suspect specific anomalies including vertebrobasilar impairment. However, angiography revealed occlusion of lower third of the BA. Based on the experience reported here, we suggest that patients with sudden bilateral hearing

© The Author(s) 2021. **Open Access** This article is licensed under a Creative Commons Attribution 4.0 International License, which permits use, sharing, adaptation, distribution and reproduction in any medium or format, as long as you give appropriate credit to the original author(s) and the source, provide a link to the Creative Commons licence, and indicate if changes were made. The images or other third party material in this article are included in the article's Creative Commons licence, unless indicated otherwise in a credit line to the material. If material is not included in the article's Creative Commons licence and your intended use is not permitted by statutory regulation or exceeds the permitted use, you will need to obtain permission directly from the copyright holder. To view a copy of this licence, visit http://creativecommons.org/fuelcdomain/zero/1.0/) applies to the data made available in this article, unless otherwise stated in a credit line to the data.

^{*}Correspondence: k-tomoya@xg8.so-net.ne.jp

¹ Department of Neurosurgery, Tokushima Municipal Hospital, 2-34,

loss be subjected to MRI and MRA studies because they may reveal signs of life-threatening vertebrobasilar artery occlusive disease.

Case presentation

A 73-year-old Japanese woman with a history of hypertension, hyperlipidemia, and atrial fibrillation (AF) with a CHA2DS2-VASC score of 3 developed bilateral hearing loss with vertigo and vomiting and was brought to a local hospital. Her home medications included 5 mg daily of atorvastatin. The diagnosis was sudden deafness and she was transferred to our emergency department. At that time her consciousness was clear. She had no significant family, social, environmental, or employment history. She did not smoke or take alcohol. Her blood pressure was 147/72 mmHg, her pulse rate was 78 beats/minute with AF, and her temperature 36.8 °C. One year earlier she interrupted anticoagulant therapy because she experienced recurrent epistaxis.

She reported only bilateral hearing loss without vertigo and vomiting. Dysarthria, weakness, ataxia, diplopia, dysphagia, and Horner syndrome were absent. As computed tomography (CT) returned no specific findings (Fig. 1) she returned home and was scheduled for audiometry on the next day.

The next morning her consciousness decreased progressively and she returned to our hospital. At the time of admission she was severely drowsy. Her Glasgow Coma Scale (GCS) score was 7 (E2V1M4) and the National Institute of Health Stroke Scale (NIHSS) score was 33. We found the normal pupil reflexes, symmetrical facial responses and withdrawal of both arms and legs to painful stimuli. Her general physical examination was unremarkable. Her blood pressure was 170/90 mmHg, her pulse rate was 80/minute with AF, and her temperature 36.4 °C. Her laboratory test results showed a white blood cell count of 8.8×10^9 /l, hemoglobin of 14.7 g/dl, platelet count of 268×10^9 /l, blood urea nitrogen 11.3 mg/dl, and creatinine of 0.58 mg/dl, as well as a normal liver function test result. Diffusion-weighted imaging (DWI) revealed acute multifocal lesions involving the bilateral cerebellar hemispheres and pons and the posterior circulation. The DWI posterior circulation Acute Stroke Prognosis Early CT Score (DWI-pc-ASPECTS) was 7 (Fig. 2a, b). The susceptibility vessel sign was noted in the BA on T2*-weighted images (Fig. 2c). Magnetic resonance angiography (MRA) and 3D CT angiography (CTA) showed occlusion of the V3-4 segments of the bilateral vertebral arteries (VA) and the BA (Fig .2d, e). As conservative treatment was thought to be ineffective we started edaravone infusion (30 mg intravenously, twice a day) and performed endovascular treatment.

Transfemoral cerebral angiography showed occlusion of the V4 segment of the left VA just proximal to its union with the BA (Fig. 3a, b). Left common carotid angiography demonstrated retrograde blood flow into the BA and the bilateral superior cerebellar artery (SCA) via the left posterior communicating artery (PcomA); the proximal side was obstructed to the union area. Two-pass 5MAX ACE (Penumbra Inc., Alameda, USA) using a direct aspiration first-pass technique was successful. While the BA trunk was completely reperfused, the right AICA and SCA remained occluded (Fig. 3c).

Her past history of untreated AF and current angiographic findings strongly suggested a cardioembolic thrombus-induced basilar artery occlusion; we did not perform echocardiography. Postoperatively she was comatose; brain CT showed a large brainstem infarct and upward herniation (Fig. 4) and she died on the second day after admission. Whole body and brain autopsy was not performed.

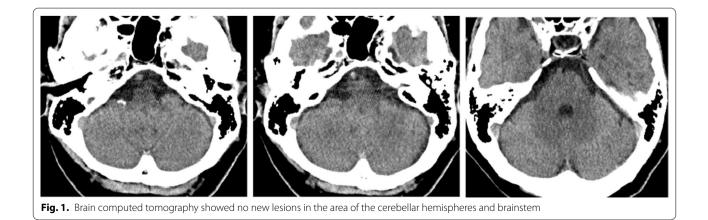

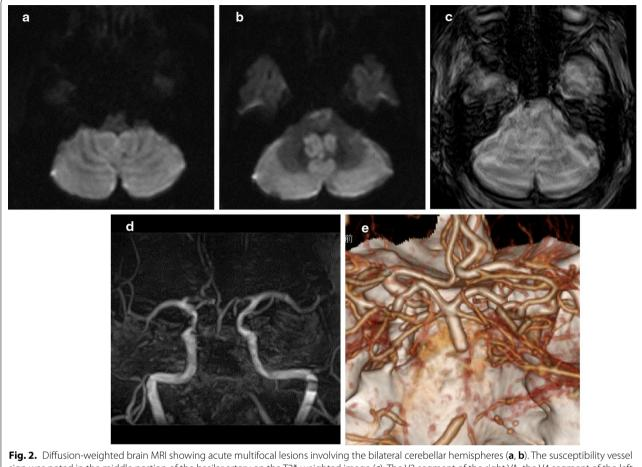

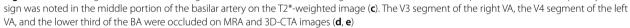

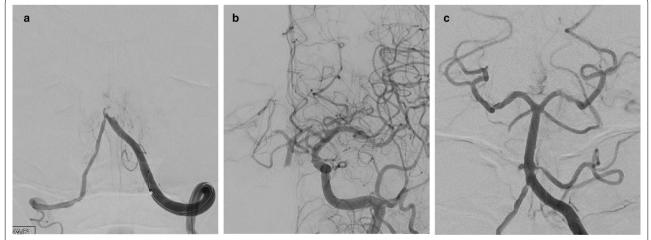

Fig. 3. Anteroposterior left vertebral angiography revealed BA trunk occlusion (**a**). Anteroposterior left common carotid angiograms showed reverse flow into the BA and SCA through the PcomA (**b**). Post-thrombectomy, the last anteroposterior left vertebral angiogram demonstrated total recanalization of the BA trunk and residual occlusion of the right AICA and SCA (**c**)

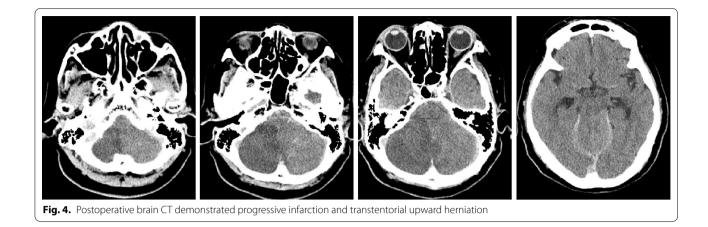

Discussion

We showed a woman who presented with only bilateral hearing loss without vertigo and vomiting caused by embolic occlusion of lower third of the BA. When hearing loss is due to vertebrobasilar occlusion, the prognosis is very poor. We suggest that patients with sudden bilateral hearing loss be subjected to MRI and MRA studies because they may reveal signs of life-threatening vertebrobasilar artery occlusive disease.

Sudden-onset sensorineural hearing loss usually suggests an inner ear disorder, e.g. Meniere disease, acute labyrinthitis, autoimmune inner ear disease, or a perilymphatic fistula. Most sudden-onset sensorineural hearing loss is unilateral. The reported incidence of vertebrobasilar ischemia in patients with sudden sensorineural hearing loss is approximately 1.2–8.0% [1, 2]. Vertebrobasilar artery occlusion was implicated in 6% of patients with acute sensorineural hearing loss [3]; 1.4% of patients with vertebrobasilar impairment presented with bilateral hearing loss [4]. Strokes associated with BA occlusion elicit numerous neurological symptoms or signs. Huang *et al.* [4] reported 7 patients with bilateral sudden deafness due to vertebrobasilar occlusive disease, 4 of them suffered vertigo only at onset. We suspect that vertebrobasilar ischemia is often overlooked.

Our patient had no symptoms of brainstem and cerebellar involvement. Among vascular causes, ischemic stroke in the territory of the AICA, a branch of the BA, is the leading cause of sensorineural hearing loss [5, 6]. Usually the internal auditory artery (IAA) originates from the AICA and the inner ear receives its sole supply from the IAA. Strokes in the AICA territory have been shown to be associated with occlusion of a BA branch [7–9]. At the time of admission to our hospital, our patient presented with only bilateral hearing loss without vertigo and vomiting, consequently, initially we did not suspect specific anomalies including vertebrobasilar impairment. However, angiography revealed occlusion of lower third of the BA.

Misery perfusion in the bilateral AICA territories was due to insufficient supply from the PcomA-mediated retrograde collateral pathway. Because the inner ear requires a high-energy metabolism and the IAA is an end artery with little collateral circulation from the otic capsule, the inner ear is particularly vulnerable to ischemia [10–14]. The vestibular structure is relatively well supplied by a rich network of anastomosing vessels from the posterior inferior cerebellar artery (PICA), the SCA, and the VA [15-17]. AICA hypoperfusion associated with BA occlusion can result in selective damage and elicit cochlear dysfunction, leading to bilateral sensorineural hearing loss. Our patient suffered acute progression of ischemia to the bilateral cerebellum and the pons of the posterior circulation and she manifested severe symptoms of brainstem involvement.

Many patients with vertebrobasilar occlusive disease have a poor outcome and experience truncal ataxia, quadriplegia, locked-in syndrome, coma, and death [4, 18, 19]. Before the onset of transient vertigo, nausea and/ or tinnitus, 8-16% of patients with AICA territory infarction manifest acute audiovestibular disturbance [4, 11, 20]. Therefore, especially older patients with suddenonset sensorineural hearing loss and episodic central nervous system symptoms or signs and a history of atherosclerosis or embolism must be carefully evaluated. Our patient had a history of untreated AF. The delivery of recombinant tissue plasminogen activator (rtPA) has been the standard of care in patients with acute ischemic stroke. However, rtPA must be administered within 4.5 h of stroke onset. To address acute ischemic stroke due to intracranial large-vessel occlusion, endovascular treatment by mechanical thrombectomy has been recommended [21, 22]. A meta-analysis [23] found that endovascular thrombectomy was effective when performed within 6-24 h after the onset of ischemic stroke as long as the region was still ischemic and not yet infarcted. There is no sufficient evidence for the effectiveness of this treatment in patients with BA occlusion. We found no recommendations for using both rtPA and endovascular thrombectomy at the posterior circulation in our patient. Yoon *et al.* [24] and Kim *et al.* [25] reported that they obtained a good clinical outcome when they treated patients with a DWI-pc-ASPECTS of 6 or less by endovascular reperfusion therapy. Although endovascular treatment revascularized the vertebrobasilar artery in our patient, it was too late to prevent the expansion of irreversible ischemic damage. We suggest that the early diagnosis and proper management of audiovestibular events may provide a window to prevent the progression of infarction to larger areas of the posterior circulation.

Conclusion

Ours is a rare case of sudden bilateral sensorineural hearing loss due to embolic occlusion of the vertebrobasilar artery, the AICA, and the PICA. The delayed diagnosis of ischemic stroke in the posterior circulation can be life-threatening. Therefore, an early diagnosis and the proper management of hearing impairment may provide a window to prevent the progression of infarction to larger areas of the brainstem and cerebellum. Clinicians must consider the possibility of vertebrobasilar occlusive disorder especially in patients with sudden bilateral hearing impairment, with risk factors for stroke and the manifestation of other neurologic signs.

Acknowledgements

Not applicable.

Authors' contributions

KI, SU, TM, NF, and HU participated in the patient management. All authors read and approved the final manuscript.

Funding

None.

Availability of data and materials Not applicable.

Ethics approval and consent to participate

Not applicable.

Consent for publication

Written informed consent was obtained from the patient for publication of this case report and any accompanying images. A copy of the written consent is available for review by the Editor-in-Chief of this journal.

Competing interests

The authors declare that they have no competing interests.

Author details

¹ Department of Neurosurgery, Tokushima Municipal Hospital, 2-34, Kitajyosanjima-cho, Tokushima 770-0812, Japan. ² Department of Otolaryngology, Takamatsu Red Cross Hospital, Kagawa, Japan. ³ Department of Neurosurgery, Tokushima Kensei Hospital, Tokushima, Japan.

Received: 4 May 2020 Accepted: 3 November 2020 Published online: 02 March 2021

References

- Sauvaget E, Kici S, Petelle B, Kania R, Chabriat H, Herman P, et al. Vertebrobasilar occlusive disorders presenting as sudden sensorineural hearing loss. Laryngoscope. 2004;114:327–32.
- Lee H, Baloh RW. Sudden deafness in vertebrobasilar ischemia: clinical features, vascular topographical patterns and long-term outcome. J Neurol Sci. 2005;228:99–104.
- Ferbert A, Brückmann H, Drummen R. Clinical features of proven basilar artery occlusion. Stroke. 1990;21:1135–42.
- Huang MH, Huang CC, Ryu SJ, Chu NS. Sudden bilateral hearing impairment in vertebrobasilar occlusive disease. Stroke. 1993;24:132–7.
- Lee H. Neuro-otological aspects of cerebellar stroke syndrome. J Clin Neurol. 2009;5:65–73.
- 6. Lee H, Sohn SI, Jung DK, Cho YW, Lim JG, Yi SD, et al. Sudden deafness and anterior inferior cerebellar artery infarction. Stroke. 2002;33:2807–12.
- Amarenco P, Rosengart A, DeWitt LD, Pessin MS, Caplan LR. Anterior inferior cerebellar artery territory infarcts Mechanisms and clinical features. Arch Neurol. 1993;50:154–61.
- Caplan LR. Intracranial branch atheromatous disease: a neglected, understudied, and underused concept. Neurology. 1989;39:1246–50.
- Caplan LR, Rosenbaum AE. Role of cerebral angiography in vertebrobasilar occlusive disease. J Neurol Neurosurg Psychiatry. 1975;38:601–12.
- 10. Grad A, Baloh RW. Vertigo of vascular origin. Clinical and electronystagmographic features in 84 cases. Arch Neurol. 1989;46:281–4.
- Kim HA, Lee H. Recent advances in understanding audiovestibular loss of a vascular cause. J Stroke. 2017;19:61–6.
- 12. Kim JS, Lee H. Inner ear dysfunction due to vertebrobasilar ischemic stroke. Semin Neurol. 2009;29:534–40.
- Lee H, Kim JS, Chung EJ, Yi HA, Chung IS, Lee SR, et al. Infarction in the territory of anterior inferior cerebellar artery: Spectrum of audiovestibular loss. Stroke. 2009;40:3745–51.
- Oas JG, Baloh RW. Vertigo and the anterior inferior cerebellar artery syndrome. Neurology. 1992;42:2274–9.
- Lee H, Cho YW. Auditory disturbance as a prodrome of anterior inferior cerebellar artery infarction. J Neurol Neurosurg Psychiatry. 2003;74:1644–8.
- Mazzoni A. Internal auditory artery supply to the petrous bone. Ann Otol Rhinol Laryngol. 1972;81:13–21.
- Mazzoni A. Internal auditory canal arterial relations at the porus acusticus. Ann Otol Rhinol Laryngol. 1969;78:797–814.
- Kim E, Son MK, Kang CK, Lee YB. Vertebrobasilar occlusion presenting as sudden isolated bilateral sensorineural hearing loss: case report. J Cerebrovasc Endovasc Neurosurg. 2013;15:225–8.
- Toyoda K, Hirano T, Kumai Y, Fujii K, Kiritoshi S, Ibayashi S. Bilateral deafness as a prodromal symptom of basilar artery occlusion. J Neurol Sci. 2002;193:147–50.
- Kim JS, Cho KH, Lee H. Isolated labyrinthine infarction as a harbinger of anterior inferior cerebellar artery territory infarction with normal diffusionweighted brain MRI. J Neurol Sci. 2009;278:82–4.
- Berkhemer OA, Fransen PS, Beumer D, MR CLEAN Investigators, et al. A randomized trial of intraarterial treatment for acute ischemic stroke. N Engl J Med. 2015;372:11–20.
- 22. Saver JL, Goyal M, Bonafe A, SWIFT PRIME Investigators, et al. Stent-retriever thrombectomy after intravenous t-PA vs. t-PA alone in stroke. N Engl J Med. 2015;372:2285–95.
- Nogueira RG, Jadhav AP, Haussen DC, DAWN Trial Investigators, et al. Thrombectomy 6 to 24 hours after stroke with a mismatch between deficit and infarct. N Engl J Med. 2018;378:11–21.
- Yoon W, Kim SK, Heo TW, Baek BH, Lee YY, Kang HK. Predictors of good outcome after stent-retriever thrombectomy in acute basilar artery occlusion. Stroke. 2015;46:2972–5.
- Kim JG, Lee D, Choi JC, Song Y, Lee DH, Suh DC. DWI-pc-ASPECT score in basilar artery occlusion: is 6 points or less always indicative of a bad outcome? Interv Neuroradiol. 2019;25:371–9.

Publisher's Note

Springer Nature remains neutral with regard to jurisdictional claims in published maps and institutional affiliations.