

CORRECTION

Open Access

# Correction to: Nevus of Ota – an intraoral presentation: a case report



Jennifer Maguire<sup>1\*</sup> and Deborah Holt<sup>2</sup>

## Correction to: Med Case Reports

<https://doi.org/10.1186/s13256-019-2101-0>

In the publication of this article [1], the figures were accidentally omitted due to an error. This has now been updated in the original article within the Case presentation section.

### Author details

<sup>1</sup>Our Lady's Children's Hospital Crumlin, Dublin, Ireland. <sup>2</sup>Oral Medicine Department, Liverpool University Dental Hospital, Liverpool, UK.

Received: 7 June 2019 Accepted: 7 June 2019

Published online: 07 August 2019

### Reference

1. Maguire J, Holt DJ. Nevus of Ota – an intraoral presentation: a case report. *Med Case Reports*. 2019;13:174. <https://doi.org/10.1186/s13256-019-2101-0>

\* Correspondence: [jenmag48@hotmail.co.uk](mailto:jenmag48@hotmail.co.uk); [jennifer.maguire@olchc.ie](mailto:jennifer.maguire@olchc.ie)

<sup>1</sup>Our Lady's Children's Hospital Crumlin, Dublin, Ireland

Full list of author information is available at the end of the article



© The Author(s). 2019 **Open Access** This article is distributed under the terms of the Creative Commons Attribution 4.0 International License (<http://creativecommons.org/licenses/by/4.0/>), which permits unrestricted use, distribution, and reproduction in any medium, provided you give appropriate credit to the original author(s) and the source, provide a link to the Creative Commons license, and indicate if changes were made. The Creative Commons Public Domain Dedication waiver (<http://creativecommons.org/publicdomain/zero/1.0/>) applies to the data made available in this article, unless otherwise stated.



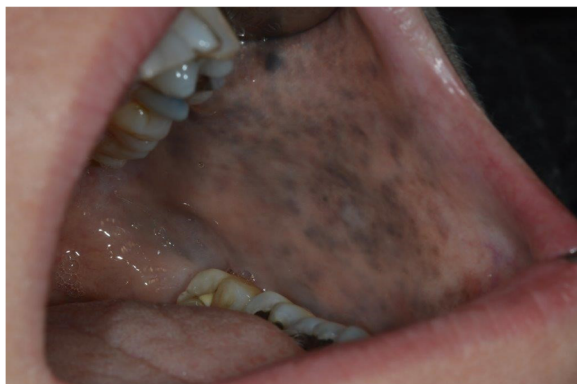

**Fig. 1** Naevus of Ota affecting the left buccal mucosa



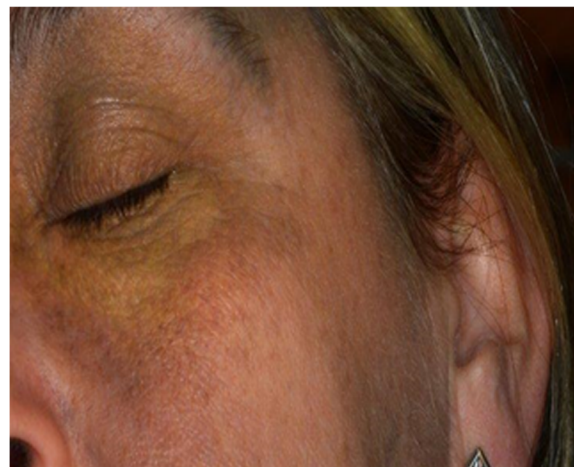

**Fig. 4** Post laser scarring in the left Infra-Orbital region



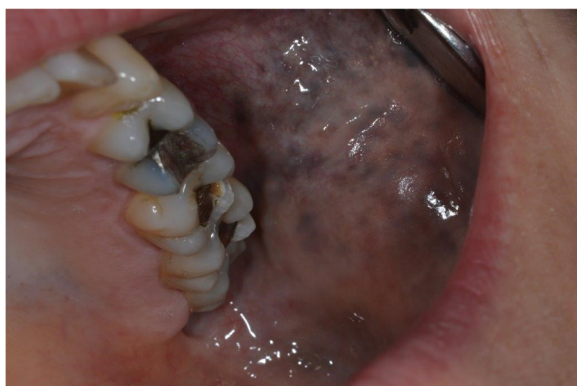

**Fig. 2** Naevus of Ota affecting the left buccal mucosa and palate



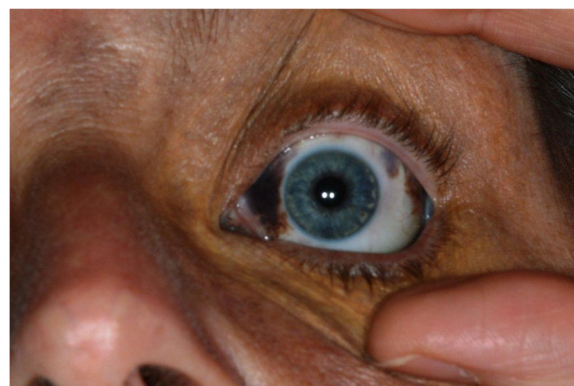

**Fig. 5** Naevus of Ota affecting the sclera of the left eye and post laser scarring



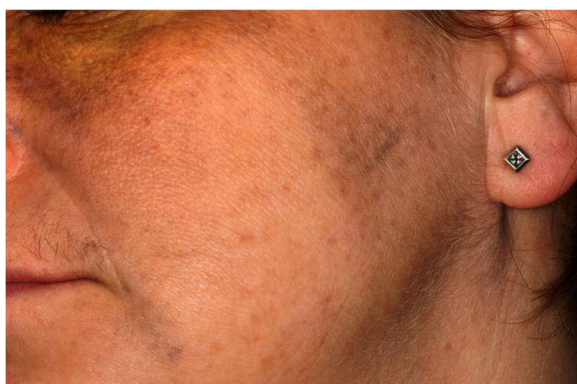

**Fig. 3** Naevus of Ota affecting the left Infra-Orbital and Zygomatic region