# **CASE REPORT**

**Open Access** 

# Congenital basal meningoceles with different outcomes: a case series



Satomi Okano<sup>\*</sup>, Ryosuke Tanaka, Akie Okayama, Etsushi Tsuchida, Fumikatsu Nohara, Nao Suzuki, Toshio Okamoto, Ken Nagaya, Satoru Takahashi and Hiroshi Azuma

### Abstract

**Background:** Basal meningoceles are rare congenital defects and often clinically occult until they result in life-threatening complications. Therefore, it is important to know the diagnostic clues to early diagnosis.

**Case presentation:** We describe three cases of congenital basal meningocele in a 3-year-old Japanese boy, a 1-month-old Japanese baby boy, and a 10-month-old Japanese baby girl. One of our patients died of sepsis due to traumatic rupture of the meningocele during nasal suction. His meningocele remained undiagnosed until it resulted in the fatal complication. The other patients underwent surgical repair without any complications. Their meningoceles were complicated by midfacial anomalies including cleft palate and hypertelorism, or a sign of nasal obstruction such as snoring.

**Conclusions:** These clinical features may be a clue to the early diagnosis of congenital basal meningocele, which enables its safe preoperative management and provides an opportunity for surgical repair before the condition results in serious complications.

Keywords: Basal meningocele, Meningitis, Suction, Midfacial anomalies, Snore

#### Background

Basal meningoencephalocele is a rare congenital anomaly characterized by the herniation of brain tissue through the skull, with an incidence of 1 per 40,000 live births [1]. Southeast Asia is an endemic focus with an incidence of 1 per 6000 live births [2]. Compared with other encephaloceles, meningoceles contain meninges only and are classified according to the location of the bony defect: sphenoethmoidal, transethmoidal, transsphenoidal, spheno-orbital, and sphenomaxillary [3]. Congenital basal meningoceles are often clinically occult; however, a diagnosis makes it possible to perform the necessary surgical repair or prevent fatal episodes of meningitis. We report three cases of Japanese patients with congenital basal meningocele. In one of our patients, the basal meningocele remained undiagnosed and nasal suction caused traumatic cerebrospinal fluid (CSF) leaks resulting in fatal septic shock. The other patients underwent surgical repairs without any complications.

\* Correspondence: s-okano@ceres.dti.ne.jp

Department of Pediatrics, Asahikawa Medical University, 2-1-1-1 Midorigaoka-Higashi, Asahikawa, Hokkaido 078-8510, Japan

## **Case presentation**

#### Patient 1

Our patient was a 3-year-old Japanese boy who was born to non-consanguineous parents. A prenatal ultrasonographic examination revealed hydrocephalus and midline cleft lip. After birth he was found to have median cleft lip and palate, atresia of the anus, and micropenis. He also had facial dysmorphism including hypertelorism and a saddle nose (Fig. 1a). Brain magnetic resonance imaging (MRI) revealed agenesis of the corpus callosum and gyral malformations. Chromosomal analysis revealed a normal karyotype. His psychomotor development was severely delayed, including the absence of head control, eye pursuit, or the use of meaningful words. He required tracheostomy and 24-hour ventilation assistance owing to refractory epilepsy and repeated aspiration pneumonia. Because of feeding problems resulting from difficulties in swallowing, he was fed through a gastrostomy tube.

His mother performed nasal suction at home, and shortly thereafter found continuous discharge of clear water from one side of his nose. He was transferred to our hospital. At admission, he was in shock and comatose. His white blood cell count of  $18,600/\mu$ L and C-



© The Author(s). 2017 **Open Access** This article is distributed under the terms of the Creative Commons Attribution 4.0 International License (http://creativecommons.org/licenses/by/4.0/), which permits unrestricted use, distribution, and reproduction in any medium, provided you give appropriate credit to the original author(s) and the source, provide a link to the Creative Commons license, and indicate if changes were made. The Creative Commons Public Domain Dedication waiver (http://creativecommons.org/publicdomain/zero/1.0/) applies to the data made available in this article, unless otherwise stated.

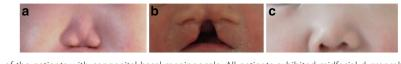

Fig. 1 Facial appearance of the patients with congenital basal meningocele. All patients exhibited midfacial dysmorphism including hypertelorism and a broad nasal bridge. Patient 1 underwent surgical repair of cleft lip (**a**); patient 2 was born with cleft lip and palate (**b**); and patient 3 had a slightly warped left ala nasi (**c**)

reactive protein level of 6.28 mg/dL indicated bacterial infection. He was treated with meropenem and gamma globulin. Vancomycin was started until *Streptococcus pneumoniae* was isolated from blood culture. A computed tomography scan of his head demonstrated narrow ventricles, intracranial hemorrhage, and air in the lateral ventricle, suggesting the presence of a communication between the intracranial and extracranial cavities. An ethmoid defect and a frontoethmoidal meningocele were diagnosed on the basis of a retrospective review of the initial MRI (Fig. 2a). Thus, CSF rhinorrhea resulted from a traumatic rupture of the meningocele. He died on the 26th day of hospitalization because of intestinal necrosis and perforation that probably resulted from septic shock.

#### Patient 2

Our patient was a 1-month-old Japanese baby boy who is the first child of healthy, unrelated parents. He was born through an emergency caesarian section because of obstructed labor at full term. His birth weight was 2856 g and head circumference was 36.3 cm (>90th percentile). His Apgar score was 8 at 1 minute and 9 at 5 minutes; however, respiratory distress became obvious because a meningeal sac protruding through a wide cleft palate obstructed his oral cavity. Although he was intubated immediately in the operation room, he needed no more respiratory support; thus, he was extubated on admission to our neonatal intensive care unit.

A physical examination revealed hypertelorism, a broad nasal bridge, midline cleft of the palate and upper lip, and V-shaped forehead hairline (Fig. 1b). This phenotype was compatible with frontonasal dysplasia [4]. MRI demonstrated that a sphenoethmoidal meningocele protruded through a wide cleft palate and occupied his oral cavity (Fig. 2b). Laboratory tests including hormonal assessments were normal. His karyotype was 46,XY. Milk was fed through a nasogastric tube, and moisturizing gel was applied on the meningocele to prevent rupture. Surgical repair was successfully done at the age of 45 days. The meningocele was lifted into intracranial space and stitched on the cranial base closing the defect. Sutured dura matter was reinforced with free muscle flap from right temporalis. His pituitary gland was normal. He could drink milk well and was discharged at the age of 64 days.

#### Patient 3

A 10-month-old Japanese baby girl was referred to our hospital because of loud snoring. Her growth and developmental milestones were normal. A physical examination revealed hypertelorism, a slightly warped ala nasi, and a soft tissue mass in her left nasal cavity (Fig. 1c). MRI demonstrated a transethmoidal meningocele protruding into the left nasal cavity (Fig. 2c). Surgical repair was successfully done 2 months later. Skull defect repair was done using periosteum and patched with endocranium of the cerebral falx. We confirmed that the left basal skull bone

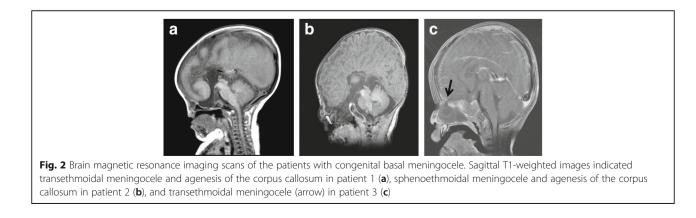

had dropped downward and the left olfactory nerve was missing. After the operation, her snoring disappeared.

#### Discussion

We reported three contrasting cases of congenital basal meningocele. The first case exhibited multiple congenital anomalies, and the meningocele remained undiagnosed until it resulted in fatal sepsis due to traumatic rupture. His watery rhinorrhea and intracranial air suggested meningitis although we could not collect spinal fluid. Meningitis is well known to be a serious complication of basal meningoceles [5] and can certainly cause death. In reality, few cases of death due to basal meningocele meningitis are reported. We searched the literature in PubMed with the terms "meningocele meningitis" (235 cases) and "basal meningocele meningitis" (8 cases); however, we could not find any patients with congenital basal meningocele who had died of meningitis except for surgical complications [6]. Our first case suggests the importance of early diagnosis and careful preoperative management of congenital basal meningoceles for such children.

Congenital basal meningoceles are often clinically occult until they result in life-threatening complications. Therefore, it is important to know the diagnostic clues to early diagnosis. All cases exhibited facial anomalies including hypertelorism and a broad nasal bridge. Two of our patients further exhibited cleft lip and palate. It is important to note that basal meningoencephalocele is often complicated by such facial dysmorphisms [7, 8]. Thus, facial midline deformities may suggest the possible defect of a skull base, and should alert clinicians about an unrecognized meningocele. In our third case, snoring was a sign of airway obstruction due to the meningocele. Noisy breathing sounds have been reported as a clue to the diagnosis [9, 10].

#### Conclusions

Our cases emphasize the potential risks of basal meningoceles. Early diagnosis of occult basal meningoceles enables their safe preoperative management and provides an opportunity for surgical repair before they result in serious complications. Facial midline deformities and signs of upper airway obstruction may be diagnostic clues to congenital basal meningoceles.

#### Abbreviations

CSF: Cerebrospinal fluid; MRI: Magnetic resonance imaging

#### Acknowledgements

We thank all the patients and their families who allowed us to publish their cases. We thank the surgeons at Asahikawa Medical University, Department of Neurosurgery (Professor Kyosuke Kamada, Dr Satoru Hiroshima, Dr Shohei Noro, Dr Natsuki Yamaguchi, and Dr Hirotaka Sato) and the Department of Otolaryngology Head and Neck Surgery (Professor Yasuaki Harabuchi, Dr. Akihiro Katada, and Dr. Yuki Komabayashi) for the operations.

#### Funding

Not applicable.

#### Availability of data and materials

Data sharing not applicable to this article as no datasets were generated or analyzed during the current study.

#### Authors' contributions

SO drafted the manuscript; RT and AO cared for the first patient; ET and FN resuscitated and stabilized the first and second patients; NS identified the third patient; TO and KN also resuscitated the first and second patients and planned their home care; ST supervised the clinical details and reviewed the final manuscript; HA helped to draft the manuscript; all the authors read and approved the final manuscript.

#### Ethics approval and consent to participate

No ethics committee is required at our institute for a case report.

#### Consent for publication

Written informed consent was obtained from the patients' legal guardians for publication of this case report and any accompanied images. A copy of the written consent is available for review by the Editor-in-Chief of this journal.

#### **Competing interests**

The authors declare that they have no competing interests.

#### **Publisher's Note**

Springer Nature remains neutral with regard to jurisdictional claims in published maps and institutional affiliations.

#### Received: 20 October 2016 Accepted: 26 October 2017 Published online: 27 December 2017

#### References

- Robert E, Harris J. Associated malformations in infants and fetuses with upper or lower neural tube defects. Teratology. 1998;57:56–63.
- Keshiri AK, Shah SR, Patadia SD, Sahu RN, Behari S. Transnasal endoscopic repair of pediatric meningoencephalocele. J Pediat Neurosci. 2016;11:42–3.
- Sharma M, Mally R, Agarval V. Spheno-orbital encephalocele: a rare entity—a case report and review of literature. Asian J Neurosurg. 2014;9:108–11.
- Sedano HO, Gorlin RJ. Frontonasal malformation as a field defect and in syndromic associations. Oral Surg Oral Med Oral Pathol. 1988;65:704–10.
- Sachdeva S, Kapoor R, Paul P, Yadav R. Recurrent meningitis with upper airway obstruction in a child: frontonasal encephalocele – a case report. J Clin Diagn Res. 2014;8:P01–2.
- Zabsonre DS, Kabre A, Haro Y. Frontoethmoidal cephalocele: our experience of eleven cases managed surgically. Pediatr Neurosurg. 2015;50:7–11.
- Mathian B, Forrester MB. Structural birth defects associated with oral clefts in Hawaii, 1986 to 2001. Cleft Palate Craniofac J. 2006;43:356–62.
- Yokota A, Matsukado Y, Fuwa I, Moroki K, Nagahiro S. Anterior basal encephalocele of the neonatal and infantile period. Neurosurgery. 1986;19: 468–78.
- Mylanus EA, Marres HA, Vietman J, Kollée LA, Freihofer HP, Thijssen HO, de Vries J, Wessenling P. Transalar sphenoidal encephalocele and respiratory distress in a neonate: a case report. Pediatrics. 1999;103:E12.
- 10. Acherman DS, Bosman DK, van der Horst CM. Sphenoethmoidal encephalocele: a case report. Cleft Palate Craniofac. 2003;40:329–33.

# Submit your next manuscript to BioMed Central and we will help you at every step:

- We accept pre-submission inquiries
- Our selector tool helps you to find the most relevant journal
- We provide round the clock customer support
- Convenient online submission
- Thorough peer review
- Inclusion in PubMed and all major indexing services
- Maximum visibility for your research

Submit your manuscript at www.biomedcentral.com/submit

