CASE REPORT

Open Access

Pyelo-hepatic abscess caused by staghorn stone infection: a case report



Octavio J. Salgado^{1,2*}, Katherine S. Pesantes-Barros^{1†}, Beatriz C. Rosales^{2†} and Lizette Espinosa-Martin^{1†}

Abstract

Background The most common source of pyogenic liver abscess is biliary tract infection. Other less common routes include the spread of bacteria from distant foci. However, direct extension of a perinephric infection focus to the liver is extremely rare.

Case report The patient was a non-diabetic, immunocompetent, 29-year-old woman of mixed race ancestry with a history of recurrent urinary tract infections who was referred to our hospital because of an ultrasound-detected liver abscess. She was initially treated with metronidazole for 20 days at the referring institution for suspected amebic abscess without improvement. On admission to our center, she was febrile and complained of a dull right upper quadrant pain. A POCUS ultrasound suggested a pyogenic abscess, probably from a staghorn calculus infection. She received meroperem and amikacin for 22 and 10 days, respectively. Repeat hemocultures showed no growth, but urine cultures were positive for Proteus sp. Complete remission of clinical and imaging findings was observed under antibiotics. The patient was referred to the urology outpatient clinic to discuss the option of radical nephrectomy.

Conclusion This case underlines the high morbidity of staghorn calculi.

Keywords Case report, Liver abscess, Staghorn calculus, Renal infection

Background

Liver abscesses consist of a collection of pus within the liver parenchyma and are generally an uncommon complication. Except in endemic regions, where the amebic etiology may be predominant [1], most liver abscesses are secondary to bacterial infection [2].

The most common source of pyogenic liver abscesses is biliary tract infection due to obstruction and inflammatory conditions [3]. Other less common routes of hepatic

[†]Katherine S. Pesantes-Barros, Beatriz C. Rosales and Lizette Espinosa-Martin contributed equally to this work.

*Correspondence:

¹ School of Medicine, Universidad Católica de Cuenca, Av. Las Americas Y Humbolt, Cuenca 010101, Azuay, Ecuador

² Department of Nephrology, University Hospital of Maracaibo.

invasion include the spread of bacteria from distant foci (apendicitis, diverticulitis, etc.) to the liver parenchyma through the portal circulation [4] or via the hepatic artery in the setting of bacteremia [5].

More rarely, a hepatic abscess may result from penetrating (infected liver biopsies) or blunt (biliary stenting in the case of malignancy) hepatic trauma [3], from miscellaneous causes such as extension from empyema of the gallbladder [6], from a subphrenic abscess or due to cholecystogastrocolonic fistula [7]. Known risk factors for liver abscess include age > 65 years, male sex, diabetes mellitus, malignancy, alcoholism, cirrhosis and liver transplantation [8]. However, direct extension of a perinephric focus of infection to the liver is extremely rare [1]. Only 3 cases have been described in a comprehensive review of the literature. We report for the first time a liver abscess as an extension of a primary renal



© The Author(s) 2023. **Open Access** This article is licensed under a Creative Commons Attribution 4.0 International License, which permits use, sharing, adaptation, distribution and reproduction in any medium or format, as long as you give appropriate credit to the original author(s) and the source, provide a link to the Creative Commons licence, and indicate if changes were made. The images or other third party material in this article are included in the article's Creative Commons licence, unless indicated otherwise in a credit line to the material. If material is not included in the article's Creative Commons licence and your intended use is not permitted by statutory regulation or exceeds the permitted use, you will need to obtain permission directly from the copyright holder. To view a copy of this licence, visit http://creativecommons.gr/licenses/by/4.0/. The Creative Commons Public Domain Dedication waiver (http://creativecommons.gr/licenses/by/4.0/. The Creative Commons Public Domain and redit line to the data.

Octavio J. Salgado

octavio.salgado@ucacue.edu.ec

Maracaibo 4001, Zulia, Venezuela

infectious focus originating from a right-sided staghorn calculus in a young, nonimmunocompromised woman.

Case report

The patient was a nondiabetic 29-year-old female of mixed racial ancestry with a history of recurrent urinary tract infections. She denied other comorbidities. She was referred to our hospital from another healthcare facility with a sonografically confirmed diagnosis of liver abscess and staghorn stone in the right kidney. She had been treated with intravenous metronidazole for 2 weeks before referral for a suspected amebic liver abscess without improvement. On admission, she complained of moderate pain in the right upper quadrant of the abdomen and of a mild to moderate fever for the past 3 weeks. The patient denied any history of renal colic, the passing of urinary stones, or any gastrointestinal symptoms. On physical examination, the patient was in apparently preserved general condition, axillary temperature of 38.2 °C, no conjunctival jaundice, marked tenderness in the right upper quadrant of the abdomen on deep palpation. Blumberg negative. Laboratory analysis showed mild anemia, leukocytosis of 12.7 K/µL. Serum biochemistry parameters, particularly aminotransferases and total bilirubin, were within normal range. Serum creatinine was 0.9 mg/dL. HIV 3rd Generation ELISA antibody testing was negative. Urinalysis showed moderate bacteriuria. Urine cultures were positive for Proteus spp. with a colony count of 100,000 CFU/mL. Strain serotyping was not performed. Blood cultures obtained prior to the initiation of antibiotic therapy were negative. Serial microscopic examinations of concentrated stool samples did not reveal any ova or vegetative forms of any parasite.

Abdominal ultrasound of the right upper quadrant showed a solitary hypoechoic lesion measuring 2.7×1.8×1.5 cm surrounded by an enhancing rim located in the right hepatic lobe segments adjacent to the right kidney (Fig. 1a). The kidney was decreased in size (longitudinal axis=7.5 cm), accompanied by parenchymal thinning. In projection to the central zone, a staghorn calculi occupying the renal pelvis and calyces (acoustic shadows) can be appreciated. Zooming in on the area of the lesion (Fig. 1b), it was possible to follow the path of the infection process [arrows 1, 2, and 3], which appears to have started in the middle third of the right kidney [arrow 1], passing through the renal capsule [arrow 2], the perirenal fat [PRF], and finally penetrating Glisson's capsule [arrow 3] and the liver parenchyma. The gallbladder was reported to be unremarkable. No dilatation of the biliary tree was observed. The left kidney measured 9.6 cm in its longitudinal axis and its appearance was echographically within the normal range. The cross-sectional CT (Fig. 2a) showed a hepatic abscess, most likely in segment VI of the liver, surrounded by an area of intermediate density corresponding to the hypoechoic rim seen on ultrasound. The coronal CT scan (Fig. 2b) showed a staghorn stone in the right kidney. In both views, the perirenal fat was part of the inflammatory area, forming a heterogeneous mass involving the adjacent renal parenchyma and hepatic abscess.

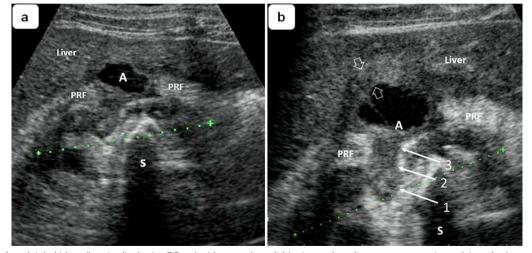

Fig. 1 a Reduced right kidney (longitudinal axis = 7.5 cm) with parenchymal thinning and staghorn stone occupying pelvis and calyces. An anechoic collection of 2.7 × 1.6 cm is seen within the hepatic parenchyma adjacent to the kidney, surrounded by a hypoechoic rim (hollow arrows) corresponding to a hepatic abscess [A]. **b** Close-up view of the liver lesion showing the most probable route of infection [arrows 1, 2, and 3], which originates from the middle third of the right kidney. S: Acoustic shadow. PRF: Perirenal fat

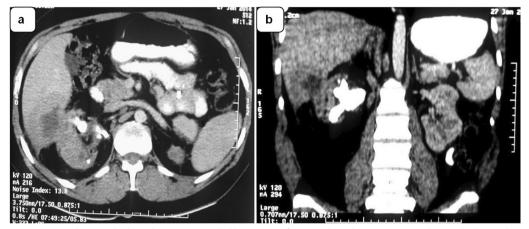

Fig. 2 a Transverse CT scan showing the liver abscess surrounded by an area of intermediate density corresponding to the hypoechoic rim seen on ultrasound. b Coronal CT scan shows a staghorn stone in the right kidney and a hepatic abscess most likely located in segment VI of the liver forming a heterogeneous mass involving perirenal fat and the adjacent renal parenchyma

The patient was treated empirically with a combination of 1 g/IV meropenem every 8 h and 500 mg/IV amikacin every 12 h. As the results of the urine culture and the antibiotic susceptibility test showed good sensitivity of the isolated bacteria against both antimicrobials, the ongoing therapy was continued for 22 days and 10 days, respectively.

Complete remission of symptoms was achieved after the first week of therapy. A repeat ultrasound scan after 3 weeks of antibiotic treatment showed complete resolution of the abscess (Fig. 3). The patient was discharged from hospital without symptoms and referred to the urology outpatient clinic for further management.

Discussion

Lithiasis is a common cause of renal infection [9]. The pathomechanism of infection is partly dependent on the type of stone. Calcium and uric stones are usually noninfectious and result from an imbalance between factors that promote or inhibit urine crystallization [10]. In patients with these types of calculi, infection may occur secondarily after long-standing obstruction, leading to bacterial overgrowth associated with urinary stasis [11].

In contrast, struvite and calcium carbonate-apatite stones, known as infection stones, are caused by repeated infections with urea-splitting bacteria and account for 10-15% of all stones [12]. Infected stones may occupy

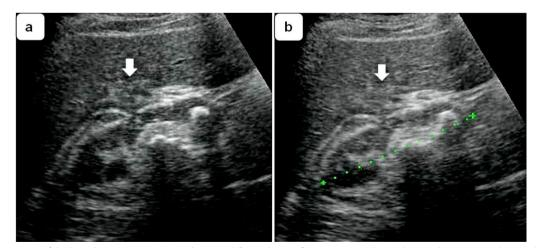

Fig. 3 Appearance of the liver abscess (arrows) (a) on day 16 and (b) on day 22 after initiating antibiotic therapy showing complete resolution

either part or all of the pelvis and calyceal groups, resulting in the formation of a partial or complete staghorn calculus. Cultures of fragments of staghorn calculi taken from both the surface and the core have shown that bacteria can hide in the fissures within the stones, meaning that the calculi themselves act as a reservoir for infection [13].

In most cases, regardless of the source, renal infections remain confined to the kidney. If left untreated or inadequately treated, and depending on the immunological status of the host, staghorn calculi may cause recurrent infections, pyonephrosis and, more seriously, xanthogranulomatous pyelonephritis (XGPN) [14]. Perior paranephric abscesses are often the starting point for spread through contiguity with adjacent anatomical structures. Rupture of peri- and perinephric abscesses into the peritoneum is relatively common [15]. Extension to neighboring intestinal segments has been reported to give rise to the formation of reno-duodenal [16] and nephrocolonic fistulae [17]. Other less commonly reported spreading sites of peri- or perinephric abscesses include the retroperitoneum [18], psoas muscle [19], vena cava, and renal vein causing infectious thrombosis [20]. The involvement of more distant structures, such as the spleen [21], prostate [22], and lungs and bronchi, with the formation of nephron-bronchial fistulae [23] has also been occasionally observed.

As mentioned above, extension of a renal infectious focus to the liver is extremely rare and has been reported in only 3 cases (Table 1). In 2 of 3 cases [24, 25], the etiology of pyonephrosis was urinary obstruction due to urolithiasis. In the remaining case [26], pyonephrosis and perirenal abscess developed as a complication of XGPN. No underlying staghorn stone was observed on imaging or histopathologic analysis of the excised kidney. Of note, in a series of 1000 cases, staghorn calculi were found in 48% of patients diagnosed with XGPN [27]. The present case is the 4th case of a hepatic extension of a renal infectious focus and the first in which the primary infectious reservoir was a staghorn calculus.

As shown in Fig. 1b, the infectious process appears to have started in the middle third of the kidney, passed through the renal capsule, erupted into the perinephric space and finally penetrated the liver parenchyma. The clinical and imaging features suggest that the present case may correspond to a focal XGPN with extension to the liver parenchyma. The hypoechoic rim (hollow arrows) surrounding the abscess is most likely an area of solid necrotic tissue originating from the central zone of the kidney and extending through the capsule at the lateral border of the kidney (Fig. 1b, arrows 1, 2 and 3). However, there is no histopathologic study available to confirm this diagnostic reasoning.

At the referring institution, the patient was initially treated unsuccessfully with intravenous metronidazole for 20 days under the diagnostic suspicion of an amebic liver abscess, which is the most common type of liver abscess in tropical endemic areas. On admission to our hospital center, the patient was started empirically on intravenous meropenem and amikacin as soon as the point-of-care ultrasound (POCUS) findings indicated a possible pyogenic liver abscess.

Urine cultures were positive for Proteus sp., which was sensitive to both antibiotics given. However, hemocultures showed no bacterial growth. The patient became asymptomatic on treatment with normal blood WBC. Ultrasound examinations on day 21 showed complete resolution of the lesion, respectively (Fig. 3). The patient was discharged asymptomatically and referred to the urology outpatient clinic for further management.

Conclusions

This case provides new evidence of the high morbidity of staghorn calculi and the need to consider radical nephrectomy as a measure to prevent recurrent infection, especially when kidney damage is advanced and residual function is negligible. This case also highlights the importance of POCUS in the initial diagnostic work-up of hepatic and renal complications, as in the present case.

Table 1 Cases of kidne	ey infection with extensión to th	e liver reported in the literature
------------------------	-----------------------------------	------------------------------------

Author/year Ref. number	Patient's age/sex	Infectious source of liver abscess	Isolated germ	Treatment	Outcome
Tanwar <i>et al.</i> 2013 [25]	25/F	Pyonephrosis due to obstruction by calculus	E. coli	Surgical	Favorable
Chung <i>et al.</i> 2008 [26]	43/F	Xanthogranulomathous Pyelonephritis	-	Conservative	Favorable
Kahan <i>et al</i> . 1972 [<mark>24</mark>]	69/F	Pyonephrosis due to obstruction by calculus	E. coli	Surgical	Favorable
Present report	29/F	Staghorn stone infection	Proteus sp	Conservative	Favorable

Abbreviations

CT	Computed tomography
WBC	White blood count
POCUS	Point-of-care ultrasound

Acknowledgements

None.

Author contributions

All authors contributed equally to this work.

Funding

None.

Availability of data and materials

All information is available in the clinical records archive of the University Hospital of Maracaibo, Venezuela.

Declarations

Ethics approval and consent to participate

This study was conducted in accordance with the fundamental principles of the Declaration of Helsinki. Obtained from an ad hoc ethics committee of the University Hospital of Maracaibo.

Consent for publication

Written informed consent was obtained from the patient for publication of this case report and any accompanying images. A copy of the written consent form is available for review by the Editor-in-Chief of this journal.

Competing interests

None declared.

Received: 20 July 2023 Accepted: 11 September 2023 Published online: 23 October 2023

References

- Jha AK, Das A, Chowdhury F, Biswas MR, Prasad SK, Chattopadhyay S. Clinicopathological study and management of liver abscess in a tertiary care center. J Nat Sci Biol Med. 2015;6(1):71–5.
- Naveed S, Gupta V, Kapoor M, Quari H, Altaf A, Para M. Liver abscess in the tropics: an experience from Jammu. Scott Med J. 2014;59(3):167–71.
- Mavilia MG, Molina M, Wu GY. The evolving nature of hepatic abscess: a review. J Clin Transl Hepatol. 2016;4(2):158–68.
- Wichmann D, Königsrainer A, Schweizer U, Archid R, Nadalin S, Manncke S. Pyogenic liver abscesses caused by acute appendicitis: frequency and diagnostic and therapeutic recommendations. Surg Infect (Larchmt). 2021;22(3):253–7.
- Nordholm AC, Vøgg ROB, Permin H, Katzenstein T. Eikenella corrodens endocarditis and liver abscess in a previously healthy male, a case report. BMC Infect Dis. 2018;18(1):35.
- Cerwenka H, Bacher H, Werkgartner G, El-Shabrawi A, Kornprat P, Bernhardt GA, Mischinger HJ. Treatment of patients with pyogenic liver abscess. Chemotherapy. 2005;51(6):366–9.
- Hakim M, Boyd R, Stricoff R, Shaftan G, Saxe A. with intrahepatic abscess: a rare complication of biliary stone disease. Am Surg. 1997;63(6):472–4.
- Kaplan GG, Gregson DB, Laupland KB. Population-based study of the epidemiology of and the risk factors for pyogenic liver abscess. Clin Gastroenterol Hepatol. 2004;2(11):1032–8.
- Lledó-García E, Herranz-Amo F, Moncada-Iribarren I, Verdu-Tartajo F, Duran-Merino R, de Palacio-España A, *et al*. Initial treatment of pyonephrosis using percutaneous nephrostomy. Value of the technique. Arch Esp Urol. 1993;46(8):711–8.
- 10. Alelign T, Petros B. Kidney stone disease: an update on current concepts. Adv Urol. 2018;2018:3068365.
- Niang FG, Faye I, Ndong A, Thiam I, Diop AN. Spontaneous rupture of a giant pyonephrosis: a case report. Radiol Case Rep. 2022;17(4):1225–7.

- Flannigan R, Choy WH, Chew B, Lange D. Renal struvite stones–pathogenesis, microbiology, and management strategies. Nat Rev Urol. 2014;11(6):333–41. https://doi.org/10.1038/nrurol.2014.99).
- Kramer G, Klingler HC, Steiner GE. Role of bacteria in the development of kidney stones. Curr Opin Urol. 2000;10(1):35–8. https://doi.org/10.1097/ 00042307-200001000-00009.
- Tsukagoshi D, Dinkovski B, Dasan S, Jethwa J. Perinephric abscess secondary to a staghorn calculus presenting as a subcutaneous abscess. CJEM. 2006;8(4):285–8.
- Shifti DM, Bekele K. Generalized peritonitis after spontaneous rupture of pyonephrosis: a case report. Int Med Case Rep J. 2018;11:113–6. https:// doi.org/10.2147/IMCRJ.S159010.
- Owen WJ, Folkard SS, Rohatgi A, Watson A, Peters JL. Reno-duodenal fistula as a complication of longstanding renal tract calculus. Oxf Med Case Reports. 2019;2019(12):498–501.
- Zeller FL, García-Garzón JM, Peralta J, Benguigui-Benadiva J. Asymptomatic renocolic fistula as a complication of staghorn calculus: case report. Arch Esp Urol. 2017;66(8):817.
- 18. Shields D, Robinson P, Crowley TP. Iliopsoas abscess—a review and update on the literature. Int J Surg. 2012;10(9):466–9.
- 19. Leu SY, Shields D, Robinson P, Crowley TP. Iliopsoas abscess–a review and update on the literature. Int J Surg. 2012;10(9):466–9.
- Gupta G, Singh R, Kotasthane DS, Kotasthane VD, Kumar S. Xanthogranulomatous pyelonephritis in a male child with renal vein thrombus extending into the inferior ven cava: a case report. BMC Pediatr. 2010;10:47.
- 21. Reese JH, Anderson RU, Friedland G. Splenic abscess arising by direct extension from a perinephric abscess. Urol Radiol. 1990;12(2):91–3.
- 22. Quraishi MK, Phan YC, Asaad W, Lynn N. Prostatic abscess: a rare complication of staghorn calculi. BMJ Case Rep. 2018;2018:bcr2017222917.
- Tamburrini S, Fiorini V, Lugarà M, Napodano G, Del Biondo D, Squame F, Sarti G, Quassone P, Coppola MG, Iannuzzi M, Di Stasio M, Shatalova O, Marano I, Cagini L. Nephrobronchial fistula a case report and review of the literature. Radiol Case Rep. 2021;16(11):3470–7.
- 24. Kahan MG, Tilney NL. Hepatic abscess produced by extension of a perinephric abscess. Am J Surg. 1972;124(5):687–9.
- 25. Tanwar R, Singh SK, Pawar DS. Pyelo-hepatic abscess caused by renal calculi: a rare complication. Indian J Urol. 2013;29(3):249–50.
- Chung SD, Chen KH, Chang HC. Pyelo-hepatic fistula. Urology. 2008;72(3):524.
- 27. Harley F, Wei G, O'Callaghan M, Wong LM, Hennessey D, Kinnear N. Xanthogranulomatous pyelonephritis: a systematic review of treatment and mortality in more than 1000 cases. BJU Int. 2023;131(4):395–407.

Publisher's Note

Springer Nature remains neutral with regard to jurisdictional claims in published maps and institutional affiliations.

Ready to submit your research? Choose BMC and benefit from:

- fast, convenient online submission
- thorough peer review by experienced researchers in your field
- rapid publication on acceptance
- support for research data, including large and complex data types
- gold Open Access which fosters wider collaboration and increased citations
- maximum visibility for your research: over 100M website views per year

At BMC, research is always in progress.

Learn more biomedcentral.com/submissions

