CASE REPORT

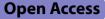

Cryptococcus neoformans osteomyelitis of the tibia: a case report and review of the literature



Stamatios A. Papadakis^{1*}, Georgios Gourtzelidis¹, Dimitrios Pallis¹, Margarita-Michaela Ampadiotaki¹, Fotios Tatakis², Konstantinos Tsivelekas¹, Kleoniki Georgousi², Constantinos Kokkinis³, Kalliopi Diamantopoulou⁴ and Moyssis Lelekis²

Abstract

Introduction Osteomyelitis is a bone inflammation that can be related to various infectious agents. As with any other type of inflammation, the prevailing symptoms and signs may include redness, swelling, pain, and heat. Fungal osteomyelitis is rare and usually found in immune-compromised patients.

Case presentation A non-human immunodeficiency virus immunocompromised Greek female patient, 82 years old, visited the emergency department due to a 3 day pain located mainly over the left tibia's anterior surface, accompanied by swelling and redness. There was also a subcutaneous lesion of her left breast. Medical history revealed that the patient had an unmasked close contact with pigeons, a main host of the disease. Initial x-ray imaging showed an osteolytic area in the upper third of the tibial diaphysis. The patient was admitted and underwent a computed tomography-guided biopsy. The specimen revealed a *Cryptococcus neoformans* infection of the bone and the breast. She was treated with 400 mg fluconazole twice a day for 3 weeks while in hospital and 200 mg twice a day upon discharge for 9 months. After that, she underwent surgical debridement because of lasting local irritation. She was closely monitored in our outpatient office, and in her last visit, 1 year after the initial admission, inflammatory signs had regressed vastly.

Conclusions To our knowledge, this is the ninth cryptococcal osteomyelitis of the tibia to be recorded since 1974, and the most unusual finding was the bifocal nature of the infection, affecting both the tibia and the breast.

Keywords Cryptococcus, Osteomyelitis, Tibia, Breast, Case report

*Correspondence:

Stamatios A. Papadakis

sanpapadakis@gmail.com

² Department of Internal Medicine, KAT General Hospital of Attica, Kifisia, Greece

³ Department of Radiology, KAT General Hospital of Attica, Kifisia, Greece

⁴ Department of Pathology, KAT General Hospital of Attica, Kifisia, Greece

Background The most co

The most common type of pathogen in orthopedic patients with osteomyelitis is bacteria, yet a rarer and worth mentioning category are the different fungi. In that case, the clinical entity is described as fungal osteomyelitis. Some usual suspects include the various species of *Candida, Cryptococcus, Aspergillus,* and so on. *Cryptococcus,* a haploid budding yeast [1], was first isolated from the environment, and the first case of human transmission was osteomyelitis of the tibia [2]. It is an encapsulated fungus falling in the yeast category, and its infection



© The Author(s) 2023. **Open Access** This article is licensed under a Creative Commons Attribution 4.0 International License, which permits use, sharing, adaptation, distribution and reproduction in any medium or format, as long as you give appropriate credit to the original author(s) and the source, provide a link to the Creative Commons licence, and indicate if changes were made. The images or other third party material in this article are included in the article's Creative Commons licence, unless indicated otherwise in a credit line to the material. If material is not included in the article's Creative Commons licence and your intended use is not permitted by statutory regulation or exceeds the permitted use, you will need to obtain permission directly from the copyright holder. To view a copy of this licence, visit http://creativecommons.org/licenses/by/4.0/. The Creative Commons Public Domain Dedication waiver (http://creativecommons.org/publicdomain/zero/1.0/) applies to the data made available in this article, unless otherwise stated in a credit line to the data.

¹ B'Department of Orthopaedics, KAT General Hospital of Attica, 2 Nikis Street, 14561 Kifisia, Greece

typically causes symptoms from the pulmonary and central nervous systems in human immunodeficiency virus (HIV) patients. The typical scenario starts with the patient inhaling *Cryptococcus*, which is then transmitted through the blood circulation to various organs and sites in the body, with a particular preference for the central nervous system [3]. *Cryptococcus neoformans* is the most prevalent form worldwide. It is present in the soil, avian excreta (mainly pigeons), and in some specific types of trees. It is typically associated with impaired cellular immunity. It is believed to enter the host's body via the respiratory system and then migrate, usually into the brain [4].

Cryptococcosis is an opportunistic infection in patients from areas endemic for HIV. Though extremely rare, cryptococcal osteomyelitis could also occur in an otherwise healthy immune-competent individual [5] and coexist with other clinical entities, such as sarcoidosis and tuberculosis [6, 7]. It may or may not be accompanied by periosteal reaction [1]. Defective cell immunity seems to play a vital role [8]. A cryptococcal lesion could prepare the ground for a pathologic fracture in a way that disturbs the distinctive properties of the bone. The periosteal reaction may be present in conventional radiography, and bone scintigraphy reveals increased activity [5]. Inflammation indicators such as erythrocyte sedimentation rate, white blood cell count, and C-reactive protein may be increased. If left untreated, cryptococcosis could result in chronic osteomyelitis. Thus, a fracture that follows the pathologic pattern could be the first sign of the disease [5]. After initial fixation of such a fracture and surgical debridement, the gold standard for pharmacological treatment is either a regimen with amphotericin B (1 mg/kg/day) or fluconazole 400 mg daily, with stepping down to 200 mg after 2-3 months for a total timeline of 6 months. Some authors suggest a combination of the drugs, as mentioned above, through the initial steps of treatment.

Case

An 82-year-old Greek female presented in the emergency department with a history of a 3 day pain located mainly over the left anterior upper tibia, accompanied by swelling and redness (day 0). She was a diabetic patient with arterial hypertension, chronic kidney disease, hypothyroidism, and rheumatoid arthritis under therapy with methotrexate (2.5 mg twice per week) and corticosteroids (4 mg of methylprednisolone twice a day). The patient was afebrile. The physical examination revealed a wellcircumscribed ulcer on the upper tibia, approximately 3 cm in diameter. Simultaneously, she had a second well-circumscribed ulcerative lesion over the upper out quarter of her left breast. Her laboratory results were as follows: white blood cells, $5.63 \times 10^3/\mu$ L with $4.09 \times 10^3/\mu$ L neutrophils and $1.02 \times 10^3/\mu$ L lymphocytes; hemoglobin, 10.1 g/dL; platelets, $280 \times 10^3/\mu$ L, and serum creatinine, 1.31 mg/dL. Serology testing for HIV was negative. The inflammatory markers were as follows: C reactive protein (CRP) was 2.99 mg/dL (normal range 0–0.5 mg/dL), erythrocyte sedimentation rate (ESR) was 81 mm/hour (normal range 0–20 mm/hour), and procalcitonin (PCT) was 0.13 ng/mL (normal range <0.5 ng/mL).

The patient's x-ray revealed an osteolytic area in the upper third of the tibial diaphysis (Fig. 1). Magnetic resonance imaging (MRI) on day 3 revealed a lesion of the bone marrow in the upper part of the diaphysis, with a heterogeneous pathological composition approximately 3 cm long (Fig. 2). It also described edema of the soft tissue. Furthermore, there was a minor injury of the nearby bone cortex and the periosteum. The patient underwent a computed tomography (CT)-guided biopsy at the lesion (day 6, Fig. 3) over the anterior surface of the tibia. The specimen was cultivated and revealed a *Cryptococcus neoformans* infection of the bone (Fig. 4). The brain and chest CT scan at day 15 did not reveal pathological findings.

Moreover, the patient underwent an excisional biopsy at the second lesion over her left breast, which was also positive for *C. neoformans*. The identification was based on colonial morphology, a positive India ink test, and the ID32C API system. Lumbar puncture and blood cultures were negative (day 20). Since the *C. neoformans* strain was susceptible to flucytosine, posaconazole, voriconazole, itraconazole, fluconazole, and amphotericin B, treatment with fluconazole was decided (loading dose of 800 mg and maintenance dose of 400 mg/day intravenous) for 3 weeks initially. The patient was treated with

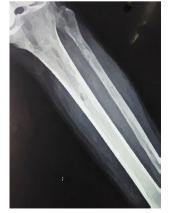

Fig. 1 Anteroposterior x-ray of the patient's left tibia and the fibula. Initial x-rays upon arrival, indicating an osteolytic lesion of the diaphysis

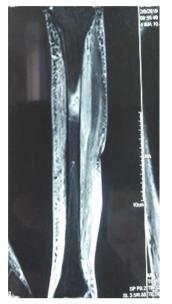

Fig. 2 MRI axial view of the affected tibia, STIR sequence showing a high-signal, osteolytic-like lesion of the diaphysis

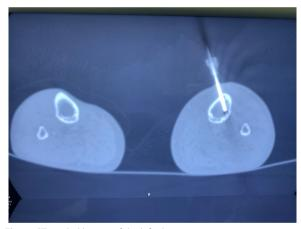

Fig. 3 CT-guided biopsy of the left tibia

200 mg fluconazole twice a day for 9 months total duration. She did not undergo surgical debridement initially since she responded well to antifungal pharmacotherapy alone at first [9]. However, 9 months after the treatment initiation, some minor regional discomfort persisted over the affected area in tibia. No discomfort was noted over the previously affected breast. The decision was made for the patient to undergo surgical debridement to eliminate the infection of the bone while still receiving the same antifungal regimen per os. With an anterior tibial direct approach at day 289, the affected area was recognized, and the infected bone was marginally removed under natural vision. The bone marrow was washed with 50 mg

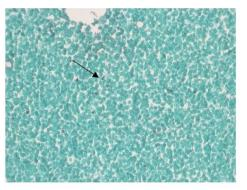

a Grocott x 40

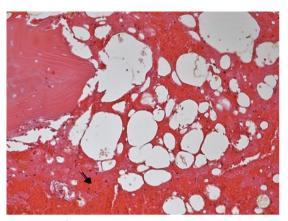

b Hematoxylin and Eosin x 20**c**

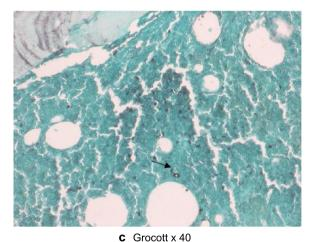

Fig. 4 a–c Microscopic images of the bone and marrow specimen depicting the fungi in arrows

amphotericin B solution, and the bony gap was covered with 2.5 mL bony allograft and 50 mg of amphotericin B powder (Fig. 5).

The patient was not adherent to the standard antithrombotic regimen prescribed. As a result, she developed a deep vein thrombosis of the affected leg 1 month after the surgical intervention. She was

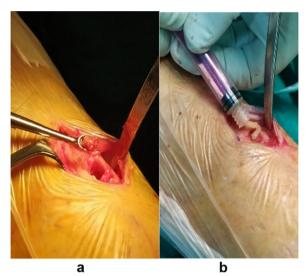

Fig. 5 Intraoperative images. **a** Debridement of the lesion. **b** Filling with bony allograft and 50 mg of amphotericin B powder

hospitalized for a week in the vascular surgery department and was discharged with no further complications. Her wound was healed adequately by that time and showed no signs of local inflammation. She was discharged from the hospital, continuing the oral antifungal regimen (fluconazole as previously administered) for another 3 months, when she had her subsequent CT-guided needle biopsy, which proved negative for the fungus. As the last confirmation, the patient underwent a bone scintigraphy 12 months after the initial hospitalization, which also proved negative for inflammation (Fig. 6). No persisting symptoms were referred by the patient at this point and the patient was declared free of the disease.

Review of the literature

Apropos of this case report, a review in the English literature from 1974 to 2022 was performed, as Nottebart *et al.* [10] published a review paper in 1974, and described 37 cases confirmed by histology or culture of *C. neoformans.* The authors stated that bony involvement due to *Cryptococcus* species is uncommon, with an estimated prevalence of 5%, and virtually every bone could be involved. The current review revealed 106 more cases in adults including this present report [4–8, 11–82] (Table 1).

The vast majority of these cases involved only one single site, and only 13 cases presented with multiple skeletal lesions [6, 15, 17, 31, 33, 36, 37, 39, 44–46, 58, 78]. Cases that reported cryptococcal osteomyelitis in pediatric patients were excluded.

Immune-compromised patients bear a higher risk of developing the cryptococcal disease, and osteomyelitis

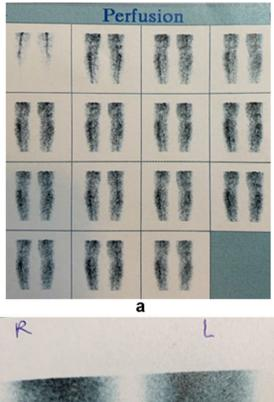

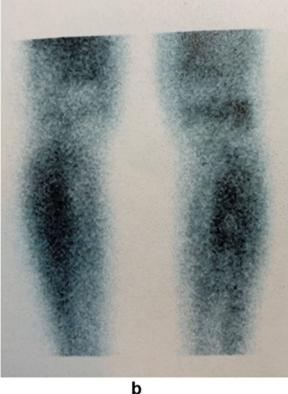

Fig. 6 a, b Images depicting the bone scintigraphy of both patient's tibiae with the same perfusion and signal

due to *C. neoformans* has no age predilection [11]. Isolated fungal osteomyelitis is a rare condition, usually affecting a sole vertebra [12]. As Li *et al.* suggested

 Table 1
 Published cases of cryptococcal osteomyelitis based on frequency of the affected site since 1974

Location	No. cases	References
Vertebrae	21	[7, 12–14, 33, 37–40(7), 41–45, 65]
Rib	18	[15, 16(2), 26–36, 72, 75, 81, 82]
Femur	11	[11, 22, 31, 33, 52–56, 69, 73]
Skull	10	[11, 19, 20, 46–51, 66]
Humerus	10	[5, 6, 11, 18, 23, 46, 57, 58, 71, 78]
Tibia	9	[6, 8, 17, 24, 68, (ps)]
Scapula	3	[11, 15, 17]
Clavicle	3	[58, 62, 67]
Sacrum	3	[33, 39, 43]
llium + pubis	3	[59, 60, 80]
Mandible + zygomatic	2	[36, 51]
Ulna	2	[11, 79]
Phalanx	2	[4, 63]
Sternum	1	[21]
Radius	1	[74]
Hand	1	[24]
Metacarpal	1	[64]
Knee joint	1	[70]
Ankle	1	[78]
Talus	1	[76]
Calcaneus	1	[77]
Metatarsal	1	[60]

(ps): Present case; number in brackets: number of more than one cases presented by the same author

[13], spinal involvement requires both MRI and laboratory tests to better assess both the pathogen and the lesion's extent and nature. Surgical treatment should be considered in cases where spinal stability could be compromised [12–14]. Osseous involvement is as a sign of systemic dissemination in most cases. Specific fungal cultures and stains are needed to establish the diagnosis, which is confirmed through a biopsy. C. neo*formans* produces a polysaccharide capsule, which acts as an antigen and can be detected in the blood. It is a valuable biomarker, though its relatively low specificity and sensitivity should be considered before making or excluding a diagnosis [15]. Recently, novel diagnostic tools have been proposed, such as metagenomic nextgeneration sequencing, for diagnosing cryptococcosis of the rib [16]. The possibility of cryptococcal osteomyelitis in a patient with an osteolytic bone lesion on radiological images should always be kept in mind [17].

The disease appears to be even more infrequent in children, though 17 cases have been recorded [2, 83, 84]. As with adults, HIV-positive children are more prone to suffering from such a condition. The suggested treatment includes a regimen of initial intravenous and

later oral fluconazole for 12 weeks, for a minimum of 6 months and even up to 1 year.

Although extremely rare, cryptococcal osteomyelitis should be considered a diagnosis in an immunocompetent patient with a lytic lesion on radiologic studies [15]. It is estimated that 10-40% of patients with cryptococcosis bear no other immune-compromising disease [85, 86]. Possible sites of bony involvement include the femur, humerus [18], tibia, ribs [16], scapula, and most frequent of all, the vertebrae (Table 1). In rare cases involving the skull, a palpable tender mass may be the first sign [19], together or without headache and vomiting [20]. The majority of cases include a single osseous involvement at a time [6]. There is no consensus yet as to how long pharmacotherapy should last. The gold standard regimen for disseminated cryptococcosis recommended by the Infectious Diseases Society of America is a combination of amphotericin B and flucytosine initially, followed by fluconazole up until the end of the treatment. For an immunocompetent patient with a single site involvement, fluconazole monotherapy may suffice [15].

Unusual sites of involvement, such as the sternum, should not be excluded in immunocompetent patients [21]. Early detection and treatment are beneficial for many patients, immunocompromised or not, thus lowering this particular clinical entity's morbidity and mortality rates.

Patients that have undergone solid organ transplantation (for example, liver) are particularly prone to this kind of infection, and they are also more susceptible to its various complications, even death [22]. Due to the expected drug-induced partial suppression of the immune system, a possible *Cryptococcus* insult is easier to penetrate the circulation, thus acquiring its disseminated systemic form and even local spread into the surrounding muscle and soft tissue.

There are cases of patients whose radiologic findings bear significant resemblance to other known and more common entities such as neoplasms (enchondroma, giant cell tumor) or bacterial infections [23]. In these cases, the patient frequently receives an irrelevant initial treatment before the final and accurate diagnosis is established (for example, antimycobacterial chemotherapy). Surgical debridement and curettage play a vital role in the process of differentiation. Some cases still require additional measures (for example, stabilization with an appropriate site external fixator) to prevent complications postoperatively, such as a pathologic fracture [4].

Discussion

To our best knowledge, the present case was the fifth cryptococcal osteomyelitis of the tibia to be recorded since 1974. Chokevittaya *et al.* [24] in 2022 published a

References	Comorbidity	Skeletal sites	Treatment
Liu <i>et al</i> . [6]	Hepatitis B	Humerus, tibia	Surgical debridement + antifungal treatment
Delat and Laheri [17]	Immunocompetent	Scapula, tibia	Surgical debridement + antifungal treatment
Harirchian <i>et al.</i> [8]	Multiple sclerosis	Tibia	Surgical debridement + antifungal treatment
Annapureddy <i>et al</i> . [68]	Pregnancy	Tibia	Surgical debridement + antifungal treatment
Chokevittaya <i>et al.</i> (4) [24]	NR	Tibia	NR
Present case	Rheumatoid arthritis	Tibia, breast	Surgical debridement + antifungal treatment

Table 2 Published cases of tibial cryptococcosis since 1974 in ascending chronological order

Number in brackets: number of more than one cases presented by the same author

NR not reported

series of four cases of *C. neoformans* tibial osteomyelitis in Thailand, raising the total number of tibia involvement to nine (Table 2).

Although our patient was under treatment with methotrexate due to rheumatoid arthritis, there were no prior complaints from the central nervous or respiratory system, nor a history of trauma. The most unusual finding was the bifocal nature of the infection, affecting both the tibia and the breast. Based on the clinical, biochemical, and radiological findings, she was diagnosed with stage III Bl chronic according to the Cierny–Mader classification [25].

Some specific medical history characteristics may also play an important role, such as recent exposure to pigeons, known carriers of this pathogen. Soft tissue swelling and tenderness are typical cryptococcal infection symptoms, whose clinical and radiological appearance may resemble tuberculosis at first, especially in the spine. Early biopsy and histological examination of the tissue would set the diagnosis and prevent any further dissemination of the disease [14], and this is also what happened in our case.

As with most cases in the literature [9], the patient was initially treated with a standard intravenous antifungal treatment (fluconazole and amphotericin B) that was continued per os for a total of 9 months. Although most cases of cryptococcal osteomyelitis of the tibia are treated surgically (Table 2), the initial plan was to avoid surgery for this patient, due to her personal preferences. As the symptoms persisted, the initial decision for a conservative treatment was revised and the patient underwent surgery. When taking into consideration the consequent relief of the symptoms and the imaging signs, this was the treatment of choice for a patient with this background.

Conclusion

We described a rare case in a non-HIV Greek female patient who had a tibial cryptococcal chronic osteomyelitis as she was on immunosuppressive treatment for rheumatoid arthritis. The most unusual finding was the coexistence of cryptococcal osteomyelitis with a subcutaneous lesion of the breast. She had a rigorous improvement in the inflammatory signs on final examination as an outpatient in her tibia and the breast.

Abbreviations

HIV	Human immunodeficiency virus
CT	Computed tomography
CRP	C-reactive protein
ESR	Erythrocyte sedimentation rate
PCT	Procalcitonin
mg	Milligram
kg	Kilogram
cm	Centimeter
ng	Nanogram
μĹ	Microliter
MRI	Magnetic resonance imaging
STIR	Short tau inversion recovery
i.v.	Intravascular
ps	Present case

Acknowledgements

None.

Author contributions

SAP, GG, DP, and MMA were involved in the conception, design, and acquisition of data, FT, KG, and ML were involved in the acquisition and analysis, and CK and KD were involved in the interpretation and analysis. KT was involved in the comprehensive literature review. All authors read and approved the final manuscript.

Funding

None.

Availability of data and materials

All available.

Declarations

Ethics approval and consent to participate

All available. The patient has given her written consent.

Consent for publication

Written informed consent was obtained from the patient for publication of this case report and any accompanying images. A copy of the written consent is available for review by the Editor-in-Chief of this journal.

Competing interests

The authors declare that they have no competing interests.

Received: 21 January 2022 Accepted: 6 April 2023 Published online: 07 May 2023

References

- 1. Bariteau JT, Waryasz GR, McDonnell M, Fischer SA, Hayda RA, Born CT. Fungal osteomyelitis and septic arthritis. J Am Acad Orthop Surg. 2014;22(6):390–401.
- Freij JB, Freij BJ. The earliest account of human cryptococcosis (Busse-Buschke Disease) in a woman with chronic osteomyelitis of the tibia. Pediatr Infect Dis J. 2015;34(11):1278.
- Neilson JB, Fromtling RA, Bulmer GS. Cryptococcus neoformans: size range of infectious particles from aerosolized soil. Infect Immun. 1977;17:634–8.
- Jain K, Mruthyunjaya, Ravishankar R. Cryptococcal abscess and osteomyelitis of the proximal phalanx of the hand. Indian J Pathol Microbiol. 2011;54(1):216–8.
- Ramkillawan Y, Dawood H, Ferreira N. Isolated cryptococcal osteomyelitis in an immune-competent host: a case report. Int J Infect Dis. 2013;17(12):e1229–31.
- Liu PY. Cryptococcal osteomyelitis: case report and review. Diagn Microbiol Infect Dis. 1998;30(1):33–5.
- Al-Tawfiq JA, Ghandour J. Cryptococcus neoformans abscess and osteomyelitis in an immunocompetent patient with tuberculous lymphadenitis. Infection. 2007;35:377–82.
- Harirchian MH, Poursadeghfard M, Sadeghipour A, Kamali H, Sarraf P. Necrotizing fungal osteomyelitis and fingolimod, 4 years after treatment with fingolimod. Mult Scler Relat Disord. 2020;41: 102021.
- Saag MS, Graybill RJ, Larsen RA, Pappas PG, Perfect JR, Powderly WG, Sobel JD, Dismukes WE. Practice guidelines for the management of cryptococcal disease. Infectious Diseases Society of America. Clin Infect Dis. 2000;30:710–8.
- Nottebart HC, McGehee RF, Utz JP. Cryptococcus neoformans osteomyelitis: case report of two patients. Sabouraudia. 1974;12(2):127–32.
- Medaris LA, Ponce B, Hyde Z, Delgado D, Ennis D, Lapidus W, Larrison M, Pappas PG. Cryptococcal osteomyelitis: a report of 5 cases and a review of the recent literature. Mycoses. 2016;59(6):334–42.
- Pereira-Duarte M, Camino G, Estefan M, Kido G, Solá C, Gruenberg M. Vertebral cryptococosis. Case report and literature review. Rev Chil Infectol. 2019;36(5):656–62.
- Li Z, Liang J, Shen J, Qiu G, Weng X. Thoracolumbar scoliosis due to cryptococcal osteomyelitis: a case report and review of the literature. Medicine (Baltimore). 2016;95(5): e2613.
- Adsul N, Kalra KL, Jain N, Haritwal M, Chahal RS, Acharya S, Jain S. Thoracic cryptococcal osteomyelitis mimicking tuberculosis: a case report. Surg Neurol Int. 2019;10:81.
- Zhang Y, Yu Y-S, Tang Z-H, Zang G-Q. Cryptococcal osteomyelitis of the scapula and rib in an immunocompetent patient. Med Mycol. 2012;50(7):751–5.
- Zhang C, Wang C, Chen F, Huang Z, Fang X, Li W, Yang B, Zhang W. Metagenomic next-generation sequencing technique helps identify cryptococcal infection in the rib: a report of 2 cases and review of the literature. JBJS Case Connect. 2019;9(4): e0367.
- Delat R, Laheri V. Bifocal cryptococcal osteomyelitis in an immunocompetent male. J Orthop Case Rep. 2016;6(5):17–9.
- Chen C-Y, Chen C-W, Yang R-S. Isolated cryptococcal osteomyelitis of the humerus. Curr Orthop Pract. 2010;21(4):E26–9.
- Corral JE, Lima S, Quezada J, Samayoa B, Arathoon E. Cryptococcal osteomyelitis of the skull. Med Mycol. 2011;49(6):667–71.
- Agadi JB, Madni NA, Nanjappa V, Govindaiah HK. Cryptococcal osteomyelitis of the skull in a patient with transient lymphopenia. Neurol India. 2010;58:300–2.
- Jain D, Najjar M, Azher Q, Bachuwa G. Cryptococcal sternal osteomyelitis in a healthy woman: a review of *Cryptococcus neoformans*. BMJ Case Rep. 2013. https://doi.org/10.1136/bcr-2013-009129.
- Poenaru SM, Rofaiel R, Hosseini-Moghaddam SM. Cryptococcus neoformans osteomyelitis and intramuscular abscess in a liver transplant patient. BMJ Case Rep. 2017. https://doi.org/10.1136/bcr-2017-221650.
- Witte DA, Chen I, Brady J, Ramzy I, Truong LD, Ostrowski ML. Cryptococcal osteomyelitis. Report of a case with aspiration biopsy of a humeral lesion with radiologic features of malignancy. Acta Cytol. 2000;44(5):815–8.

- Chokevittaya P, Chayakulkeeree M, Katchamart W. Risk factors, clinical characteristics, management, and outcomes of musculoskeletal fungal infection at Thailand's largest national tertiary referral center. J Fungi (Basel). 2022;8(2):191.
- 25. The Korean Society for Chemotherapy, The Korean Society of Infectious Diseases, The Korean Orthopaedic Association. Clinical guidelines for the antimicrobial treatment of bone and joint infections in Korea. Infect Chemother. 2014;46(2):125–38.
- Legarth RA, Christensen M, Calum H, Katzenstein TL, Helweg-Larsen J. Cryptococcal rib osteomyelitis as primary and only symptom of idiopathic CD4 penia. Med Mycol Case Rep. 2014;4:16–8.
- To CA, Hsieh RW, McClellan JS, Howard W, Fischbein NJ, Brown JM, Felsher DW, Fan AC. Cryptococcal osteomyelitis and meningitis in a patient with non-Hodgkin's lymphoma treated with PEP-C. BMJ Case Rep. 2012. https://doi.org/10.1136/bcr.08.2011.4578.
- Murphy SN, Parnell N. Fluconazole treatment of cryptococcal rib osteomyelitis in an HIV-negative man. A case report and review of the literature. J Infect. 2005;51(5):e309-11.
- 29. Sethi S. Cryptococcal osteomyelitis in the ribs. J Glob Infect Dis. 2010;2(1):63–4.
- Kaur G, Manucha V, Verma K. Cryptococcal osteomyelitis of the rib diagnosed on fine-needle aspiration cytology. Acta Cytol. 2010;54(5 Suppl):1056–7.
- 31. Jou HJ, Lee FT, Wang MN, Yang PY, Wang NP. Bifocal cryptococcal osteomyelitis: management of a patient with concurrent femur and rib infections. Hip Int. 2011;21(4):495–7.
- Chang WC, Tzao C, Hsu HH, Chang H, Lo CP, Chen CY. Isolated cryptococcal thoracic empyema with osteomyelitis of the rib in an immunocompetent host. J Infect. 2005;51(3):e117–9.
- Kromminga R, Staib F, Thalmann U, Jautzke G, Seibold M, Hochrein H, Witt H, Bürger H. Osteomyelitis due to *Cryptococcus neoformans* in advanced age. Case report and review of literature. Mycoses. 1990;33(4):157–66.
- Harris RM, Stillman IE, Goldsmith JD, Qian Q, Kirby JE. Pathological rib fracture and soft tissue mass simulating malignancy—cryptococcus, an unsuspected culprit. Diagn Microbiol Infect Dis. 2015;81(3):189–91.
- Ganjei P, Evans DA, Fischer ML. Diagnosis of cryptococcal osteomyelitis by fine-needle aspiration cytology a case report. Acta Cytol. 1982;26(2):224–6.
- DiNardo AR, Schmidt D, Mitchell A, Kaufman Y, Tweardy DJ. First description of oral *Cryptococcus neoformans* causing osteomyelitis of the mandible, manubrium and third rib with associated soft tissue abscesses in an immunocompetent host. Clin Microbiol Case Rep. 2015;1(3):017.
- 37. Marino A, Caltabiano E, Zagami A, Onorante A, Zappalà C, Locatelli ME, Pampaloni A, Scuderi D, Bruno R, Cacopardo B. Rapid emergence of cryptococcal fungemia, *Mycobacterium chelonae* vertebral osteomyelitis and gastrointestinal stromal tumor in a young HIV late presenter: a case report. BMC Infect Dis. 2018;18(1):693.
- Joo HS, Ha JK, Hwang CJ, Lee DH, Lee CS, Cho JH. Lumbar cryptococcal osteomyelitis mimicking metastatic tumor. Asian Spine J. 2015;9(5):798–802.
- Wang J, Ju HZ, Yang MF. Pulmonary cryptococcosis and cryptococcal osteomyelitis mimicking primary and metastatic lung cancer in (18) F-FDG PET/CT. Int J Infect Dis. 2014;18:101–3.
- Govender S, Mutasa E, Parbhoo AH. Cryptococcal osteomyelitis of the spine. J Bone Jt Surg Br. 1999;81(3):459–61.
- Gurevitz O, Goldschmied-Reuven A, Block C, Kopolovic J, Farfel Z, Hassin D. Cryptococcus neoformans vertebral osteomyelitis. J Med Vet Mycol. 1994;32(4):315–8.
- 42. Bryan CS. Vertebral osteomyelitis due to *Cryptococcus neoformans*. Case report. J Bone Jt Surg Am. 1977;59(2):275–6.
- Nankeu S, Djaha JM, Saint Marcoux B, Kaci R, Debandt M. Disseminated cryptococcosis revealed by vertebral osteomyelitis in an immunocompetent patient. Jt Bone Spine. 2012;79(6):629–31.
- 44. Cook PP. Successful treatment of cryptococcal osteomyelitis and paraspinal abscess with fluconazole and flucytosine. South Med J. 2001;94(9):936–8.
- Matsushita T, Suzuki K. Spastic paraparesis due to cryptococcal osteomyelitis. A case report. Clin Orthop Relat Res. 1985;196:279–84.
- 46. Woolfitt R, Park HM, Greene M. Localized cryptococcal osteomyelitis. Radiology. 1976;120(2):290.

- Pudipeddi AV, Liu K, Watson GF, Davis RJ, Strasser SI. Cryptococcal osteomyelitis of the skull in a liver transplant patient. Transpl Infect Dis. 2016;18(6):954–6.
- Amit A, Sudish K, Pople IK. Primary calvarial cryptococcal osteomyelitis in a patient with idiopathic lymphopenia. Acta Neurochir (Wien). 2008;150(7):713–4.
- Adiwardana NS, Morás JA, Bernardo LL, Klautau GB, Queiroz W, Vidal JE. Chronic skull osteomyelitis due to *Cryptococcus neoformans*: first case report in an HIV-infected patient. Braz J Infect Dis. 2018;22(6):499–502.
- Armonda RA, Fleckenstein JM, Brandvold B, Ondra SL. Cryptococcal skull infection: a case report with review of the literature. Neurosurgery. 1993;32(6):1034–6.
- 51. Matsuki T, Miyamoto S, Yamashita T. Cryptococcal osteomyelitis of the zygomatic bone: a case report. BMC Infect Dis. 2020;20(1):399.
- Zainal Al, Wong SL, Pan KL, Wong OL, Tzar MN. Cryptococcal osteomyelitis of the femur: a case report and review of literature. Trop Biomed. 2011;28(2):444–9.
- Chen J, Liu S, Xiong Z, Yang Y, Tan X, Luo Q, Peng J, Chen H, Jiang Q. Cryptococcal infection of the femoral bone similar with pathologic features of vascular tumors: a case report and review of literature. Int J Clin Exp Pathol. 2015;8(7):8551–4.
- Jacobson ME, Griesser MJ, Paloski MD, Mayerson JL. Isolated *Cryptococcus* neoformans osteomyelitis of the proximal femur: a case report and review of literature. Orthop Surg. 2012;4(3):190–3.
- Kumlin U, Elmqvist LG, Granlund M, Olsen B, Tärnvik A. CD4 lymphopenia in a patient with cryptococcal osteomyelitis. Scand J Infect Dis. 1997;29(2):205–6.
- Hummel H, Stosiek P, Lindner R, Bär W. Osteomyelitis from Cryptococcus neoformans. Mycoses. 1996;39(Suppl 1):94–6.
- Goldshteyn N, Zanchi A, Cooke K, Agha R. Cryptococcal osteomyelitis of the humeral head initially diagnosed as avascular necrosis. South Med J. 2006;99(10):1140–1.
- 58. Burch KH, Fine G, Quinn EL, Eisses JF. *Cryptococcus neoformans* as a cause of lytic bone lesions. JAMA. 1975;231(10):1057–9.
- Sang J, Yang Y, Fan Y, Wang G, Yi J, Fang W, Pan W, Xu J, Liao W. Isolated iliac cryptococcosis in an immunocompetent patient. PLoS Negl Trop Dis. 2018;12(3): e0006206.
- Mahvi TA, Gionis TA. Cryptococcal infection of the ilium. J S C Med Assoc. 1976;72(5):175–8.
- Ahn JH, Park C, Lee CW, Kim YC. Cryptococcal osteomyelitis of the first metatarsal head in an immunocompetent patient. J Am Podiatr Med Assoc. 2017;107(3):248–52.
- Karmakar P, Jeyarajah R, Ramasubramanian V. Isolated cryptococcal osteomyelitis in immunocompetent patient. J Indian Med Assoc. 2011;109(8):592–4.
- Chen WA, Emory CL, Graves BR. Disseminated cryptococcal osteomyelitis to the hand an immunosuppressed lymphoma patient. J Hand Surg Am. 2018;43(3):291.e1-291.e6.
- Ettahar N, Legout L, Ajana F, Patoz P, Massongo M, Rose C, Senneville E. Cryptococcal osteomyelitis in a patient with a lymphocytic leukemia treated with fludarabine-cyclophosphamide-rituximab. J Mycol Med. 2013;23(1):57–63.
- 65. Lie KW, Lu YL, Cheng IKP, Woo E, Wong WT. Cryptococcal infection of the lumbar spine. J R Soc Med. 1989;82(3):172–3.
- 66. Wood L, Miedzinski L. Skeletal cryptococcosis: case report and review of the literature. Can J Infect Dis. 1996;7(2):125–32.
- 67. Magid D, Smith B. *Cryptococcus neoformans* osteomyelitis of the clavicle. Orthopedics. 1992;15(9):1068–70.
- Annapureddy SR, Masterson SW, David HG, Greig JR. Post partum osteomyelitis due to *Cryptococcus neoformans*. Scand J Infect Dis. 2007;39(4):354–6.
- Rolston KV, LeFrock JL, Berman AT, Bosacco SJ. Treatment of osseous cryptococcosis report of a case and review of the literature. Orthopedics. 1982;5(12):1610–4.
- Behrman RE, Masci JR, Nicholas P. Cryptococcal skeletal infections: case report and review. Rev Infect Dis. 1990;12(2):181–90.
- Onishi O, Kida Y, Kiba T, Kabuto Y, Minami M, Nishimura A, Konishi E, Takahashi K. Cryptococcal osteomyelitis of the entire humerus: a case report. JBJS Case Connect. 2020;10(4): e2000279.

- 72. Ramesh V, Rao Polati V, Nimmala P, Anand M, Narreddy S, Saidulu G. An unusual cause for rib osteomyelitis in the tropics: cryptococcal osteomyelitis. Trop Doct. 2020;50(4):361–5.
- Amenta PS, Stead J, Kricun ME. Case report 226: isolated *Cryptococcus neoformans* osteomyelitis of femur. Skelet Radiol. 1983;9(4):263–5.
- 74. Qadir I, Ali F, Malik UZ, Umer M. Isolated cryptococcal osteomyelitis in an immunocompetent patient. J Infect Dev Ctries. 2011;5(9):669–73.
- Nathan CF. Cryptococcal osteomyelitis treated with 5-fluorocytosine. Am Rev Respir Dis. 1974;110(1):78–81.
- Balaji GG, Mathuram AJ, Arockiaraj J, Varghese GM. A rare case of cryptococcal infection of talus with pathological fracture that healed with medical management. J Foot Ankle Surg. 2011;50(6):740–3.
- Ghioldi ME, Dealbera ED, Chemes LN, Caballero GA, Del Vecchio JJ. *Cryptococcus neoformans* osteomyelitis of the calcaneus: case report and literature review. SAGE Open Med Case Rep. 2021. https://doi.org/10. 1177/2050313X211027094.
- Dumenigo A, Sen M. Cryptococcal osteomyelitis in an immunocompetent patient. Cureus. 2022;14(1): e21074.
- Ma JL, Liao L, Wan T, Yang FC. Isolated cryptococcal osteomyelitis of the ulna in an immunocompetent patient: a case report. World J Clin Cases. 2022;10(19):6617–25.
- He S, Luo T, Xie Y, Zhu X, Lei J, Cai L, Deng Z. Pubis cryptococcal osteomyelitis in an immunocompetent patient: a case report and recent literature review. Infect Drug Resist. 2022;15:7369–75.
- Dong N, Su S, Xie Y. Case report cryptococcal rib osteomyelitis mimicking a metastatic tumor: a case report and literature review. Int J Clin Exp Med. 2019;12(10):12569–74.
- Carpenter K, Etemady-Deylamy A, Costello V, Khasawneh M, Chamberland R, Tian K, Donlin M, Moreira-Walsh B, Reisenbichler E, Abate G. Cryptococcal chest wall mass and rib osteomyelitis associated with the use of fingolimod: a case report and literature review. Front Med (Lausanne). 2022;9: 942751.
- Firth GB, Ntanjana T, Law T. Cryptococcal osteomyelitis in a clinically immune-competent child. South Afr J Infect Dis. 2015;30(4):138–40.
- Oh DY, Madhusoodhan PP, Springer DJ, Inglima K, Chaudhri AA, Heitman J, Raetz EA, Khaitan A, Rigaud M. Cryptococcal osteomyelitis in an adolescent survivor of T-cell acute lymphoblastic leukemia. Pediatr Infect Dis J. 2015;34(6):662–6.
- Diamond RD, Bennett JE. Disseminated cryptococcosis in man: decreased lymphocyte transformation in response to *Cryptococcus neoformans*. J Infect Dis. 1973;127:694–7.
- Sorensen RU, Boehm KD, Kaplan D, Berger M. Cryptococcal osteomyelitis and cellular immunodeficiency associated with interleukin-2 deficiency. J Pediatr. 1992;121:873–9.

Publisher's Note

Springer Nature remains neutral with regard to jurisdictional claims in published maps and institutional affiliations.

Ready to submit your research? Choose BMC and benefit from:

- fast, convenient online submission
- thorough peer review by experienced researchers in your field
- rapid publication on acceptance
- support for research data, including large and complex data types
- gold Open Access which fosters wider collaboration and increased citations
- maximum visibility for your research: over 100M website views per year

At BMC, research is always in progress.

Learn more biomedcentral.com/submissions

