Open Access

Clear cell renal carcinoma synchronous with dedifferentiated liposarcoma: a case report and review of the literature

(2020) 14:4



Estefania Beltran¹, Juan Esteban Garcia-Robledo^{1,2,3*}, Lisa X. Rodríguez-Rojas⁴, Martin Rengifo⁵, Bladimir Perez⁶, Harry Pachajoa⁴ and Angela R. Zambrano²

Abstract

Background: Multiple primary malignant neoplasms are not frequent but are increasing in incidence. Some of them are associated with genetic syndromes such as von Hippel-Lindau syndrome and Li-Fraumeni syndrome. Dedifferentiated liposarcoma is one of the rarest soft tissue tumors, and clear cell renal carcinoma is the most frequent kidney cancer. The concomitant presence of these tumors is extremely rare; however, some cases have been reported, none of them presenting with liposarcoma of the limbs. We report an interesting case of a patient with synchronous multiple primary tumors presenting with a very rare liposarcoma associated with renal cell carcinoma (a very rare association). A review of the literature and a collection of similar cases published previously are also provided.

Case presentation: We report a case of a 62-year-old Hispanic man who presented to our institution with a left thigh mass compatible with dedifferentiated liposarcoma synchronous with metastatic clear cell renal carcinoma. Multiple treatment lines were provided with no response, with a further metastatic transformation. Genetic analysis by liquid biopsy showed some mutations that were not susceptible to targeted therapy. At the time of this report, the patient is undergoing palliative care because his nonresponsive metastatic disease persists.

Conclusions: We present the first reported case of clear cell renal carcinoma synchronous with dedifferentiated liposarcoma of a limb. The association between renal cell carcinoma and dedifferentiated liposarcoma is unusual, and there are few reports of this presentation in the literature. More research about these tumors along with genetic tests needs to be performed to seek a better understanding of the fundamental basis of this rare association.

Keywords: Multiple primary malignant neoplasms, Multiple primary tumors, Renal cell carcinoma, Liposarcoma, Nextgeneration sequencing

Background

Multiple primary malignant neoplasms (MPMN) are rarely seen in clinical oncology practice [1]. Even though they are not frequent, their incidence is progressively increasing, mainly because of aging and the advancements in medical technology [2]. MPMN prevalence is estimated to be between 0.7% and 11.7% [3, 4]. MPMN can be synchronous when the second tumor presents in less

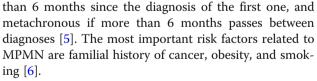

The presence of a malignant neoplasm has been shown to increase the risk of developing a second one in 20% of cases [7], and there are certain genetic conditions that might increase the risk of development of multiple tumors, such as von Hippel-Lindau (VHL) syndrome [8] and Li-Fraumeni syndrome [9].

Liposarcoma (LS) is the most common type of soft tissue tumor, representing approximately 20% of all



© The Author(s). 2020 **Open Access** This article is distributed under the terms of the Creative Commons Attribution 4.0 International License (http://creativecommons.org/licenses/by/4.0/), which permits unrestricted use, distribution, and reproduction in any medium, provided you give appropriate credit to the original author(s) and the source, provide a link to the Creative Commons license, and indicate if changes were made. The Creative Commons Public Domain Dedication waiver (http://creativecommons.org/publicdomain/zero/1.0/) applies to the data made available in this article, unless otherwise stated.

^{*} Correspondence: juan.garcia@fvl.org.co

¹Centro de Investigaciones Clínicas, Fundación Valle del Lili, CaliCarrera 98 No. 18-49Colombia

²Hematology/Oncology Department, Fundación Valle del Lili, CaliCarrera 98 No. 18-49Colombia

Full list of author information is available at the end of the article

sarcomas [10]. Dedifferentiated liposarcoma (DDLS) is a rare subtype of LS that has an aggressive behavior with high-risk histology and metastatic behavior; it accounts for a small percentage of all LS and is usually the consequence of progression from a well-differentiated LS [11].

According to the Global Cancer Observatory, during 2018, kidney cancer represented 2.2% of cancers worldwide, being the 16th most common cause of cancer and leading to approximately 1.8% of deaths related to cancer in the same year [12]. Eighty-five percent of kidney cancer cases were renal cell carcinoma (RCC), and the other 15% were renal pelvic carcinoma, a form of urothelial cancer [13]. Within RCC, clear cell renal cell carcinoma (ccRCC) is the most common type, accounting for 75–85% of RCC cases [14].

Chromosomal alterations are usually related with ccRCC [15]. The VHL tumor suppressor gene, located in chromosome 3p25.3, is frequently inactivated by deletion, microdeletion, or epigenetic mechanisms in approximately 80% of ccRCC cases [16, 17]. VHL is infrequently altered in other types of tumors [18]. Other chromosomal alterations involving translocations and deletions might also be seen in ccRCC [19].

In this article, we report a case of a Hispanic patient presenting with a very rare association of MPMN consisting of a metastatic RCC that was synchronous with DDLS. To our knowledge, this is the second case in the literature of this association and the first one in which LS presented in a limb. A review of the literature is also presented with a collection of similar cases reported previously.

Case presentation

Our patient was a 62-year-old Hispanic African American man with a family history of four first-degree relatives with prostate cancer and past intervention of meniscus surgery 19 years ago with a flexion retraction sequela, but with no other remarkable history. He had started experiencing pain and noticed a mass appearance in the left thigh in February 2017. Six months later, he was seen as an outpatient in our orthopedic surgery unit. His physical examination revealed a large increase in volume in the middle third of the anterolateral aspect of the left thigh, but no signs of inflammation were found. A left thigh open biopsy of the lesion was done on September 2017, but the results only showed hemorrhage and fibrin deposits. Because the result was not conclusive, a new left thigh open biopsy was done 1 month after the first biopsy. The conclusion after immunohistochemistry was documented on December 20, 2017 (T = 0), as a fibrous tissue infiltrated by a neoplastic lesion of mesenchymal origin mixed with hemorrhage and tumor necrosis, high-grade pleomorphic sarcoma with giant cells randomly arranged, anisocytosis, anisokaryosis, and mitosis compatible with DDLS (T2bN1M0, stage III). Complementary workup done through December 2017 included esophagogastroduodenoscopy with a finding of noninvasive chronic antral gastritis, *Helicobacter pylori*-negative, and a colonoscopy that showed grade I internal hemorrhoids and mild diverticulosis. At the patient's first clinical oncology appointment (T = 15 days), the physical examination evidenced good general health and weight of 95.2 kg. His vital signs were blood pressure 127/72 mmHg, pulse rate 109 beats/ minute, respiratory rate 16 respirations/minute, oxygen saturation 98%, and no fever. His general physical examination was unremarkable except with regard to the left extremity, which showed a great neoplastic lesion with a circumference of 70 cm and a length of 37 cm associated with inguinal edema with the presence of peripheral pulses. That same day, the patient presented to the emergency room (ER) in order to start further workup and treatment. During his time in the ER, positron emission tomography/computed tomography (CT) (Fig. 1) was performed (T = 21 days), and the results showed a hypermetabolic neoplastic mass that compromised the proximal two-thirds of the left thigh with cortical changes and retroperitoneal and inguinal adenopathies, a nonhypermetabolic hypodense lesion in the left kidney, and a hypermetabolic node in the right thyroid lobe. Thyroid and urinary tract ultrasound scans (T = 23 days) exposed a pseudonodular image in the right thyroid lobe and a solid mass in the lower pole of the left kidney. Magnetic resonance imaging (MRI) of the abdomen revealed a mass on the inferior pole of the left kidney (Fig. 2) with dimensions of $7 \times 2.9 \times 3$ cm, neoproliferative, without extracapsular or ganglionic involvement. Further studies included a percutaneous biopsy of the thyroid gland (T = 26 days) and a percutaneous CT-guided renal biopsy (T = 27 days), which showed a nonmalignant goiter and ccRCC as a new synchronic primary neoplasm (cT1aN0M0, stage I).

Treatment for LS was initiated with a first-line chemotherapy cocktail containing epirubicin (an antineoplastic agent belonging to the group of anthracyclines that intercalates between deoxyribonucleic acid (DNA) base pairs, inhibiting DNA replication and transcription) [20], ifosfamide (an antineoplastic agent belonging to the group of alkylating agents that acts in phase S of the cell cycle, interfering with DNA replication) [21], and mesna (a chemoprotective agent that reduce the risk of developing hemorrhagic cystitis after ifosfamide therapy) [22] (first cycle = 34 days; second cycle = 59 days; third cycle = 85days). During treatment, the patient developed ifosfamide neurotoxicity manifested as myoclonus and altered state of consciousness that resolved without sequelae. An unfavorable evolution was seen for the sarcoma; however, stable disease was seen for the renal carcinoma. After first-line treatment, renal tumor size decreased considerably; yet, the sarcoma did not improve at all.

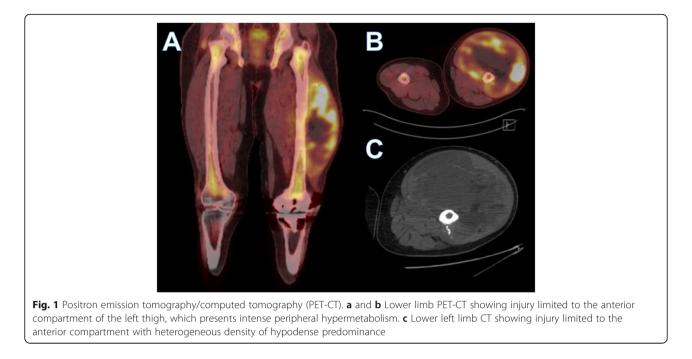

The treating physicians decided to perform radical surgery. A left hemipelvectomy was performed (T = 129 days). Second-line treatment for LS was initiated with a targeted therapy based on pazopanib, a tyrosine kinase inhibitor (T = 157 days). Despite good tolerance, a new pelvic and abdominal MRI (T = 439 days) evidenced infiltration of the iliac crest and left sacroiliac joint that

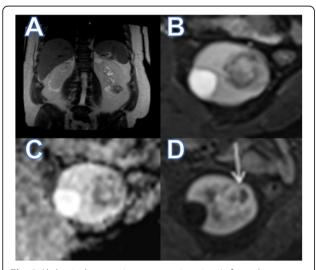

Fig. 2 Abdominal magnetic resonance imaging. Left renal mass without extracapsular involvement. **a** T2 sequence. **b** 3D volumetric interpolated breath-hold sequence T2 fat-saturated + gadolinium enhanced image. **c** Apparent diffusion coefficient (ADC) map. **d** Axial T2 fat-saturated image (arrow). Injury of heterogeneous behavior with hypodense predominance in T2 sequences (**a** and **b**) Dissemination is being restricted with representation in the ADC maps (**c**) and irregular enhancement with contrast (**d**)

infiltrated the iliopsoas muscle, left paraspinal muscle, and minor and middle left gluteal muscles. Chest, abdominal, and pelvic CT evidenced the presence of pulmonary metastases (T = 442 days); thus, a third line of treatment for LS with gemcitabine (an antineoplastic antimetabolite agent) and docetaxel (a taxane that interferes with microtubule dynamics) (first cycle = 445 days; second cycle = 467 days; third cycle = 493 days; fourth cycle = 516 days; fifth cycle = 537 days).

Another pelvic and abdominal MRI (T = 538 days) showed a nodular liver injury in segments VII and VIII. After chemotherapy, the patient received radiotherapy in the left thigh because of local tumor recurrence (T = 554 days). Finally, the patient was transferred to palliative care (T = 583 days) because there was no indication for more chemotherapy after three lines of treatment and persistent disease.

The last image obtained was a pelvic and abdominal MRI scan (T = 635 days) that visualized increased liver lesions, increased renal tumor mass, and increased pulmonary nodules; persistence of the iliac lesion; a new lesion in the right femur; and a new neoproliferative lesion in the right kidney.

Once the kidney neoplasm was identified, the patient was evaluated in the genetics department, where a normal 46, XY karyotype was found. A somatic multigenic panel was performed by next-generation sequencing in circulating tumor DNA (liquid biopsy) to look for treatment alternatives. Four mutations were detected in *BRCA2*: L638FS*9, NF1: R1846FS*17, RB1: deletion exon 24, and TP53: R282W. None of these mutations has an action indicating a clinical benefit of these histological

types of tumors (sarcoma and ccRCC). The instability state of microsatellites reported in the same test was indeterminate, and the result of germline genetic testing was negative. A summary timeline of all the remarkable events is provided in Fig. 3.

Discussion

The incidence of RCC associated with other primary tumors varies between 12% and 30% of all RCC tumors. Second primary tumor locations, in order of frequency, are gastrointestinal, head and neck, uterine, and prostate. According to the literature, 90% of these secondary tumors are solid tumors [23], as in our patient's case.

Males account for approximately 61% of RCC cases and for 63% of deaths related to it [23]. Patients with RCC have a threefold risk of developing a second primary tumor compared with other oncology patients in whom the first tumor is not an RCC.

We report a case of a patient with two synchronous primary malignant tumors (DDLS and left ccRCC). ccRCC was found as an incidentaloma with no symptoms of RCC. The patient's karyotype was normal. Four pathogenic mutations were detected in the liquid biopsy, in the *BRCA2*, *NF1*, *RB1*, and *TP53* genes, which have not been related to a therapeutic benefit in terms of targeted therapy for these types of tumors. The patient was sent for genetic counseling for evaluation and to rule out hereditary cancer syndromes.

To our knowledge, this is the first report of ccRCC associated with DDLS from a limb. A total of six previous cases of RCC and LS have been reported, one of them a heart DDLS. All cases are summarized in Table 1.

RCCs have been seen to be associated with diverse second and even third primary tumors; however, their biological mechanisms are poorly understood. Some evidence shows a relationship between gastrointestinal stromal tumor and RCC, where genes coding for tyrosine kinase receptors such as c-MET and c-KIT might be involved, establishing the consideration of using tyrosine kinase inhibitors with the same target to treat them, but no other mechanisms have been proposed to date.

Our case is especially rare. DDLS only behaves as a metastatic disease in about 15% of cases [32]; most patients develop this tumor in the retroperitoneum, with

	017	
2017	1/02/2017 - Symptom onset	
	017	
17/08/2017 - 1st Orthopedia appointment 2017		
2017	0/09/2017 - 1st left leg biopsy	
20/12/2017 - New left leg biopsy, diagnosis	018	
confirmed (T=0) 2018	4/01/2018 - 1st Oncology appointment (T=15)	
23/01/2018 - 1 Cycle:	018	
Ifosfamide/Epirubicin/MESNA (T=34)		
	/02/2018 - 2 Cycle: osfamide/Epirubicin/MESNA (T=59)	
14/03/2018 - 3 Cycle:	018	
Ifosfamide/Epirubicin/MESNA (T=85) 2018	7/04/2018 - Left hemipelvectomy surgery	
	=129) 019	
25/05/2018 - Start of Pazopanib (T=157)		
2019	8/03/2019 - Iliac crest infiltration (T=439)	
11/03/2019 - Pulmonary metastases (T=442)	019	
2019		
	/03/2019 - 1 Cycle: Gemcitabine/Docetaxel =445) 019	
05/04/2019 - 2 Cycle: Gemcitabine/Docetaxel	eio	
(T=46?) 2019	1/05/2019 - 3 Cycle: Gemcitabine/Docetaxel	
	=493) 019	
24/05/2019 - 4 Cycle: Gemcitabine/Docetaxel (T=516) 2019		
2019	i/06/2019 - 5 Cycle: Gemcitabine/Docetaxel	
15/06/2019 - Liver metastases (T=538)	≡537) 019	
2019		
	10/07/2019 - Radiotherapy (T=554)	

Tuble 1 Summary of previously reported cases of patients with renar cell carenomia concommant with hiposarcom	Table 1 Summary of	previously reported	cases of pa	atients with renal	cell carcinoma	concomitant with liposarcoma
--	--------------------	---------------------	-------------	--------------------	----------------	------------------------------

Year of report	Age at diagnosis (years)	Sex	RCC histological type	RCC laterality	Location of liposarcoma	Reference
1994	71	Male	Granular cell	Right	Perirenal	Lewis et al. [24]
2003	58	Male	Papillary	Left	Cardiac	Gałazka <i>et al.</i> [25]
2008	79	Male	Papillary	Left	Retroperitoneum	Williamson <i>et al.</i> [26]
2009	60	Male	Clear cell	Right	Perirenal	Kinebuchi <i>et al.</i> [27]
2013	74	Male	Papillary	Left	Retroperitoneum	Frank <i>et al</i> . [28]
2014	34	Male	Clear cell	Left	Retroperitoneum	Hoshi <i>et al</i> . [29]
2014	55	Male	Clear cell	Left	Perirenal	Liu <i>et al</i> . [30]
2016	61	Female	Not mentioned	Right	Retroperitoneum	Reznichenko [31]

RCC renal cell carcinoma

very few cases developing in the limbs. Even though its etiology is unknown, it is related to some genetic alterations in the *MDM2*, *HMGA2*, and *CDK4* genes [33], which our patient did not have. Disease-specific 5-year overall survival (5yOS) is 44%; however, this is dependent on location, and some data show that patients with DDLS with limb lesions have a 5yOS > 90% [34].

We found some limitations manifested in the impossibility of finding a causal germline mutation that could explain the development of both tumors in our patient. Because of financial limitations of the patient, genetic analyses were deferred to some months after the initial diagnosis. No cultural limitations were present.

Conclusions

Patients with RCC are at increased risk of developing a second primary solid malignancy. RCC associated with LS is a very rare presentation, and when evaluated by subtype, DDLS associated with RCC is very infrequent, with only two cases reported in the literature, including the present report.

Abbreviations

5yOS: 5-year overall survival; ccRCC: Clear cell renal cell carcinoma; DDLS: Dedifferentiated liposarcoma; LS: Liposarcoma; MPMN: Multiple primary malignant neoplasms; MRI: Magnetic resonance imaging; PET/ CT: Positron emission tomography/computed tomography; RCC: Renal cell carcinoma; VHL: Von Hippel-Lindau

Acknowledgements

We acknowledge the patient and his family, who allowed us to share this scientifically and medically interesting case for the sake of broadening scientific knowledge.

Authors' contributions

EB and JEGR reviewed patients' clinical records and wrote the manuscript (equal contributors). LXRR performed the genetic panel and its interpretation. MR interpreted diagnostic images. HP performed genetic testing and BP performed histopathological analysis. ARZ is the principal investigator of the clinical oncology unit and the main physician in charge of patients' treatment. All authors read and approved the final manuscript.

Funding

We did not receive any funding for any of the manuscript's writing and preparation phases.

Availability of data and materials

Not applicable.

Ethics approval and consent to participate

The manuscript and the consent to participate were approved by the Institutional Review Board of Fundación Valle del Lili, named "Comité de Ética e Investigación Biomédica", with the reference number 323 and according to the local regulations.

Consent for publication

Written informed consent was obtained from the patient for publication of this case report and any accompanying images. A copy of the written consent is available for review by the Editor-in-Chief of this journal.

Competing interests

The authors declare that they have no competing interests.

Author details

¹Centro de Investigaciones Clínicas, Fundación Valle del Lili, CaliCarrera 98 No. 18-49Colombia. ²Hematology/Oncology Department, Fundación Valle del Lili, CaliCarrera 98 No. 18-49Colombia. ³Faculty of Health Sciences, Universidad Icesi, CaliCalle 18 No. 122-135Colombia. ⁴Human Genetics Department, Fundación Valle del Lili, CaliCarrera 98 No. 18-49Colombia. ⁵Diagnostic Imaging Department, Fundación Valle del Lili, CaliCarrera 98 No. 18-49Colombia. ⁶Pathology Department, Fundación Valle del Lili, CaliCarrera 98 No. 18-49Colombia.

Received: 24 September 2019 Accepted: 20 November 2019 Published online: 08 January 2020

References

- Vuckovic N, Andrejic B, Djolai M, Zivojinov S, Sarcev K, Vuckovic D. Double primary tumors-renal cell carcinoma and duodenal mucinous adenocarcinoma. Balkan Med J. 2012;29(4):440–3.
- Sato S, Shinohara N, Suzuki S, Harabayashi T, Koyanagi T. Multiple primary malignancies in Japanese patients with renal cell carcinoma. Int J Urol. 2004; 11(5):269–75.
- Pang L, Liu G, Shi H, Hu P, Li B, Cheng D. Nineteen cases with synchronous multiple primary cancers studied by ¹⁸F-FDG PET/CT. Hell J Nucl Med. 2017; 20(1):36–40.
- Adeyanju M, Ilori A. Multiple primary tumors. Niger J Clin Pract. 2017;20(10): 1346.
- Kim JH, Rha SY, Kim C, Kim GM, Yoon SH, Kim KH, et al. Clinicopathologic features of metachronous or synchronous gastric cancer patients with three or more primary sites. Cancer Res Treat. 2011;42(4):217.
- Buitrago CLF, Martinez LMS, Daza FP, Ruiz CA, Cárdenas AM, Vega J, et al. Tumores primarios múltiples sincrónicos: carcinoma de células renales y colorrectal. Rev Urol Colomb. 2017;26:159–63. https://www.redalyc.org/ articulo.oa?id=149153548003
- Facundo H, Oliveros R, Mesa JA. Tres cánceres primarios simultáneos: reporte de caso y revisión de la literatura. Rev Colomb Cancerol. 2017;21(1): 33–7. Available from: https://linkinghub.elsevier.com/retrieve/pii/S0123 901516300336. Accessed 2 May 2019.

- Varshney N, Kebede AA, Owusu-Dapaah H, Lather J, Kaushik M, Bhullar JS. A review of von Hippel-Lindau syndrome. J Kidney Cancer VHL. 2017;4(3):20–9.
- 9. Malkin D. Li-Fraumeni syndrome. Genes Cancer. 2011;2(4):475–84.
- Nassif NA, Tseng W, Borges C, Chen P, Eisenberg B. Recent advances in the management of liposarcoma. F1000Res. 2016;5:2907.
- Kooby DA, Antonescu CR, Brennan MF, Singer S. Atypical lipomatous tumor/ well-differentiated liposarcoma of the extremity and trunk wall: importance of histological subtype with treatment recommendations. Ann Surg Oncol. 2004;11(1):78–84.
- Bray F, Ferlay J, Soerjomataram I, Siegel RL, Torre LA, Jemal A. Global cancer statistics 2018: GLOBOCAN estimates of incidence and mortality worldwide for 36 cancers in 185 countries. CA Cancer J Clin. 2018;68(6):394–424.
- Lipworth L, Tarone RE, McLaughlin JK. Renal cell cancer among African Americans: an epidemiologic review. BMC Cancer. 2011;11:133.
- 14. Protzel C, Maruschke M, Hakenberg OW. Epidemiology, aetiology, and pathogenesis of renal cell carcinoma. Eur Urol Suppl. 2012;11:52–9.
- Kuroda N, Tamura M, Shiotsu T, Nakamura S, Taguchi T, Tominaga A, et al. Chromosomal abnormalities of clear cell renal cell carcinoma: frequent gain of chromosome 7. Pathol Int. 2010;60(1):9–13.
- Nickerson ML, Jaeger E, Shi Y, Durocher JA, Mahurkar S, Zaridze D, et al. Improved identification of von Hippel-Lindau gene alterations in clear cell renal tumors. Clin Cancer Res. 2008;14(15):4726–34.
- Sato Y, Yoshizato T, Shiraishi Y, Maekawa S, Okuno Y, Kamura T, et al. Integrated molecular analysis of clear-cell renal cell carcinoma. Nat Genet. 2013;45(8):860–7.
- Brugarolas J. Molecular genetics of clear-cell renal cell carcinoma. J Clin Oncol. 2014;32(18):1968–76.
- 19. Ricketts CJ, Linehan WM. Multi-regional sequencing elucidates the evolution of clear cell renal cell carcinoma. Cell. 2018;173:540–2.
- Cai F, Luis MAF, Lin X, Wang M, Cai L, Cen C, et al. Anthracycline-induced cardiotoxicity in the chemotherapy treatment of breast cancer: preventive strategies and treatment. Mol Clin Oncol. 2019;11:15–23.
- 21. Zhang J, Tian Q, Zhou SF. Clinical pharmacology of cyclophosphamide and ifosfamide. Curr Drug Ther. 2008;1(1):55–84.
- Matz EL, Hsieh MH. Review of advances in uroprotective agents for cyclophosphamide- and ifosfamide-induced hemorrhagic cystitis. Urology. 2017;100:16–9.
- Chakraborty S, Tarantolo SR, Batra SK, Hauke RJ. Incidence and prognostic significance of second primary cancers in renal cell carcinoma. Am J Clin Oncol Cancer Clin Trials. 2013;36(2):132–42.
- 24. Lewis DJ, Moul JW, Williams SC, Sesterhenn IA, Colon E. Perirenal liposarcoma containing extramedullary hematopoiesis associated with renal cell carcinoma. Urology. 1994;43(1):106–9.
- Gałazka K, Ciezarek M, Soja J, Krzanowski M, Szlubowski A, Sydor K, et al. Synchronous primary heart liposarcoma and papillary renal carcinoma – a case report. Polish J Pathol. 2003;54(2):153–9.
- Williamson JML, König TC, Canelo R. Incidental finding of renal cell carcinoma in recurrent retroperitoneal liposarcoma. Ann R Coll Surg Engl. 2008;90(1):W4–5.
- Kinebuchi Y, Ishizuka O, Minagawa T, Nisizawa O, Shimojo H. Concurrent perirenal liposarcoma associated with renal cell carcinoma. Hinyokika Kiyo. 2009;55(9):571–4.
- Frank RM, Velasco JM. Surgical management of incidental renal tumor during excision of retroperitoneal liposarcoma and osteogenic sarcoma. Am Surg. 2013;79(2):E88–90.
- Hoshi S, Hayashi N, Yagi M, Ookubo T, Muto A, Sugano O, *et al.* Long term survival in a case of concurrent retroperitoneal liposarcoma and renal cell carcinoma: a case report. BMC Res Notes. 2014;7(1):538.
- Liu Z, Xu Y, Long J, Guo K, Du R. A case report of huge perirenal liposarcoma associated with renal cell carcinoma and reviews of three previous cases. Int J Clin Exp Med. 2014;7(11):4526–9.
- Reznichenko AA. Simultaneous renal cell carcinoma and giant retroperitoneal liposarcoma involving small intestine. Case Rep Surg. 2016; 2016;6021909.
- Moyon FX, Moyon MA, Tufiño JF, Yu A, Mafla OL, Molina GA. Massive retroperitoneal dedifferentiated liposarcoma in a young patient. J Surg Case Rep. 2018;2018(10):rjy272.
- Livingston JA, Bugano D, Barbo A, Lin H, Madewell JE, Wang WL, et al. Role of chemotherapy in dedifferentiated liposarcoma of the retroperitoneum: defining the benefit and challenges of the standard. Sci Rep. 2017;7(1): 11836.

 Knebel C, Lenze U, Pohlig F, Lenze F, Harrasser N, Suren C, et al. Prognostic factors and outcome of liposarcoma patients: a retrospective evaluation over 15 years. BMC Cancer. 2017;17:410.

Publisher's Note

Springer Nature remains neutral with regard to jurisdictional claims in published maps and institutional affiliations.

Ready to submit your research? Choose BMC and benefit from:

- fast, convenient online submission
- · thorough peer review by experienced researchers in your field
- rapid publication on acceptance
- support for research data, including large and complex data types
- gold Open Access which fosters wider collaboration and increased citations
- maximum visibility for your research: over 100M website views per year

At BMC, research is always in progress.

Learn more biomedcentral.com/submissions

