CASE REPORT

Contralateral migration of Kirschner wire from right acromioclavicular joint to left side of neck: a case report

How-Yun Ko¹ and Ka-Wo Lee^{1,2,3*}

Abstract

Background: Kirschner wire migration is one of the most common complications after internal fixation of fracture or dislocation in the shoulder region. However, cases of contralateral wire migration are rare. We present a case of contralateral loosened Kirschner wire migration from the right acromioclavicular joint to the left side of the neck without damage to any important structures or great vessels.

Case presentation: We report a case of a loosened Kirschner wire migrating from the right acromioclavicular joint to the left side of the neck in a 34-year-old Taiwanese man following a route of transversal, descendant, and then ascendant directions. The Kirschner wire was removed by exploratory neck dissection under C-arm fluoroscopy assistance without complication.

Conclusion: Wire migration may occur after surgical treatment with or without clinical complaint. Several hypotheses for the mechanism of wire migration have been postulated, including muscular activity, respiratory motion, gravity, and motion of upper extremity. Therefore, the importance of follow-up should be communicated to the patient. Once wire loosening or migration is noted, the implant should be removed immediately under intraoperative C-arm fluoroscopy or ultrasound assistance.

Keywords: Kirschner wire , Contralateral migration , Clavicle fracture

Background

Kirschner wire (K-wire) is one of the most commonly used implants in the management of fracture or dislocation in the shoulder region. Despite good outcomes, there are several complications after K-wire fixation, and wire migration is one of the most frequent complications. Several catastrophic complications had been reported due to wire migration, such as wire penetrations into the heart, spinal cord, lungs, trachea, great vessel, and abdominal cavity [1-6]. Here, we present a patient with contralateral loosened K-wire migration from the right acromioclavicular (AC) joint to the left side of the neck.

* Correspondence: kawolee@kmu.edu.tw

Full list of author information is available at the end of the article

Case presentation

A 34-year-old Taiwanese man presented to our emergency department with a 3-day history of coughing and chest tightness. He had a history of essential hypertension and congestive heart failure followed up at our cardiovascular department and under medication control. He was an express delivery worker with right hand dominance.

A chest radiograph on November 16, 2018, revealed metallic internal fixation pins and wire over his right clavicle, and an unidentified object of metallic density at the left side of his upper neck. A further cervical spine radiograph was arranged, which revealed a foreign body of metallic density crossing over the C2–C4 level on the left side of his neck (Fig. 1) that indicated a loosened K-wire. He recalled that he had suffered from a right clavicle fracture which was operated on for wire fixation approximately 15 years ago, but had lost follow-up since then. Palpation of his neck revealed no palpable foreign body. His oral cavity was clear, and findings on

© The Author(s). 2019 **Open Access** This article is distributed under the terms of the Creative Commons Attribution 4.0 International License (http://creativecommons.org/licenses/by/4.0/), which permits unrestricted use, distribution, and reproduction in any medium, provided you give appropriate credit to the original author(s) and the source, provide a link to the Creative Commons license, and indicate if changes were made. The Creative Commons Public Domain Dedication waiver (http://creativecommons.org/publicdomain/zero/1.0/) applies to the data made available in this article, unless otherwise stated.





Open Access

¹Department of Otorhinolaryngology – Head and Neck Surgery, Kaohsiung Medical University Hospital, No.100, TzYou 1st Road, Kaohsiung City 807, Taiwan

²Faculty of Medicine, College of Medicine, Kaohsiung Medical University, Kaohsiung, Taiwan

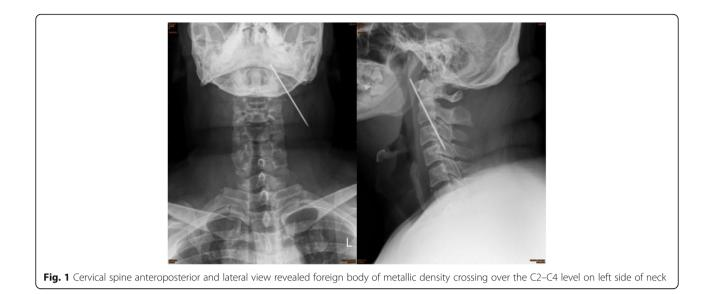

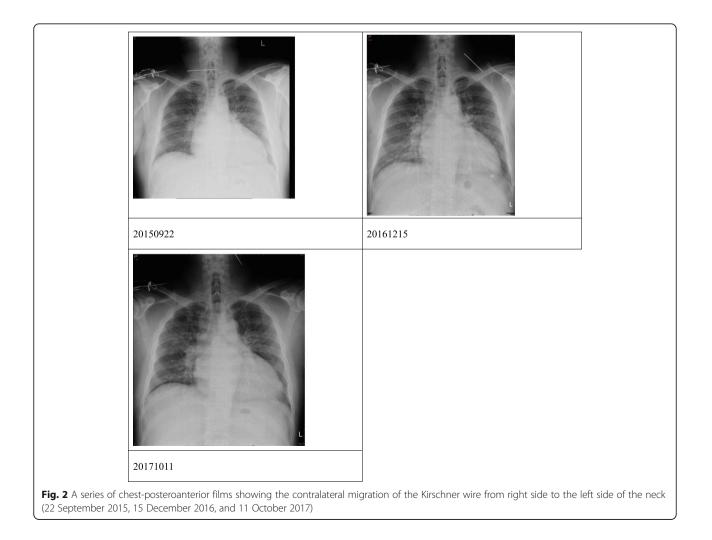

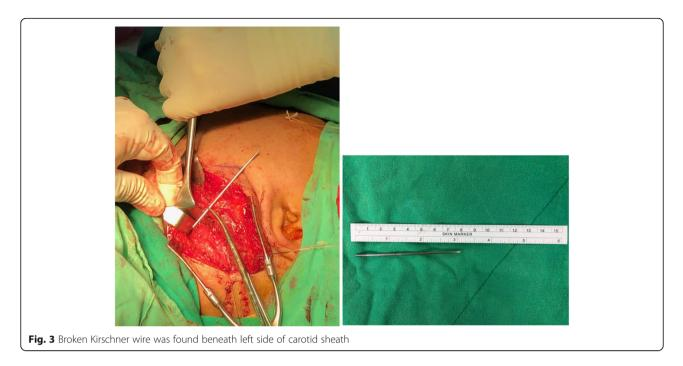

nasopharyngoscopy were also normal. A series of chest radiographs from 3 years ago showed that the wire had migrated from the right AC joint to the left side of his neck (Fig. 2). Computed tomography angiography was performed to evaluate the position of the K-wire regarding the major vessels. The wire was removed by exploratory neck dissection under C-arm fluoroscopy assistance. The wire was found beneath the carotid sheath and removed by gentle traction along its axis (Fig. 3). His postoperation recovery was uneventful, and he was discharged 4 days later.

Discussion and conclusion

The mechanisms of wire migration remain obscure. Several hypotheses have been postulated, including muscular activity, respiratory motion, gravity, and motion of upper extremity [5, 7-9]. In our case, our patient uses a large range of motions of his upper extremities in his work in express delivery. This may reasonably contribute to the long-range migration of the wire. The route of wire migrations can be categorized into three directions according to the axis between the wire and the spine: transversal, ascendant, and descendant [10]. However, the wire migration route in this case contained all three directions, which is rare. This case featured 3 years of continual chest radiography tracking the loosened Kwire, which gradually migrated from the right AC joint to left side of the neck, following a route of transversal, descendant, then ascendant directions (Fig. 2). To the best of our knowledge, this is the first documented case of contralateral K-wire migration without damage to any important structures or great vessels in the neck.

Some authors strongly advised that patients with K-wire fixations be followed up regularly every 4 weeks, and the wire be removed once therapeutic outcomes have been obtained [8, 11, 12]. If any sign of wire loosening or migration is present, immediate removal is required. However, it is sometimes difficult to precisely locate the migrated implant intraoperatively [5]. Furthermore, postural change such as head turning during the procedure may lead to further migration of implant. Hence, intraoperative C-arm fluoroscopy or ultrasound may provide real-time images to locate the migrated foreign body [13].

Wire migrations may occur after surgical treatments with or without clinical complaint. Moreover, all types of wires (smooth, threaded, or bent) have been reported to migrate [7, 14]. Therefore, use of wire in bone fixation – especially in the shoulder girdle region – requires extra caution during the follow-up. Patients with wire fixation should be instructed on the importance of follow-up, and routine radiograph tracking should be conducted every 4 weeks [7]. Once wire loosening or migration is noted, the implant should be removed immediately under intraoperative C-arm fluoroscopy or ultrasound assistance.

Abbreviations

AC: Acromioclavicular; K-wire: Kirschner wire

Acknowledgements

Not applicable.

Authors' contributions

KWL conceived/designed the study and contributed new methods/models. HYK and KWL performed the research and analyzed data. HYK wrote the paper. Both authors read and approved the final manuscript.

Funding

Not applicable.

Availability of data and materials

Not applicable.

Ethics approval and consent to participate

This study was approved by the Kaohsiung Medical University Hospital Institutional Review Board (KMUH-IRB-E(I)- 20190329) and informed written consent was obtained from the patient.

Consent for publication

Written informed consent was obtained from the patient for publication of this case report and any accompanying images. A copy of the written consent is available for review by the Editor-in-Chief of this journal.

Competing interests

The authors declare that they have no competing interests.

Author details

¹Department of Otorhinolaryngology – Head and Neck Surgery, Kaohsiung Medical University Hospital, No.100, TzYou 1st Road, Kaohsiung City 807, Taiwan. ²Faculty of Medicine, College of Medicine, Kaohsiung Medical University, Kaohsiung, Taiwan. ³Department of Otorhinolaryngology, Kaohsiung Municipal Ta-Tung Hospital, Kaohsiung, Taiwan.

Received: 24 July 2019 Accepted: 27 September 2019 Published online: 11 December 2019

References

- Tan L, Sun DH, Yu T, Wang L, Zhu D, Li YH. Death Due to Intra-aortic Migration of Kirschner Wire From the Clavicle: A Case Report and Review of the Literature. Medicine (Baltimore). 2016;95(21):e3741.
- Regel JP, Pospiech J, Aalders TA, Ruchholtz S. Intraspinal migration of a Kirschner wire 3 months after clavicular fracture fixation. Neurosurg Rev. 2014;25(1–2):110–2.
- Loncán LIC, Sempere DF, Ajuria JE. Brown-Sequard syndrome caused by a Kirschner wire as a complication of clavicular osteosynthesis. Spinal Cord. 1998;36(11):797–9.
- Mellado JM, Calmet J, Garcia Forcada IL, Sauri A, Gine J. Early intrathoracic migration of Kirschner wires used for percutaneous osteosynthesis of a twopart humeral neck fracture: a case report. Emerg Radiol. 2004;11(1):49–52.
- Ballas R, Bonnel F. Endopelvic migration of a sternoclavicular K-wire. Case report and review of literature. Orthop Traumatol Surg Res. 2012;98(1):118–21.
- Foster GT, Chetty KG, Mahutte K, Kim JB, Sasse SA. Hemoptysis Due to Migration of a Fractured Kirschner Wire. Chest. 2001;119(4):1285–6.
- Lyons FA, Rockwood CA Jr. Migration of pins used in operations on the shoulder. J Bone Joint Surg Am. 1990;72(8):1262–7.
- Lindsey RW, Gutowski WT. The migration of a broken pin following fixation of the acromioclavicular joint. A case report and review of the literature. Orthopedics. 1986;9(3):413–6.
- Leppilahti J, Jalovaara P. Migration of Kirschner wires following fixation of the clavicle-a report of 2 cases. Acta Orthop Scand. 2009;70(5):517–9.
- N'da HA, Drogba KL, Konan LM, Haidara A, Varlet G. Spinal kirschner wire migration after surgical treatment of clavicular fracture or acromioclavicular joint dislocation: Report of a case and meta-analysis. Interdiscip Neurosurg. 2018;12:36–40.
- Fransen P, Bourgeois S, Rommens J. Kirschner wire migration causing spinal cord injury one year after internal fixation of a clavicle fracture. Acta Orthop Belg. 2007;73(3):390–2.
- Batin S, Ozan F, Gurbuz K, Uzun E, Kayali C, Altay T. Migration of a Broken Kirschner Wire after Surgical Treatment of Acromioclavicular Joint Dislocation. Case Rep Surg. 2016;2016:6804670.
- Jung S, Lim H, Koh SH, Jung SW. Management of Foreign Object Migration and Surgical Removal with C-Arm Fluoroscopy. Arch Plast Surg. 2015;42(4):492–4.
- Cerruti P, Mangano T, Giovale M, Repetto I. Early asymptomatic intrathoracic migration of a threaded pin after proximal humeral osteosynthesis. Int J Shoulder Surg. 2016;10(1):41–3.

Publisher's Note

Springer Nature remains neutral with regard to jurisdictional claims in published maps and institutional affiliations.

Ready to submit your research? Choose BMC and benefit from:

- fast, convenient online submission
- · thorough peer review by experienced researchers in your field
- rapid publication on acceptance
- support for research data, including large and complex data types
- gold Open Access which fosters wider collaboration and increased citations
- maximum visibility for your research: over 100M website views per year

At BMC, research is always in progress.

Learn more biomedcentral.com/submissions

