CASE REPORT

Open Access



A back-to-back tumor composed of papillary renal cell carcinoma and oncocytoma treated by laparoscopic partial nephrectomy: a case report

Su Hwan Kang, Won Tae Seo, Pil Moon Kang, Hyun Yul Rhew, Yo Han Jeon, Bong Kwon Cheon and Taek Sang Kim^*

Abstract

Background: Renal oncocytoma is the most common benign renal tumor, and papillary renal cell carcinoma is the second most common histologic subtype of renal cell carcinoma. Renal tumors containing different components such as papillary renal cell carcinoma and oncocytoma are extremely rare.

Case presentation: A renal mass was incidentally detected in a 52-year-old Korean woman, and a computed tomographic scan showed a 32-mm multicystic mass with some calcifications in the lower pole of the right kidney. She underwent laparoscopic partial nephrectomy without any perioperative complications. We found a papillary renal cell carcinoma and an oncocytoma in a tumor mass.

Conclusions: The possibility of a mixed malignant tumor should be considered while treating benign tumors such as oncocytoma.

Keywords: Collison tumor, Hybrid tumor, Laparoscopic partial nephrectomy, Papillary renal cell carcinoma, Renal oncocytoma

Background

Renal oncocytoma is the most common benign renal tumor. It appears as an enhancing renal mass on computed tomographic images and is indistinguishable from renal cell carcinoma (RCC). It accounts for 3% to 7% of all kidney tumors [1]. It is derived from intercalated cells of distal renal tubules. Papillary renal cell carcinoma (PRCC) is the second common histologic subtype of RCC, and it accounts for 10% to 15% of all RCCs [2]. PRCC can be divided into subtypes 1 and 2; subtype 2 is a more aggressive subtype [3]. PRCC arises from proximal renal tubules. Occasionally, it has been reported that hybrid tumors of the kidney contain chromophobe RCC and oncocytoma, because they are a closely related spectrum of neoplasms, although one is benign and the

* Correspondence: threeb74@naver.com

other is malignant. However, other hybrid tumors of the kidney are very rare, and we report a case of a patient with a back-to-back tumor that contained oncocytoma and PRCC components.

Case presentation

In December 2015, an asymptomatic 52-year-old Korean woman with hypertension was referred to our hospital because of a right-sided renal mass detected on transabdominal ultrasound. She was a housewife and did not have any medical history. Her physical examination was unremarkable, and routine laboratory studies did not document any abnormalities (creatinine 0.47 mg/dl, normal complete blood count, normal liver function test, normal serum electrolyte concentrations, microscopic hematuria 2+).

Computed tomography (CT) of the abdomen demonstrated a 32-mm multicystic mass with some calcifications in the lower pole of the right kidney (Fig. 1). At



© The Author(s). 2018 **Open Access** This article is distributed under the terms of the Creative Commons Attribution 4.0 International License (http://creativecommons.org/licenses/by/4.0/), which permits unrestricted use, distribution, and reproduction in any medium, provided you give appropriate credit to the original author(s) and the source, provide a link to the Creative Commons license, and indicate if changes were made. The Creative Commons Public Domain Dedication waiver (http://creativecommons.org/publicdomain/zero/1.0/) applies to the data made available in this article, unless otherwise stated.

Departments of Urology and pathology, Kosin University Gospel Hospital, Kosin University College of Medicine, 262 Gamcheon-ro, Seo-gu, Busan 49267, South Korea

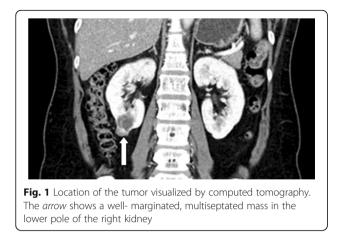

the lower end of the mass, a small additional mass was detected, but it was thought to be part of the multicystic mass. The patient underwent laparoscopic partial nephrectomy. The bullous tumor was found in the operative field at the lower pole of the right kidney. The tumor was marked by a monopolar hook electrode, and it was excised using 10-mm Metzenbaum scissors with minimal safety margins. Clamping of the renal artery was performed, followed by gentle resection with a harmonic blade. After resection of the tumor, it was confirmed that the kidney calyx was opened. The opened calyx and remnant renal parenchyma were closed with a V-Loc™ (Covidien, Dublin, Ireland) and 3-0 Vicryl suture (Ethicon, Somerville, NJ, USA). The clamping time was 27 minutes. The patient was discharged 7 days after surgery without any postoperative complications. She did not receive chemotherapy or any other treatment after surgery, and we have been following her for 2 years.

Grossly, the ovoid mass was well circumscribed and measured $3.5 \times 2.7 \times 2.5$ cm, and on sections, the mass was composed of two back-to-back masses (Fig. 2). The mass was 0.7 mm and 0.5 mm away from the renal capsular margin and the renal parenchymal margin, respectively. The larger mass was cystic, and it was filled with tan necrotic material. The smaller mass was bright brown and solid with numerous tiny cystic spaces. The larger mass measured 2.6×2.5 cm in cross-sectional diameter, and the smaller mass was 1.5×1.5 cm in cross-sectional diameter.

Microscopically, the smaller mass showed solid nest architecture of low cuboidal eosinophilic cells admixed with cystic spaces lined by low cuboidal eosinophilic cells (Fig. 3). These epithelial cells had abundant, densely granular cytoplasm and uniform, round, bland nuclei with no mitoses. There was a focal area of tubular or cystic structures lined by atypical epithelial cells with a hobnail appearance. Focally, these atypical tubules or cysts were admixed with the oncocytoma component. A few cystic spaces were lined by oncocytes that abruptly

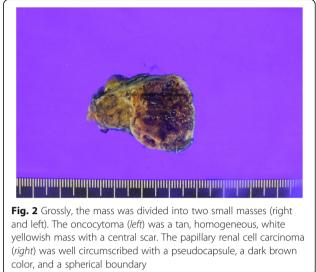

continued with these atypical epithelial lining cells. These atypical epithelial cells had round, ovoid, or occasionally cleaved nuclei and small to moderate amounts of eosinophilic or occasionally clear cytoplasm. The size of the nuclei of these atypical cells was 1.5-2 times that of the nuclei of the onocytoma, with an increased nuclear/cytoplasmic ratio and visible or prominent nucleoli. There were occasionally papillary protrusions in the atypical tubules or cystic spaces. Immunohistochemical staining showed that the cells of the oncocytoma were immunopositive for CD117 but negative for cytokeratin 7, vimentin, CD10, and α-methylacyl-coenzyme A racemase (AMACR). The atypical tubular and cystic epithelial cells were immunopositive for cytokeratin 7 and vimentin and focally positive for CD10, but they were negative for CD117 and AMACR. The histological and immunohistochemical results were consistent with a hybrid neoplasm composed of PRCC and oncocytoma.

The preoperative creatinine level was 0.47 mg/dl, and the estimated glomerular filtration rate (eGFR) calculated by the Modification of Diet in Renal Disease equation was ≥ 120 ml/minute/1.73m². At the 12-month follow-up after surgery, the patient's creatinine level was 0.52 mg/dl, and her eGFR was ≥ 120 ml/minute/1.73m². There was no evidence of recurrence on chest or abdominal CT.

Discussion

We report the characteristics of a hybrid tumor of the kidney. This tumor is occasionally called a "collision tumor." The term *collision tumor* refers to coexistent but independent tumors that are histologically distinct [4]. Collision tumors in the kidney have been described, and they mostly have included oncocytoma and chromophobe RCC. Hereditary disease such as

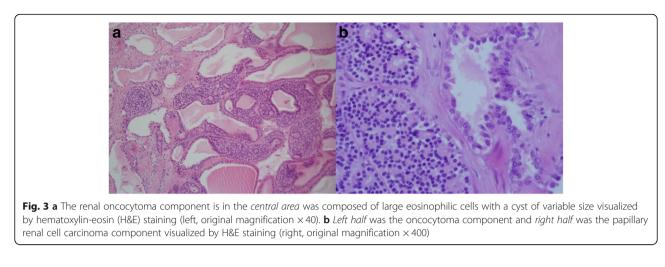

Birt-Hogg-Dubé syndrome shows coexistence of oncocytoma and other RCCs of an origin similar to that of chromophobe RCC [5]. PRCC and oncocytoma have different cellular origins, and therefore such a hybrid tumor is very rare.

To the best of our knowledge, about six other case reports have been reported to date, which makes our patient's case the seventh. The previously reported cases are summarized in Table 1. Unlike the other reported patients, our patient was relatively young at 52 years old, and she had a high Fuhrman grade of 3. In all of the previous cases, oncocytoma was larger than PRCC. Our patient's case was an exception. Microscopically, the PRCC portion expanded to the oncocytoma portion, and therefore the oncocytoma portion showed mixed characteristics of PRCC and oncocytoma.

Table 1 Previously reported cases of hybrid tumor composed of papillary renal cell carcinoma and oncocytoma

| Study | Age (years) /sex | PRCC size (cm) | Fuhrman grade | PRCC subtype | Treatment | Follow-up outcome |
|---------------------------------------------|------------------------|----------------------|------------------|-----------------|-----------------------|----------------------|
| Rowsell et al. [6] | 75/M | 0.7 | 2 | 1 | Ρ | NA |
| Floyd <i>et al</i> . [7] | 73/F | 1.5 | NA | 2 | Р | NA |
| Sejben <i>et al</i> . [<mark>8</mark>] | 68/M | 1.0 | 2 | 2 | R | 8 |
| Vasuri <i>et al</i> . [9] | 69/M | NA | NA | NA | ? | NA |
| Ozer et al. [10] | 74/M | 1.7 | NA | 2 | R | 18 |
| Goyal <i>et al</i> . [11] | 78/M | 1.0 | 2 | ? | P (hand- assisted) | 28 |
| Our patient | 52/F | 2.6 | 3 | 1 | LP | 13 |

Abbreviations: P Partial nephrectomy, R Radical nephrectomy, LP Laparoscopic partial nephrectomy, NA Not available, PRCC Papillary renal cell carcinoma

Conclusions

Oncocytoma is a common benign tumor, and occasionally a small renal mass such as a benign tumor is treated with active surveillance or ablation. We treated this ambiguous tumor by laparoscopic partial nephrectomy. The possibility of a mixed malignant tumor should be considered while treating benign tumors such as oncocytoma.

Acknowledgements

Not applicable.

Funding

No funding was received.

Availability of data and materials

The datasets used and/or analyzed during the present study are available from the corresponding author on reasonable request.

Authors' contributions

TSK conceived of and designed the report. WTS and YHJ acquired data. SHK analyzed and interpreted data. PMK drafted the manuscript. BKC critically revised the manuscript for important intellectual content. HYR provided supervision. All authors read and approved the final manuscript.

Ethics approval and consent to participate

This study has been approved by institutional review board of the Kosin University Gospel Hospital.

Consent for publication

Written informed consent was obtained from the patient for publication of this case report and any accompanying images. A copy of the written consent is available for review by the Editor-in-Chief of this journal.

Competing interests

The authors declare that they have no competing interests.

Publisher's Note

Springer Nature remains neutral with regard to jurisdictional claims in published maps and institutional affiliations.

Received: 12 February 2018 Accepted: 19 March 2018 Published online: 21 May 2018

References

 Morra MN, Das S. Renal oncocytoma: a review of histogenesis, histopathology, diagnosis and treatment. J Urol. 1993;150(2 Pt 1):295–302.

- Sukov WR, Lohse CM, Leibovich BC, et al. Clinical and pathological features associated with prognosis in patients with papillary renal cell carcinoma. J Urol. 2012;187:54–9.
- Pignot G, Elie C, Conquy S, et al. Survival analysis of 130 patients with papillary renal cell carcinoma: prognostic utility of type 1 and type 2 subclassification. Urology. 2007;69:230–5.
- Brandwein-Gensler M, Urken M, Wang B. Collision tumor of the thyroid: a case report of metastatic liposarcoma plus papillary thyroid carcinoma. Head Neck. 2004;26:637–41.
- Boris RS, Benhammou J, Merino M, *et al.* The impact of germline BHD mutation on histological concordance and clinical treatment of patients with bilateral renal masses and known unilateral oncocytoma. J Urol. 2011; 185:2050–5.
- Rowsell C, Fleshner N, Marrano P, et al. Papillary renal cell carcinoma within a renal oncocytoma: case report of an incidental finding of a tumour within a tumour. J Clin Pathol. 2007;60(4):426–8.
- Floyd MS Jr, Javed S, Pradeep KE, *et al.* Composite oncocytoma and papillary renal cell carcinoma of the kidney treated by partial nephrectomy: a case report. ScientificWorldJournal. 2011;11:1173–7.
- Sejben I, Szabó Z, Lukács N, *et al.* Papillary renal cell carcinoma embedded in an oncocytoma: case report of a rare combined tumour of the kidney. Can Urol Assoc J. 2013;7(7–8):E513–6.
- Vasuri F, Fellegara G. Collision renal tumors. Int J Surg Pathol. 2009;17(4): 338–9.
- Özer C, Gören MR, Egilmez T, et al. Papillary renal cell carcinoma within a renal oncocytoma: case report of very rare coexistence. Can Urol Assoc J. 2014;8(11–12):E928–30.
- 11 Goyal R, Parwani AV, Gellert L, *et al.* A collision tumor of papillary renal cell carcinoma and oncocytoma: case report and literature review. Am J Clin Pathol. 2015;144(5):811–6.

Submit your next manuscript to BioMed Central and we will help you at every step:

- · We accept pre-submission inquiries
- Our selector tool helps you to find the most relevant journal
- We provide round the clock customer support
- Convenient online submission
- Thorough peer review
- Inclusion in PubMed and all major indexing services
- Maximum visibility for your research

Submit your manuscript at www.biomedcentral.com/submit

