

CASE REPORT Open Access

# Superficial epithelioma with sebaceous differentiation involving the eyelid: a case report

Sultan S Aldrees<sup>1,2\*</sup>, Pablo Zoroquiain<sup>1</sup>, Patrick T Logan<sup>1</sup>, Mohammed F Qutub<sup>1</sup>, Natalia Vila<sup>1</sup>, Vasco Bravo-Filho<sup>1</sup>, Conrad C Kavalec<sup>3</sup> and Miguel N Burnier Jr<sup>1</sup>

#### Abstract

**Introduction:** Superficial epithelioma with sebaceous differentiation is a rare benign epithelial neoplasm. It usually involves the head, neck or the back of a middle-age person. To the best of our knowledge, two ocular cases have been reported in the literature.

**Case presentation:** A 46-year-old man of Italian descent, with a known history of testicular seminoma treated by orchiectomy with chemotherapy and radiotherapy, presented with a tan-colored lesion measuring 4mm in diameter in his right upper lid that had been growing over 10 months. It was clinically diagnosed as papilloma. An excisional biopsy was done. On histological examination, the lesion was a well-circumscribed and sharply demarcated epithelial tumor attached to the overlying epidermis and characterized by plate-like proliferation of basaloid to squamous cells with clusters of mature sebaceous cells and foci of ductal differentiation. After a follow-up period of 5 months, no recurrence of the lesion has been documented.

**Conclusions:** Superficial epithelioma with sebaceous differentiation is part of the differential diagnoses of eyelid lesions. Arguments in the literature about the correct nomenclature of superficial epithelioma with sebaceous differentiation have resulted in under-diagnosed cases. The benign histological features and the lack of recurrence support its benign nature. Although no clear association has linked superficial epithelioma with sebaceous differentiation with Muir–Torre syndrome, further clinical correlation and close follow up for patients are recommended.

Keywords: Eyelid, Muir-Torre syndrome, Superficial epithelioma with sebaceous differentiation

#### Introduction

In 1980, superficial epithelioma with sebaceous differentiation (SESD) was first described by Rothko *et al.* as a distinct, rare and benign neoplasm that falls into the larger group of basaloid tumors showing sebaceous differentiation [1]. In their study, SESD affected multiple body areas of a 48-year-old man. The characteristic histological features of these lesions included superficial plate-like proliferation of basaloid cells in the upper dermis with well-defined borders and broad attachments to the overlying epidermis. Keratin-filled

cysts and sebocytes of varying maturity in the form of clusters, lobules or single cells are present in some lesions [1-3]. Pigmentation of basal keratinocytes and a host response of superficial infiltrates of lymphocytes was mentioned by subsequent case reports and case series, in addition to the previously described histopathological features [3].

### **Case presentation**

A 46-year-old man of Italian descent, with a known history of testicular seminoma that was treated surgically with chemotherapy and radiotherapy, presented to the clinic with a tan-colored, painless papular lesion measuring 4mm in diameter in his right upper lid that

<sup>&</sup>lt;sup>2</sup>Department of Ophthalmology, King Saud University, Riyadh, Saudi Arabia Full list of author information is available at the end of the article



<sup>\*</sup> Correspondence: sultan.aldrees@mail.mcgill.ca

<sup>&</sup>lt;sup>1</sup>Henry C. Witelson Ocular Pathology Laboratory, McGill University, 3775 Rue University, Room 216, Montreal, Quebec, Canada

grew gradually over 10 months; it was clinically diagnosed as papilloma and an excisional biopsy was performed. He provided no family history of similar eyelid lesions. On histological examination, the lesion was a well-circumscribed and sharply demarcated epithelial tumor, characterized by keratin-filled cysts and superficial basaloid cells with a sheet-like spread in the upper dermis and broad attachments to the overlying epidermis. Aggregates of mature sebaceous cells forming clusters and lobules were arranged replacing basaloid cells in the lower part of the tumor. Furthermore, foci of ductal differentiation were seen, but no mitoses were observed. On immunohistochemical examination, DNA mismatch repair proteins MSH2 and MLH1 were positively expressed in the tumor cells (Figure 1). After a follow-up period of 5 months, no recurrence of the lesion has been documented.

#### Discussion

SESD is a rare and benign neoplasm that can affect different body areas [1-9], first described by Rothko et al. in 1980 as six cutaneous tumors affecting multiple body areas of a 48-year-old man without any systemic disease or family history [1]. Subsequent case reports and series show that it favors the head, face and trunk of middle-to-old-age individuals regardless of sex [1-10]. On clinical examination, these lesions can grow as rapidly as a few months or slowly over 1 to 3 years and may present as nonspecific papules, nodules or plaques of varying sizes, consistency and color [2,3,5]. This broad clinical presentation gives wide differential diagnoses ranging from totally benign lesions, such as sebaceous hyperplasia and seborrheic keratosis,

Table 1 Differential diagnosis of superficial epithelioma with sebaceous differentiation

No. Differential diagnoses						
1	Seborrheic keratosis with sebaceous differentiation					
2	Sebaceous hyperplasia					
3	Sebaceous adenoma					
4	Tumors of the follicular infundibulum with sebaceous differentiation					
5	Sebaceous carcinoma					
6	Basal cell carcinoma with sebaceous differentiation					

to highly malignant lesions, such as sebaceous carcinoma and basal cell carcinoma [3]. The histopathological features of the lesion also give rise to wide differential diagnoses, mainly that of sebaceous differentiation including, but not limited to, seborrheic keratosis with sebaceous differentiation (SKSD), sebaceous hyperplasia, sebaceous adenoma, sebaceous, sebaceous carcinoma and basal cell carcinoma with sebaceous differentiation (Table 1) [2]. SESD can be very difficult to distinguish from SKSD histopathologically. However, the presence of squamous like cells arranged in whorls (squamous eddies) that are occasionally found around wide infundibular spaces filled with corneocytes (pseudohorn cysts) is more common in SKSD [3,4,11]. Basal cell carcinoma with sebaceous differentiation usually presents with an aggressive behavior and tend to arrange in a lobular pattern rather than the plate-like configuration in SESD [4]. To the best of our knowledge, ocular involvement of SESD has been reported twice in the literature as eyelid lesions in two patients (Table 2) [2,5].

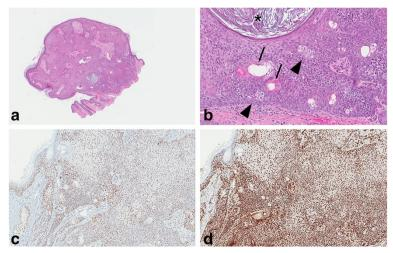

**Figure 1 Histopathological images of superficial epithelioma with sebaceous differentiation. a)** Hematoxylin and eosin stain at low power showing the plate-like proliferation of basaloid cells. **b)** High power showing sebaceous differentiation (arrowheads), keratin-filled cyst (asterisk) and ductal differentiation (arrows). Positive staining of MLH1 (c) and MSH2 (d) proteins.

Table 2 Ocular cases of superficial epithelioma with sebaceous differentiation

Authors	Year	Age	Sex	Location	Clinical description	Recurrence
Friedman et al. [5]	1987	57	М	Eyelid	4mm pearly papule	No recurrence with 8-months f/u
Kato and Ueno [2]	1992	38	F	Right upper lid	6mm yellow plaque	No recurrence with 6-months f/u
Our report	2014	46	Μ	Right upper lid	4mm tan-colored papule	No recurrence with 5-months f/u

Abbreviations: F Female, f/u Follow up, M Male.

Currently, the literature is full of different terms describing tumors with foci of sebaceous differentiation. The difficulty in diagnosing these lesions has led to the use of inappropriate terms and, as a consequence, cases of SESD are underdiagnosed cases. Reticulated acanthoma with sebaceous differentiation, SKSD, acanthomatous superficial sebaceous hamartoma, sebocrine adenoma, sebomatricoma and poroma with sebaceous differentiation are all names for SESD in the literature. Despite the different nomenclature, the unifying architecture of different cases of SESD, specifically the broad plate-like outgrowth, favors SESD as the correct description [3,10,12]. In addition, different immunohistochemical studies can differentiate this tumor from others [2,3,10].

Different reports show a lack of association between SESD and Muir–Torre syndrome (MTS) [1-3,5,12,13]. Although our patient had orchiectomy for a testicular seminoma, the expression of mismatch repair proteins MLH1 and MSH2 was positive, which excludes any microsatellite instability and supports the lack of an association with MTS.

The histogenesis of the tumor is not yet known. Friedman *et al.* [5] speculated that it originates from the pilosebaceous unit. This speculation is supported by Kawachi *et al.* [10] and their immunohistochemical studies, in which they discovered its differentiation toward the sebofollicular epithelium. On the basis of the immaturity of the sebaceous cells in the lesion and the negative staining for epithelial membrane antigen and carbonic anhydrase-2, Kato and Ueno [2] suspected the epidermal pluripotential cells as the origin of SESD and not the pilosebaceous unit.

#### **Conclusions**

SESD is part of the differential diagnoses of eyelid lesions. The difficulty in diagnosing SESD and the arguments in the literature about classifying SESD as a separate entity or as part of other lesions with sebaceous differentiation has resulted in underdiagnosed or mistermed cases. The benign histological features and the lack of recurrence support its benign nature. Although no clear association has linked SESD with MTS, further clinical correlation and close follow up for patients are recommended.

#### Consent

Written informed consent was obtained from the patient for publication of this case report and any accompanying images. A copy of the written consent is available for review by the Editor-in-Chief of this journal.

#### **Abbreviations**

MTS: Muir–Torre Syndrome; SESD: Superficial epithelioma with sebaceous differentiation; SKSD: Seborrheic keratosis with sebaceous differentiation.

#### Competing interests

The authors declare that they have no competing interests

#### Authors' contributions

PZ, MQ, NV and MNBJr were the pathologists that performed the histopathological evaluation. CK was the ophthalmologist from the Oculoplastics department and was the attending physician responsible for providing all the clinical information. All authors participated in the design of the manuscript. SA, PL and VBF helped to draft the manuscript while SA, PZ, PL and MNBJr made the final revisions to the paper. All authors read and approved the final manuscript.

#### Acknowledgments

We acknowledge the cooperation of our patient. We also acknowledge the help of the Ophthalmology department at McGill University for providing access to the patient's clinical information. None of the authors were funded for this particular case presentation.

#### Author details

<sup>1</sup>Henry C. Witelson Ocular Pathology Laboratory, McGill University, 3775 Rue University, Room 216, Montreal, Quebec, Canada. <sup>2</sup>Department of Ophthalmology, King Saud University, Riyadh, Saudi Arabia. <sup>3</sup>Department of Ophthalmology, McGill University, Montreal, Canada.

Received: 21 August 2014 Accepted: 1 December 2014 Published: 29 December 2014

#### References

- Rothko K, Farmer ER, Zeligman I: Superficial epithelioma with sebaceous differentiation. Arch Dermatol 1980, 116(3):329–331.
- 2. Kato N, Ueno H: Superficial epithelioma with sebaceous differentiation. *J Dermatol* 1992, 19(3):190–194.
- Leboeuf NR, Mahalingam M: Acanthomatous superficial sebaceous hamartoma? A study of six cases with clarification of the nomenclature. J Cutan Pathol 2007, 34(11):865–870.
- 4. Akasaka T, Imamura Y, Tomichi N, Kon S: A case of superficial epithelioma with sebaceous differentiation. *J Dermatol* 1994, 21(4):264–267.
- Friedman KJ, Boudreau S, Farmer ER: Superficial epithelioma with sebaceous differentiation. J Cutan Pathol 1987, 14(4):193–197.
- Lee MJ, Kim YC, Lew W: A case of superficial epithelioma with sebaceous differentiation. Yonsei Med J 2003, 44(2):347–350.
- Sachez Yus E, Requena L, Simon P, del Rio E: Sebomatricoma: a unifying term that encompasses all benign neoplasms with sebaceous differentiation. Am J Dermatopathol 1995, 17(3):213–221.
- Sanchez Yus E, Requena L, Simon P, Sanchez M: Complex adnexal tumor
  of the primary epithelial germ with distinct patterns of superficial
  epithelioma with sebaceous differentiation, immature trichoepithelioma,
  and apocrine adenocarcinoma. Am J Dermatopathol 1992, 14(3):245–252.

- Vaughan TK, Sau P: Superficial epithelioma with sebaceous differentiation. J Am Acad Dermatol 1990, 23(4 Pt 1):760–762.
- Kawachi Y, Fujisawa Y, Furuta J, Nakamura Y, Ishii Y, Otsuka F: Superficial epithelioma with sebaceous differentiation: immunohistochemical study of keratinocyte differentiation markers. Eur J Dermatol: EJD 2011, 21(6):1016–1017.
- Requena L, Kuztner H, Farina MC: Pigmented and nested sebomatricoma or seborrheic keratosis with sebaceous differentiation? Am J Dermatopathol 1998, 20(4):383–388.
- Haake DL, Minni JP, Nowak M, Abenoza P, Nousari CH: Reticulated acanthoma with sebaceous differentiation. Lack of association with Muir-Torre syndrome. Am J Dermatopathol 2009, 31(4):391–392.
- Shalin SC, Lyle S, Calonje E, Lazar AJ: Sebaceous neoplasia and the Muir-Torre syndrome: important connections with clinical implications. *Histopathology* 2010, 56(1):133–147.

#### doi:10.1186/1752-1947-8-466

Cite this article as: Aldrees *et al.*: Superficial epithelioma with sebaceous differentiation involving the eyelid: a case report. *Journal of Medical Case Reports* 2014 **8**:466.

## Submit your next manuscript to BioMed Central and take full advantage of:

- Convenient online submission
- Thorough peer review
- No space constraints or color figure charges
- Immediate publication on acceptance
- Inclusion in PubMed, CAS, Scopus and Google Scholar
- Research which is freely available for redistribution

Submit your manuscript at www.biomedcentral.com/submit

