## CASE REPORT



**Open Access** 

# A case of eosinophilic esophagitis discovered with positron emission tomography imaging: a case report

Bryce D Haslem<sup>1</sup>, Megan I Samuelson<sup>2</sup> and Ron Schey<sup>1\*</sup>

## Abstract

**Introduction:** Eosinophilic esophagitis was first reported in 1978, and since then it has been increasingly recognized as one of the major etiologies for dysphagia, food impaction, and food regurgitation. To the best of our knowledge, no case of eosinophilic esophagitis (excluding esophageal eosinophilia not responsive to proton pump inhibitor treatment) has previously been demonstrated on the basis of positron emission tomography imaging.

**Case presentation:** A 68-year-old Caucasian man presented with dysphagia to solids with recurrent regurgitation and weight loss of 7lb within the preceding 2 months. The patient attributed these symptoms to radiation therapy he had received 1 year earlier for squamous cell cancer of the lung. The patient underwent routine follow-up positron emission tomography imaging, which showed a hypermetabolic lesion in the posterior mediastinum and was increased at the level of the midesophagus.

**Conclusion:** To the best of our knowledge, this is the first reported case of eosinophilic esophagitis demonstrated by positron emission tomography imaging and confirmed with endoscopic evaluation and biopsies both after positron emission tomography imaging and a trial of proton pump inhibitor therapy. This could have an impact on the diagnostic evaluation of esophageal eosinophilic inflammation as well as eosinophilic infiltration of other gastrointestinal organs.

## Introduction

Eosinophilic esophagitis (EoE) was first reported by Landres *et al.* in 1978, and since then it has been increasingly recognized as one of the major etiologies for dysphagia, food impaction, and food regurgitation [1]. Its prevalence is estimated to be 0.4% in an asymptomatic adult population [2]. Among patients undergoing outpatient upper endoscopy for any indication, the prevalence of EoE varies between 5% to 16% and is highest in patients with dysphagia [3]. The proposed diagnostic criteria for EoE includes more than 15 eosinophils per high-power field (HPF) in the esophageal epithelium. Although the true pathophysiology of EoE remains unknown, the literature has attributed the main etiology of EoE to allergic and genetic causes [4].

<sup>1</sup>Department of Medicine, Division of Gastroenterology & Hepatology, Univeristy of Iowa, 200 Hawkins Drive, Iowa City, IA 52242, USA Full list of author information is available at the end of the article

## **Case presentation**

A 68-year-old Caucasian man with a history of squamous cell cancer of the lung in 2011 and a remote history of T4aN2cM0 squamous cell carcinoma of the right oropharynx was referred to our institution because of progressive dysphagia to solids with recurrent regurgitation and loss of 7lb within the previous 2 months. The patient attributed the symptoms to radiation therapy he had received following chemotherapy in late 2011. The patient had done well for more than 1 year and had been followed by primary care and oncology clinicians. Given the worry for malignancy as a cause of his dysphagia, he underwent follow-up positron emission tomographycomputed tomography (PET-CT) imaging. This showed a hypermetabolic lesion (standardized uptake value 7.6) in the posterior mediastinum increased in the level of midesophagus, as shown in both the axial and sagittal positions (Figures 1 and 2). His physical examination did not reveal any oral thrush or palpable lymphadenopathy. He had no history of allergic disease or atopy. An



© 2013 Haslem et al.; licensee BioMed Central Ltd. This is an Open Access article distributed under the terms of the Creative Commons Attribution License (http://creativecommons.org/licenses/by/2.0), which permits unrestricted use, distribution, and reproduction in any medium, provided the original work is properly cited.

<sup>\*</sup> Correspondence: ron-schey@uiowa.edu

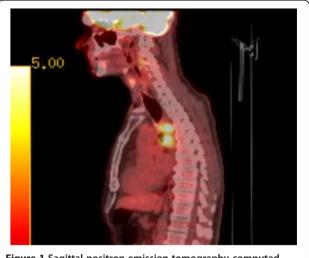

**Figure 1** Sagittal positron emission tomography-computed tomography imaging demonstrating a hypermetabolic lesion in the posterior mediastinum with increased levels in the midesophagus.

esophagogastroduodenoscopy (EGD) was performed, which revealed esophageal rings and linear furrowing in the midesophagus without evidence of acid reflux disease. Biopsies from the distal, middle, and proximal esophagus were taken, which revealed significant eosinophilia of the midesophagus with up to 80 eosinophils per HPF and associated parakeratosis consistent with EoE (Figure 3). We elected to perform empiric dilation, and the patient was treated with omeprazole 20mg bid, which led to mild improvement in symptoms but also an episode of food bolus impaction 6 weeks after initiation of treatment. An emergency EGD revealed the same findings, with biopsies showing more than 30 eosinophils per HPF. Swallowed fluticasone 440µg bid was added to the patient's treatment protocol, which led to a good response. Unfortunately, 8 weeks after treatment the patient died suddenly due to a cerebrovascular accident.

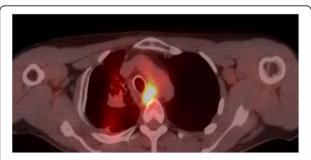

**Figure 2** Axial positron emission tomography-computed tomography image demonstrating increased uptake in the midesophagus.

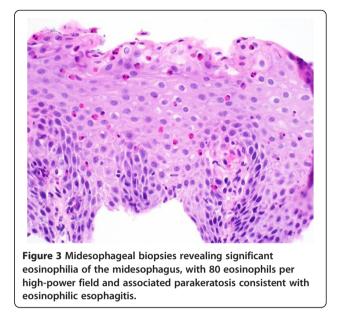

### Conclusions

Although weight loss is not a common presenting symptom of patients with EoE, we believe that, due to weight gain along with alleviation of symptoms after induction of the combined treatment, it would be reasonable to assume that this was the cause of weight loss in our patient.

To the best of our knowledge, there is only one other report of EoE demonstrated by PET imaging and confirmed with endoscopic evaluation and biopsies [5]. However, that report did not comment on proton pump inhibitor therapy (PPI) or other treatment prior to or at the time of follow-up after the PET scan. Therefore, it did not exclude PPI-responsive esophageal eosinophilia (PPI-REE).

In our patient, there was intense eosinophilia of the affected area of the midesophagus, with up to 80 eosinophils per HPF with repeat biopsies after 6wk of treatment showing more than 30 eosinophils per HPF. His history of long-term symptoms of dysphagia, which became more progressive, are typical of patients presenting with EoE. Previous reports have described CT findings of thickening of the esophagus related to EoE [6]. It is likely that other inflammatory conditions of the esophagus would show similar results and could include infectious esophagitis, reflux esophagitis, malignancy, and others. Given the cost associated with PET-CT imaging and the broad differential of positive findings, we do not suggest that this modality has a primary role in diagnosing EoE at this time. However, it can potentially provide another diagnostic modality besides upper endoscopy. It may also provide information which could distinguish between PPI-REE and EoE, which could affect treatment decisions. More studies need to be done in this area, but in our patient the PET imaging demonstrated intense

inflammation caused by eosinophilic infiltration which did not respond to PPI treatment.

### Consent

Written informed consent was obtained from the patient's spouse for publication of this case report and accompanying images. A copy of the written consent is available for review by the Editor-in-Chief of this journal.

#### **Competing interests**

The authors declare that they have no competing interests.

#### Authors' contributions

BH collected data and was a major contributor in writing the case report. MS was the pathology consult and provided critical revision of the case report. RS collected and interpreted the findings, was the endoscopist and investigator, obtained informed consent, and was a major contributor in writing the case report. All authors read and approved the final case report.

#### Acknowledgments

We are grateful to our patient's spouse, who agreed to the publication of this case report and provided all information needed.

#### Author details

<sup>1</sup>Department of Medicine, Division of Gastroenterology & Hepatology, Univeristy of Iowa, 200 Hawkins Drive, Iowa City, IA 52242, USA. <sup>2</sup>Department of Pathology, University of Iowa Hospitals and Clinics, 200 Hawkins Drive, Iowa City, IA 52242, USA.

#### Received: 12 March 2013 Accepted: 31 May 2013 Published: 15 July 2013

#### References

- 1. Landres RT, Kuster GG, Strum WB: Eosinophilic esophagitis in a patient with vigorous achalasia. *Gastroenterology* 1978, **74**:1298–1301.
- Straumann A, Simon HU: Eosinophilic esophagitis: escalating epidemiology? J Allergy Clin Immunol 2005, 115:418–419.
- Veerappan GR, Perry JL, Duncan TJ, Baker TP, Maydonovitch C, Lake JM, Wong RK, Osgard EM: Prevalence of eosinophilic esophagitis in an adult population undergoing upper endoscopy: a prospective study. *Clin Gastroenterol Hepatol* 2009, 7:420–426. 426.e1–e2.
- Blanchard C, Wang N, Rothenberg ME: Eosinophilic esophagitis: pathogenesis, genetics, and therapy. J Allergy Clin Immunol 2006, 118:1054–1059.
- Dong A, Wang Y, Zuo C: FDG PET/CT in eosinophilic esophagitis. Clin Nucl Med 2013, 38:e118–e124.
- Horiki N, Maruyama M, Fujita Y, Yonekura T: [A case of idiopathic eosinophilic esophagitis with CT findings showing marked thickening of the esophageal wall] [in Japanese]. Nihon Shokakibyo Gakkai Zasshi 1998, 95:769–776.

#### doi:10.1186/1752-1947-7-187

**Cite this article as:** Haslem *et al.*: A case of eosinophilic esophagitis discovered with positron emission tomography imaging: a case report. *Journal of Medical Case Reports* 2013 **7**:187.

## Submit your next manuscript to BioMed Central and take full advantage of:

**BioMed** Central

- Convenient online submission
- Thorough peer review
- No space constraints or color figure charges
- Immediate publication on acceptance
- Inclusion in PubMed, CAS, Scopus and Google Scholar
- Research which is freely available for redistribution

Submit your manuscript at www.biomedcentral.com/submit