

CASE REPORT

Open Access

Bilobular calcifying fibrous pseudotumor in soleus muscle: a case report

Naohiro Shinohara¹, Satoshi Nagano¹, Masahiro Yokouchi¹, Yoshiya Arishima¹, Kazuhiro Tabata², Michiyo Higashi², Shinichi Kitajima³, Suguru Yonezawa² and Setsuro Komiya^{1*}

Abstract

Introduction: Calcifying fibrous pseudotumor is a rare benign soft-tissue lesion composed of fibrous tissue with abundant hyalinized collagen and dystrophic and often psammomatous calcifications. The cause of the disease is unclear but, usually, complete resection of the well-circumscribed tumor is sufficient to avoid recurrence of the disease. Here, we report an unusual case of this rare tumor that presented as two lobulated lesions in the calf muscle.

Case presentation: The patient was a 17-year-old Japanese girl who noted a hard mass in her left calf. Magnetic resonance imaging revealed two well-demarcated lobular masses in the soleus muscle, and the tumor was significantly enhanced by contrast medium. Preoperative differential diagnoses included soft-part tumors composed of fibrous tissue. However, making a definite diagnosis was impossible because a lobulated shape is rare for fibrous tumors. Biopsy demonstrated that the mass was a benign tumor composed of collagen-rich, hyalinized fibrosclerotic tissue. We performed marginal resection of the two nodules, including the fibrous tissue that connected them. Immunohistochemistry was positive for factor XIIIa and negative for anaplastic lymphoma kinase-1. These findings were helpful to distinguish calcifying fibrous pseudotumor from inflammatory myofibroblastic tumor. There was no sign of recurrence at 30 months after surgery.

Conclusion: To the best of our knowledge, this is the first case of bilobular calcifying fibrous pseudotumor that developed in an extremity. As described in the previous literature, simple excision was sufficient for the treatment of calcifying fibrous pseudotumor with two lobules.

Introduction

Calcifying fibrous pseudotumor (CFPT) is a rare, benign lesion that was first reported by Rosenthal and Abdul-Karim as "childhood fibrous tumor with psammoma bodies" [1]. Fetsch *et al.* summarized 10 cases and designated the tumor as CFPT in 1993 [2]. Calcifying fibrous pseudotumor mainly occurs in deep soft tissues of children and adolescents[3,4]. Histologically, CFPT is composed of fibrous tissue with diffuse calcification and infiltrating inflammatory cells. Owing to the rarity of the disease, differential diagnosis of CFPT includes a list of diseases [5]. Here, we report the case of a girl with two neighboring lesions in her calf, which were diagnosed as CFPT by biopsy. Immunohistochemistry was performed to

* Correspondence: skomiya@m3.kufm.kagoshima-u.ac.jp ¹Department of Orthopaedic Surgery, Graduate School of Medical and Dental Sciences, Kagoshima University, Kagoshima, Japan Full list of author information is available at the end of the article differentiate between histologically similar diseases. To the best of our knowledge, this is the first case of bilobular CFPT that developed in an extremity.

Case presentation

A 17-year-old Japanese girl noted a painless mass in her left calf. Seven months later, because the mass gradually increased in size, she visited our department. Our patient had no history of major traumatic injury. There was no family history or relevant medical history. Physical examination revealed a 3 cm \times 3 cm hard, mobile, tender mass in her soleus muscle. No Tinel-like sign was elicited. Blood examination, including inflammatory response, was negative.

Plain radiographs did not reveal any abnormal shadow. Magnetic resonance imaging (MRI) revealed two welldemarcated lobular masses in her soleus muscle (Figure 1). T1-weighted images showed a mixture of areas of signal



© 2011 Shinohara et al; licensee BioMed Central Ltd. This is an Open Access article distributed under the terms of the Creative Commons Attribution License (http://creativecommons.org/licenses/by/2.0), which permits unrestricted use, distribution, and reproduction in any medium, provided the original work is properly cited.

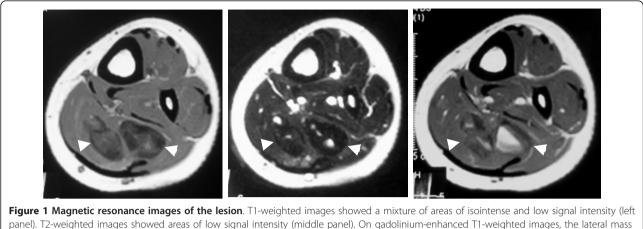

showed significant enhancement (right panel).

intensity equal to that of the surrounding muscles and areas of low signal intensity. T2-weighted images showed areas of low signal intensity, suggestive of a tumor containing fibrous tissue. On gadolinium-enhanced T1-weighted images, the lateral mass showed significant enhancement, whereas the medial mass presented irregular focal areas of enhancement. Preoperative differential diagnoses included solitary fibrous tumor and inflammatory myofibroblastic tumor (IMT). Since MRI showed contrast enhancement, a malignant tumor such as fibrosarcoma or synovial sarcoma could not be completely excluded. Two months after the initial visit to our department, an open biopsy was performed, and a sample of yellowish-white, solid, fibrous tissue was obtained. Microscopically, the sample was composed of collagen-rich, hyalinized fibrosclerotic tissue and infiltrated inflammatory cells. Calcifying fibrous pseudotumor was the most likely pathological diagnosis. There was no evidence of malignancy.

Because the tumor was considered benign, simple excision of the mass was performed two months after the biopsy. At the time of excision, two masses were found in her soleus muscle. There was no feeding vessel and no hemorrhage originated from the tumor. On gross examination, the lesions were found to be solid, lobular, wellcircumscribed, non-encapsulated, and gray-white masses (Figure 2A). The two lesions were connected by fibrous tissue. The cut surface was gray-white and homogenous (Figure 2B).

Microscopically, the lesion was composed of hyalinized collagen fibers with fibroblasts. Psammomatous calcifications and infiltration of inflammatory cells were observed (Figure 2C and 2D). Immunostaining was positive for factor XIIIa and CD34, rarely positive for Ki-67, and negative for anaplastic lymphoma kinase (ALK).

Our patient was discharged without having experienced any postoperative complications. She could walk without

any pain or functional disability. At 30 months after surgery, there was no evidence of recurrence.

Discussion

Calcifying fibrous pseudotumor is a rare, benign, tumorlike lesion characterized histologically by fibrotic proliferation, infiltration of inflammatory cells, and dystrophic and/or psammomatous calcifications [2,5]. The lesion has been found in a wide range of anatomic sites, including the extremities, trunk, neck, mesenterium, mediastinum and paratesticular area [2,4]. Previous case reports showed that multiple CFPT may also develop in the pleura or abdominal cavity [6-9]. To the best of our knowledge, this is the first case of bilobular CFPT that developed in an extremity. Because of the rarity of CFPT and unusual presentation of the present case, we did not consider CFPT as the most suspected diagnosis. Radiologic differential diagnosis of CFPT includes fibromatosis, IMT, fibrosarcoma or low-grade fibromyxoid sarcoma. Our case showed two neighboring fibrous nodules on MRI, which made a definitive preoperative diagnosis difficult. The biopsy specimen revealed no evidence of malignancy and CFPT was the most likely diagnosis. Although there was no literature reporting the surgical treatment of bilobular CFPT, we performed marginal resection, including the connecting tissues. The main differential diagnosis to CFPT is IMT, which has a tendency of local recurrence [5,10]. A review of the literature also suggested that simple excision with a margin of normal tissue is sufficient for CFPT [5], whereas some reports suggested wide margins for IMT. Recurrence of CFPT has been noted in only four patients; however, the authors speculated that incomplete excision had occurred in those cases [11]. Our case presented two nodules connected with each other, which may reflect an inflammatory origin of the tumor.

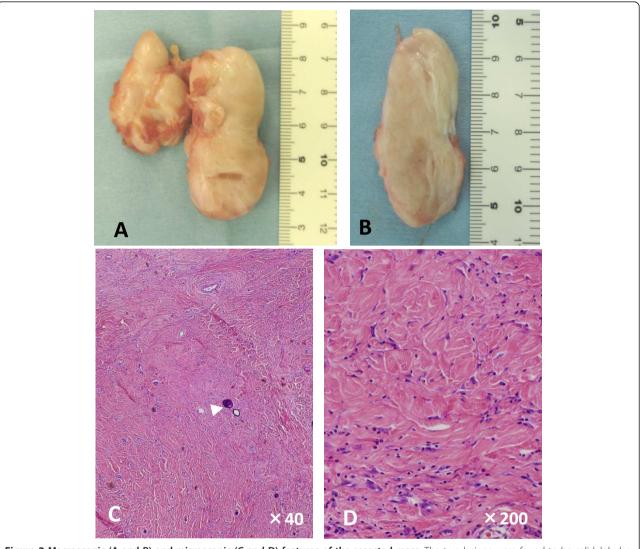

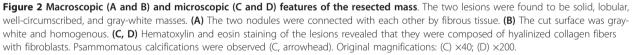

In spite of the unusual presentation of the tumor, there was no evidence of recurrence at two and a half years after surgery. Therefore, we consider that complete resection, including the connective tissue between the nodules, is sufficient for the treatment of bilobular CFPT.

Pathological differentiation of CFPT from IMT is sometimes problematic because spindle cells, inflammatory cell infiltration and calcification are common in both entities. Some literature has proposed that CFPT is a sclerosing end-stage of IMT [10]. Immunohistological staining is helpful to distinguish the two diseases. Sigel *et al.* noted that ALK positivity is often observed in IMT but absent in CFPT [12]. Chromosomal translocations have been reported to lead to the activation of ALK in IMTs, particularly in those arising in young patients [13]. Recently, Agaimy *et al.* reported a molecular study of seven cases of gastric CFPT and addressed the issue of immunoglobulin G4 and the lacking recurrence in contrast to soft tissue counterparts [14]. Factor XIIIa, a protransglutaminase synthesized in the liver, functions in the coagulation pathway via stabilization of clot formation. Hill *et al.* showed diffuse staining for factor XIIIa in CFPT, in contrast to focal staining in IMT [15]. They also described strong reactivity of CFPT to factor XIIIa and suggested that this tumor may be considered "fibrohistiocytic" in origin. In our case, staining for factor XIIIa was diffusely positive, suggestive of CFPT rather than IMT.

Conclusion

In conclusion, we report the first case of bilobular CFPT in an extremity. Immunostaining for ALK and factor XIIIa was useful to differentiate between CFPT and IMT. Bilobular CFPT can be successfully treated by marginal resection.

Consent

Written informed consent was obtained from the patient's parents for publication of this case report and any accompanying images. A copy of the written consent is available for review by the Editor-in-Chief of this journal.

Acknowledgements

This research was supported by a Grant-in-Aid for Scientific Research from the Ministry of Education, Culture, Sport, Science, and Technology (21591920, SN).

Author details

¹Department of Orthopaedic Surgery, Graduate School of Medical and Dental Sciences, Kagoshima University, Kagoshima, Japan. ²Department of Human Pathology, Graduate School of Medical and Dental Sciences, Kagoshima University, Kagoshima, Japan. ³Division of Surgical Pathology, Kagoshima University Hospital, Kagoshima, Japan.

Authors' contributions

NS and SN performed the assessment and treatment of the patient and wrote the manuscript. MY and YA participated in the treatment of the patient, including surgery. KT, MH, SKi, and SY carried out the histological study. SKo designed the study and drafted the manuscript. All authors read and approved the final manuscript.

Competing interests

The authors declare that they have no competing interests.

Received: 27 April 2011 Accepted: 28 September 2011 Published: 28 September 2011

References

- Rosenthal NS, Abdul-Karim FW: Childhood fibrous tumor with psammoma bodies. Clinicopathologic features in two cases. Arch Pathol Lab Med 1988. 112:798-800.
- Fetsch JF, Montgomery EA, Meis JM: Calcifying fibrous pseudotumor. Am J Surg Pathol 1993, 17:502-508.
- Fukunaga M, Kikuchi Y, Endo Y, Ushigome S: Calcifying fibrous pseudotumor. Pathol Int 1997, 47:60-63.
- Orui H, Yamakawa M, Ishikawa A, Ogino T: Calcifying fibrous pseudotumor. A case report. J Bone Joint Surg Am 1998, 80:555-560.
- Nascimento AF, Ruiz R, Hornick JL, Fletcher CD: Calcifying fibrous 'pseudotumor': clinicopathologic study of 15 cases and analysis of its relationship to inflammatory myofibroblastic tumor. Int J Surg Pathol 2002, 10:189-196.
- Chen KT: Familial peritoneal multifocal calcifying fibrous tumor. Am J Clin Pathol 2003, 119:811-815.
- 7. Shibata K, Yuki D, Sakata K: Multiple calcifying fibrous pseudotumors disseminated in the pleura. Ann Thorac Surg 2008, 85:e3-5.
- Suh JH, Shin OR, Kim YH: Multiple calcifying fibrous pseudotumor of the pleura. J Thorac Oncol 2008, 3:1356-1358.
- 9. Emanuel P, Qin L, Harpaz N: Calcifying fibrous tumor of small intestine. Ann Diagn Pathol 2008, 12:138-141.
- Van Dorpe J, Ectors N, Geboes K, D'Hoore A, Sciot R: Is calcifying fibrous pseudotumor a late sclerosing stage of inflammatory myofibroblastic tumor? Am J Surg Pathol 1999, 23:329-335.

- 11. Maeda A, Kawabata K, Kusuzaki K: Rapid recurrence of calcifying fibrous pseudotumor (a case report). *Anticancer Res* 2002, 22:1795-1797.
- Sigel JE, Smith TA, Reith JD, Goldblum JR: Immunohistochemical analysis of anaplastic lymphoma kinase expression in deep soft tissue calcifying fibrous pseudotumor: evidence of a late sclerosing stage of inflammatory myofibroblastic tumor? *Ann Diagn Pathol* 2001, 5:10-14.
- Gleason BC, Hornick JL: Inflammatory myofibroblastic tumours: where are we now? J Clin Pathol 2008, 61:428-437.
- Agaimy A, Bihl MP, Tornillo L, Wunsch PH, Hartmann A, Michal M: Calcifying fibrous tumor of the stomach: clinicopathologic and molecular study of seven cases with literature review and reappraisal of histogenesis. Am J Surg Pathol 2010, 34:271-278.
- Hill KA, Gonzalez-Crussi F, Chou PM: Calcifying fibrous pseudotumor versus inflammatory myofibroblastic tumor: a histological and immunohistochemical comparison. *Mod Pathol* 2001, 14:784-790.

doi:10.1186/1752-1947-5-487

Cite this article as: Shinohara *et al.*: Bilobular calcifying fibrous pseudotumor in soleus muscle: a case report. *Journal of Medical Case Reports* 2011 5:487.

Submit your next manuscript to BioMed Central and take full advantage of:

- Convenient online submission
- Thorough peer review
- No space constraints or color figure charges
- Immediate publication on acceptance
- Inclusion in PubMed, CAS, Scopus and Google Scholar
- Research which is freely available for redistribution

Submit your manuscript at www.biomedcentral.com/submit

BioMed Central