



Case report

# Laparoscopic-assisted resection of a giant colonic diverticulum: a case report

Jacqueline E Collin<sup>1</sup>\*, Gurprit SS Atwal<sup>2</sup>, William K Dunn<sup>3</sup> and Austin G Acheson<sup>1</sup>

Address: <sup>1</sup>Department of Colorectal Surgery, Queens Medical Centre, Nottingham Universities NHS Trust, Nottingham NG7 2UH, UK, <sup>2</sup>Department of Histopathology, Queens Medical Centre, Nottingham Universities NHS Trust, Nottingham NG7 2UH, UK and <sup>3</sup>Department of Radiology, Queens Medical Centre, Nottingham Universities NHS Trust, Nottingham NG7 2UH, UK

Email: JEC\* - Jacquelinecollin@yahoo.co.uk; GSSA - suniatwal@doctors.net.uk; WKD - Keith.Dunn@nuh.nhs.uk; AGA - Austin.Acheson@nottingham.ac.uk

Published: 28 May 2009

Received: 8 February 2008

Journal of Medical Case Reports 2009, 3:7075 doi: 10.1186/1752-1947-3-7075 Accepted: 23 January 2009

This article is available from: http://jmedicalcasereports.com/jmedicalcasereports/article/view/7075

© 2009 Collin et al; licensee Cases Network Ltd.

This is an Open Access article distributed under the terms of the Creative Commons Attribution License (http://creativecommons.org/licenses/by/3.0), which permits unrestricted use, distribution, and reproduction in any medium, provided the original work is properly cited.

## **Abstract**

Introduction: Diverticular disease of the colon is a common benign condition. The majority of patients with diverticular disease are asymptomatic and are managed non-operatively, however complications such as perforation, bleeding, fistulation and stricture formation can necessitate surgical intervention. A giant colonic diverticulum is defined as a diverticulum larger than 4cm in diameter. Despite the increasing incidence of colonic diverticular disease, giant colonic diverticula remain a rare clinical entity.

Case presentation: This is the first reported case of laparoscopic-assisted resection of a giant colonic diverticulum. We discuss the symptoms and signs of this rare complication of diverticular disease and suggest investigations and management. Reflecting on this case and those reported in the literature to date, we highlight potential diagnostic difficulties and consider the differential diagnosis of intra-abdominal gas-filled cysts.

Conclusion: The presence of a giant colonic diverticulum carries substantial risk of complications. Diagnosis is based on history and examination supported by abdominal X-ray and computed tomography findings. In view of the chronic course of symptoms and potential for complications, elective surgical removal is recommended. Colonic resection is the treatment of choice for this condition and, where possible, should be performed laparoscopically.

## Introduction

Diverticular disease of the colon is a common benign condition that occurs in excess of 60% in those aged over 70 years [1,2]. It is generally a disease of the western world and the incidence appears to be increasing [3,4]. The majority of patients with diverticular disease have involvement of the sigmoid colon. These patients are frequently asymptomatic, when the condition is known as

<sup>\*</sup> Corresponding author

diverticulosis, and the diagnosis is made incidentally. Diverticular disease refers to symptomatic diverticula; patients commonly present with bloating, abdominal pain, flatus and rectal bleeding. Inflammation of diverticula, known as diverticulitis, classically causes left-sided abdominal pain, change in bowel habit with passage of mucous or fresh blood, and systemic upset.

About 5% of patients who have symptomatic diverticula experience complications such as perforation, bleeding, fistulation and stricture formation which can necessitate surgical intervention.

A giant colonic diverticulum (GCD) is defined as a diverticulum larger than 4cm in diameter [4]. Some as large as 40cm have been reported in the literature [5]. The mean age of presentation of GCD mirrors that of diverticular disease with the majority presenting after the sixth decade [1,4].

The presentation of GCD is variable, ranging from the asymptomatic patient (4%) to a host of non-specific gastrointestinal (GI) symptoms with only 10% of patients presenting with an abdominal mass [4]. GCD carries a substantial risk of complications and elective surgical removal is recommended [6].

Despite the increasing incidence of colonic diverticular disease, GCD remains a rare clinical entity [7]. We report a case of a 53-year-old man who underwent a laparoscopic-assisted sigmoid colectomy for treatment of a symptomatic giant diverticulum. This is the first reported case of laparoscopic-assisted resection of a GCD.

#### Case presentation

A 53-year-old white Italian man initially presented to gastroenterologists with a 5-week history of dyspepsia, epigastric pain and a palpable mass in the left hypochrondrium. There was no history of anorexia, dysphagia, weight loss, change in bowel habit or gastrointestinal blood loss. His past medical history included early Alzheimer's disease and discoid lupus.

Examination revealed a well circumscribed, mobile mass in the left hypochrondrium extending above the level of the ribs raising the possibility of an enlarged spleen. There was no palpable lymphadenopathy.

A blood film showed atypical myelomonocytic cells but a subsequent bone marrow aspiration was normal. All other routine blood tests were within normal limits. An abdominal ultrasound scan demonstrated a normal spleen and a separate gas-filled cyst in the left hypochondrium.

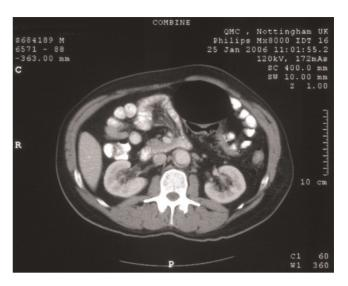

**Figure 1.** Abdominal computed tomography demonstrating a large gas-filled structure in the left upper abdomen arising from the sigmoid colon.

Over the next few weeks, the patient developed diarrhoea and lost 3kg in weight. He reported that the mass appeared to be fluctuating in size.

An abdomen computed tomography (CT) scan (Figure 1) demonstrated a large gas-filled structure measuring 11cm x 12cm, appearing to arise from the sigmoid colon, displacing the adjacent small and large bowel loops. The features were consistent with a giant sigmoid diverticulum.

He was referred to colorectal surgeons and a barium enema was performed to further assess the extent of the diverticular disease. This confirmed moderate sigmoid diverticulosis but did not demonstrate direct communication between the colon and the giant cyst (Figure 2). The diagnosis of GCD was discussed with the patient and definitive surgical management was advised. Initially, the patient was reluctant to have surgery, but over the next 6 months, he experienced two further episodes of acute abdominal pain necessitating hospital admission. Both episodes were similar in nature with pain as the predominant symptom; an abdominal X-ray (AXR) taken on admission demonstrated the gas-filled structure and in the absence of raised inflammatory markers, a normal white cell count and no fever, the diagnosis of enlarging GCD was made. Both episodes settled quickly with bowel rest and intravenous fluids. The patient then agreed to surgical intervention.

A laparoscopic-assisted sigmoid colectomy was performed 6 weeks later. Four 12mm ports were inserted and

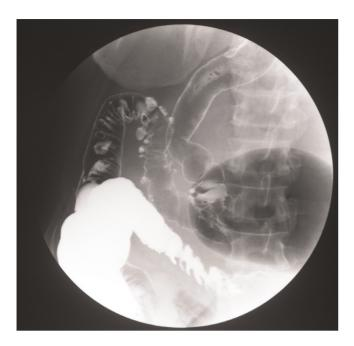

Figure 2. Barium enema: the air filled cavity did not fill with barium nor did it change in size on insufflation.

pneumoperitoneum achieved. Three of the ports were positioned along the lateral edge of the right rectus abdominus muscle and triangulated to provide optimum access to the left colon. The fourth port was in the left iliac fossa. The large cystic structure was clearly visible in the left hypochondrium at the apex of a long mobile loop of sigmoid colon on the anti-mesenteric border (Figure 3). The remaining sigmoid colon had macroscopic evidence of mild diverticulosis. The diverticulum was attached to the lateral abdominal wall adjacent to the spleen by adhesions. These adhesions were divided laparoscopically by a combination of scissor diathermy and ultracision. The sigmoid colon was then fully mobilised from lateral to medial but no attempt was made to divide the mesenteric vessels intracorporeally in view of the fact this was benign disease and the sigmoid was long and tortuous. The mobilised sigmoid colon was externalised through a 7cm incision in the left iliac fossa. A wound protector was used during extraction of the cyst and a decision was made not to decompress it before removal in order to keep possible contamination down to a minimum. The sigmoid colon was resected along with the diverticulum and a hand-sewn primary anastomosis was performed extracorporeally.

The patient made an excellent postoperative recovery and was discharged on the fourth postoperative day.

Macroscopic assessment of the segmental colonic resection confirmed the presence of diverticular disease with an associated giant cyst measuring 11cm in maximal

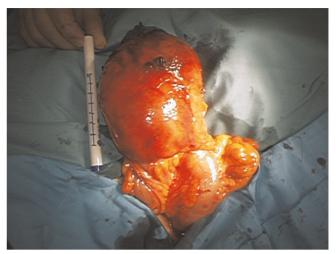

Figure 3. Externalised sigmoid colon and anti-mesenteric giant cyst.

diameter. The wall of the cyst measured 0.6 to 1cm in thickness. Microscopically, it did not contain any elements of bowel wall and instead was composed of reactive scar tissue with foreign body type giant cell reaction. The presence of plant material admixed with inflammatory debris was thought to be indicative of faecal matter and suggested a direct communication between the cyst and bowel lumen. However, this was not identified histologically. There was no evidence of dysplasia or malignancy. In accordance with the classification suggested by Steenvoorde *et al.* [4], the histological features were consistent with Type II GCD (Table 1).

#### **Discussion**

Diverticular disease of the colon is a significant cause of morbidity and mortality in the western world and its frequency increased throughout the whole of the 20<sup>th</sup> century [3,8]. Since it is a disease of the elderly, and with an ageing population, it can be expected to occupy an increasing portion of the surgical and gastroenterological workload [3,8].

GCDs are defined as those that are larger than 4cm in diameter [4,5] and with the increasing incidence of diverticular disease [3,8], it is likely that the incidence of these giant lesions will increase further. Awareness of the presenting symptoms, investigations, differential diagnosis and management is therefore important.

As in our patient, it is not unusual for these patients to undergo multiple investigations before making the correct diagnosis. Plain supine abdominal X-ray is the simplest and most readily available investigation and should be used as the first line in suspected cases. If a large air filled

Table 1. Histological classification of giant colonic diverticulum; from Steevoorde et al. [4]

Туре	Name Aetiology		Histology
1	Pseudo-diverticulum	Unidirectional ball-valve mechanism  Gas producing organism	Remnants muscularis mucosa/muscularis propria
II III	Inflammatory True diverticulum	Local perforation of mucosa with abscess cavity  Congenital	Reactive scar tissue, no bowel tissue All three layers of bowel tissue, communicating with gut lumen

structure with or without fluid levels is visualised then an abdominal CT scan would be indicated. Barium enema failed to demonstrate a communication between the giant diverticulum and the colon in approximately one-third of reported cases [1,4]. It is therefore not surprising that no communication was identified in our patient. Barium enema can be useful at providing valuable information regarding the extent of further diverticula.

The use of abdominal ultrasound has been reported to be helpful in only 25% of cases [4]. Early colonoscopy is advised in the setting of persistent or frequent acute diverticulitis to rule out concurrent pathology [9]. Our patient was admitted acutely on two occasions a few months apart, however, the symptoms and signs were not suggestive of acute diverticulitis but were felt to be in keeping with enlarging GCD therefore colonoscopy was not performed.

The role of colonoscopy in diagnosing GCD is limited. The ostium between the diverticulum and the colon is frequently too small to be detected [1,2,4] and even in cases with wide necked GCD, the ostium is not detected on sigmoidoscopy [1]. The combination of a large soft, mobile mass in an elderly patient and a lucent cystic structure related to the sigmoid colon on AXR should suggest the diagnosis of a GCD [6].

Other causes for intra-abdominal gas-filled cysts, radiologically mimicking GCD [2], along with their principal distinguishing features, are summarised in Table 2. Steenvoorde et al. suggested a histological classification of GCD based on three subtypes (Table 1). The distinction between type I and II has not always been made with both categories being discussed as one entity in many papers [5]. Theories behind the formation of GCD type I and II are speculative and not mutually exclusive. The suggested aetiology of type I is based on the premise that the communication between the GCD and the colon is small enough to preclude the escape of air from the diverticulum [1]. The two most widely accepted theories are, a unidirectional ball-valve mechanism causing gas entrapment and infection with gas producing organisms leading to progressive diverticula enlargement [5]. However, such theories do not convincingly explain the existence of type I GCD with wide necks.

Type II is postulated to form following a subserosal perforation resulting in a walled off abscess cavity that gradually enlarges to giant size [7]. Type III contains all layers of bowel wall and structurally resembles a duplication cyst [7] but is in continuity with the gut lumen and occurs in adults. Approximately 20% of GCD show no evidence of a communicating ostium between the colon and the diverticulum and it is thought that this tract may be lost due to inflammatory changes [5].

Surgical management of a GCD involves either removing the diverticulum in isolation or colectomy. Diverticulectomy is not recommended as the mouth of the diverticulum may be wide and the surrounding inflammation could increase the potential for breakdown of the colonic closure [2]. Giant diverticula appear mostly (81%) in the sigmoid colon [5] with 50% of patients having concurrent sigmoid diverticula [4], thus sigmoid colectomy with primary end-end anastomosis [7] is the preferred operation. Resection is frequently difficult due to the inflammatory diverticulum and it is often densely adherent to surrounding structures [2]. In complicated or emergency cases, the safest surgical solution may be a Hartmann's procedure [7].

The advent of laparoscopic colorectal surgery has had a significant impact on the postoperative recovery period for patients undergoing surgical resections for both benign and malignant colorectal disease. The most important advantages to the patient of laparoscopic surgery are reduction in pain, more rapid recovery of bowel function, better cosmetic results and a shorter hospital stay [5,6,10]. Our patient was fit for discharge on day four and this undoubtedly was due to the minimally invasive surgery performed. Based on our experience in this patient along with the recommendations of the Cochrane review group [10], surgical removal a GCD should be minimally invasive using laparoscopic techniques.

#### Conclusion

Giant colonic diverticulum is a rare entity that is associated with a significant complication rate. The presentation of GCD is variable ranging from the asymptomatic patient (4%) to a host of gastrointestinal symptoms including abdominal pain (68%), constipation (18%), rectal bleeding (13%), vomiting (12%), abdominal distension (11%), diarrhoea (11%) and abdominal mass (10%) [4]. Accurate

Table 2. Differential diagnosis of intra-abdominal gas-filled cysts

Condition	Age at presentation (years)	Diagnostic investigation	Distinguishing features
GCD	>60	AXR, CT	>4cm in size, air filled cyst Usually arises from the sigmoid colon Anti-mesenteric border [2] Associated diverticular disease 60% palpable abdominal mass [4–6]
Pneumatosis cystoides	30–50 [11]	СТ	Usually asymptomatic Symptoms: abdominal distension, discomfort, mucoid stools 15% primary/idiopathic 85% secondary: IBD, diverticulosis, pulmonary disease Numerous small pockets within bowel wall Affects small and large bowel [11]
Meckels diverticulum	<30	Tech <sup>99</sup> , CT	2% population, 95% asymptomatic <2cm in length PR bleeding most common presenting symptom in children Other symptoms: abdominal obstruction, inflammation, intussusception, ulceration and perforation Contain all layers of bowel wall Anti-mesenteric border, within 100cm of ileocaecal valve
Volvulus (caecal/sigmoid)	>70	AXR, Sigmoidoscopy	Associated bowel obstruction Redundant sigmoid colon, past history of chronic constipation Haustra visible on distended loop on AXR [12]
Duplication cysts	<2	CT, USS, AXR	Anywhere along GI tract, most common in ileum Can be single/multiple 50% have associated anomalies Wide range of symptoms pending location Mesenteric side, elongated in shape 90% Non-communicating with gut lumen All bowel layers [12]
Emphysematous cystitis	>40	AXR, CT, USS	Due to bacterial fermentation of urinary glucose Gas production in bladder lumen and wall Assoc with diabetes, neurogenic bladder, bladder outlet obstruction, recurrent urinary tract infections Symptoms include dysuria, frequency, pneumaturia Distended tympanic mass arising from pelvis Most commonly due to Escherichia coli
Emphysematous cholecystitis [12]	>40	AXR, CT	RUQ pain, vomiting, pyrexia +/- RUQ mass Increased risk with diabetes and gallstones Infection usually due to Clostridium perfringes More risk of gangrene and perforation than with acute cholecystitis
Intra-abdominal abscess	-	СТ	Source of intra-abdominal sepsis Swinging pyrexia Palpable mass

diagnosis, although difficult, can be achieved using a combination of clinical examination, plain AXR and CT scanning.

The presence of a GCD carries substantial risk of complications (12% to 19%) including inflammation, perforation, abscess formation, fistula formation, urinary obstruction [7], volvulus, small bowel obstruction and rarely, the development of adenocarcinoma [1,4].

In view of the chronic course of symptoms and potential for complications, elective surgical removal is recommended [6]. Colonic resection is the treatment of choice for this condition and, where possible, should be performed laparoscopically.

## **Abbreviations**

AXR, abdominal X-ray; CT, computerised tomography; GCD, giant colonic diverticulum; GI, gastrointestinal; IBD, inflammatory bowel disease; PR, per rectum; RUQ, right upper quadrant; Tech<sup>99</sup>, technetium-99; USS, ultrasound scan.

#### **Consent**

Written informed consent was obtained from the patient for publication of this case report and any accompanying images. A copy of the written consent is available for review by the Editor-in-Chief of this journal.

## **Competing interests**

The authors declare that they have no competing interests.

#### **Authors' contributions**

JEC was involved clinically with the case, researched the article, and drafted and revised the manuscript coordinating the authors' contributions. GSSA confirmed the histological diagnosis and histological classification and contributed to the overall report, reviewing and revising the manuscript. WKD confirmed the radiological diagnosis and assisted with the section on radiological differential diagnosis of gas-filled structures. AA worked with JEC in establishing both the concept and design of the report. AA critically appraised the article, guiding its progress from draft to final version. All authors read and approved the final manuscript.

#### References

- Levi DM, Levi JU, Bergau DK, Wenger J: Giant colonic diverticulum: an unusual manifestation of a common disease. Am J Gastroenterol 1993, 88:139-142.
- Oliveira NC, Welch JP: Giant diverticula of the colon: a clinical assessment. Am J Gastroenterol 1997, 92:1092-1096.
- Kang JY, Hoare J, Tinto A, Subramanian S, Ellis C, Majeed A, Melville D, Maxwell JD: Diverticular disease of the colon on the rise: a study of hospital admissions in England between 1989/1990 and 1999/2000. Aliment Pharmacol Ther 2003, 17:1189-1195.
- Steenvoorde P, Vogelaar FJ, Oskam J, Tollenaar RAEM: Giant colonic diverticula. Review of diagnostic and therapeutic options. Dig Surg 2004, 21:1-6.
- Choong CK, Frizelle FA: Giant colonic diverticulum report of four cases and review of the literature. Dis Colon Rectum 1998, 41:1178-1185.
- Fox AT, Singh G: The abdominal gas filled cyst. CME Gastroenterol Hepatol Nutr 2000, 3:66-67.
- Chaiyasate K, Yavuzer R, Mittal V: Images in surgery: giant sigmoid diverticulum. Surgery 2006, 139:276-277.
- Kang JY, Melville D, Maxwell JD: Epidemiology and management of diverticular disease of the colon. Drugs Aging 2004, 21:211-228.
- Lahat A, Yanai H, Sakhnini E, Menachem Y, Bar-Meir S: Role of colonoscopy in patients with persistent acute diverticulitis. World J Gastroenterol 2008, 14:2763-2766.
- Schwenk W, Haase O, Neudecker J, Muller JM: Short term benefits for laparoscopic colorectal resection. Cochrane Database Syst Rev 2005, 20:CD003145.
- Galanduik S, Fazio VW: Pneumatosis cystoides intestinalis: a review of the literature. Dis Colon Rectum 1986, 29:358-363.
- Foster DR, Ross B: Giant sigmoid diverticulum: clinical and radiological features. Gut 1977, 18:1051-1053.

## Do you have a case to share?

Submit your case report today

- Rapid peer review
- Fast publication
- PubMed indexing
- Inclusion in Cases Database

Any patient, any case, can teach us something



www.casesnetwork.com