Journal of Medical Case Reports



Open Access Case report

Six years survival on imatinib with no disease progression after diagnosis of metastatic duodenal gastrointestinal stromal tumour: A case report

Sayantan Bhattacharya*1, Amit Kumar Choudhury2, Srinivasan Ravi2, John Morrissey³ and George Mathew¹

Address: ¹Department of General Surgery, George Eliot Hospital, College Street, Nuneaton, Warwickshire CV10 7DJ, UK, ²Department of General Surgery, Victoria Hospital, Whinney Heys Road, Blackpool, Lancashire FY3 8NR, UK and ³Institute of Clinical Sciences, Warwick Medical School, Coventry CV4 7AL, UK

Email: Sayantan Bhattacharya* - rxsayantan@rediffmail.com; Amit Kumar Choudhury - timac4@gmail.com; Srinivasan Ravi - Mr.ravi@bfwhospitals.nhs.uk; John Morrissey - jmorrissey@grnleft.demon.co.uk; George Mathew - acm1914@hotmail.com * Corresponding author

Published: 18 April 2008 Received: 11 July 2007 Accepted: 18 April 2008 Journal of Medical Case Reports 2008, 2:110 doi:10.1186/1752-1947-2-110

This article is available from: http://www.jmedicalcasereports.com/content/2/1/110

© 2008 Bhattacharya et al: licensee BioMed Central Ltd.

This is an Open Access article distributed under the terms of the Creative Commons Attribution License (http://creativecommons.org/licenses/by/2.0), which permits unrestricted use, distribution, and reproduction in any medium, provided the original work is properly cited.

Abstract

Introduction: A duodenal Gastrointestinal Stromal Tumour (GIST) is a rare finding and until recently advanced disease had a poor prognosis. A PubMed search revealed no reports of more than five years survival of inoperable GIST on chemotherapy with WHO performance status zero.

Case Presentation: A 68 year old female was diagnosed with unresectable GIST in the duodenum with metastasis to liver, pancreas and omentum in November 2001. She was commenced on imatinib mesylate (Glivec) chemotherapy. This case report was prepared from the medical records and radiology reports. She had good tolerance with stable disease. After six years her CT scan showed no disease progression and her WHO performance status was zero.

Conclusion: This report supports the view that imatinib is a safe and effective drug in controlling disease progression in advanced metastatic GIST and plays an important role in improving the patient's quality of life.

Introduction

A duodenal tumour, especially a gastrointestinal stromal tumour (GIST), is a rare finding and until recently advanced disease had a poor prognosis. A PubMed search revealed only a few reports of prolongation of the lives of patients with advanced duodenal GIST by treatment with imatinib. The maximum length of follow up was 29 months [1] from diagnosis. A recent study suggested that the prognosis for unresectable and/or metastatic GIST is poor with few if any patients surviving more than five years [2].

Case Presentation

A previously fit and well, 68-year-old female presented in November 2001 with recent onset of epigastric discomfort, significant loss of appetite and melaena. She had also lost 5 kilos in weight over a three-week period. Over the previous few weeks, she was mostly confined to bed, as she was extremely lethargic.

Upper gastrointestinal endoscopy (Figure 1c) revealed a pre-ampullary tumour in the second part of the duodenum. Histology confirmed the tumour to be a GIST with

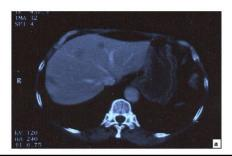

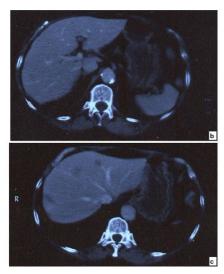

Figure I
Microscopy and Endoscopy pictures at diagnosis in
November 2001. a: shows pictures of H and E staining, b:
KIT positive staining c: Endoscopic findings.

more than 10 mitotic activities per 50 high power fields (HPF) (Figure 1a). The tumour was found to be positive for a deletion mutation in exon-11 (of the c-KIT exon) (Figure 1b). Computerised tomography (CT) of the abdomen showed multiple metastatic deposits in the liver (Figure 2a). At laparotomy the tumour was found to involve the liver, pancreas and omentum. A hard lump in the right paracolic gutter was inseparable from the right kidney. Owing to the extensive nature of the disease the abdomen was closed without any resection.

Oncology assessment recorded a WHO performance status of three (see Additional file 1). She was commenced on Imatinib Mesylate (Glivec) 400 mg once daily. By September 2002 her WHO performance status was zero. She had mild nausea but her appetite was normal and she had no urinary or bowel symptoms. Full blood counts and renal function tests were normal. Her liver function tests were abnormal even before treatment, probably a result of hepatic metastases, and this persisted.

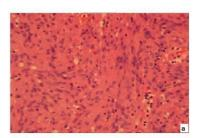



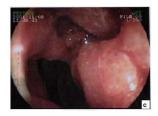

Figure 2 CT scan images. a: at diagnosis (November 2001) b and c: at the last follow up (in December 2007).

After 28 months of treatment she developed minor side effects including infrequent diarrhoea and watery painful eyes. Her regime was modified to four weeks on treatment with an off period for the next two weeks and this improved her symptoms. The daily dose remained at 400 mg. At her most recent review in December 2007 she remained symptomatically well. She was mobile and had no difficulties in performing her daily activities. She was followed up with a CT scan (Figure 2b and 2c) but she refused any further endoscopic investigations.

Discussion

GIST is a rare form of sarcoma arising either from the interstitial cells of cajal (ICCs) or from less differentiated stem cells. The ICCs are located in the muscle layer of the gastrointestinal tract. GIST can occur anywhere but mainly affects the stomach (60%), jejunum and ileum (30%), duodenum (4–5%), rectum (4%), colon and appendix (1–2%) and oesophagus (<1%) [3]. Rarely extra-gastrointestinal GIST occurs in the vicinity of the stomach or intestines [3]. The overall incidence has been estimated at 10–20 per million.

There has been extensive study of GIST to determine whether tumour size, mitotic activity and genetic characteristics predict disease progression. GISTs more than 5 cm in size, independent of mitotic rate, have a moderate risk for metastases, and all tumours with less than 5 mitoses per 50 HPFs have a high risk for metastases. Miettinen and Lasota reasoned that when data are analysed by regression models tumour size may appear to show greater predictive value because mitotic count reaches a 'saturation point' when counts exceed 10 per 50 HPFs [3].

Bearzi et al [4] reviewed 158 cases of GIST. Only 12% of patients with a mitotic count over 10 per 50 HPFs remained disease-free after surgery, and all patients with a mitotic count over 20 per 50 HPFs experienced recurrence. They argued that if the combination of size and mitotic count place a tumour in the high-risk category, then the mitotic count might be the more indicative variable.

Recent papers suggest a mutation found in a GIST may predict its likelihood of recurrence. Emile et al [5] and Martin et al [6] identified specific mutations within c-KIT exon 11 which were associated with metastasis and poor prognosis. Several papers have found that patients with deletions in exon-11 rather than substitutions or duplications have a greater probability of recurrence or metastasis than other GIST patients [7,8].

If these results are confirmed and expanded they could provide a rationale for identifying patients who need closer monitoring or perhaps adjuvant chemotherapy post-surgery to prevent recurrence rather than after the appearance of metastasis in line with guidance by the UK National Institute of Clinical Excellence (NICE; see Additional file 2).

Cell proliferation in a GIST is a result of the activation of growth factor receptors. KIT and platelet derived growth factor receptor alpha (PDGFRA) tyrosine kinases [9] are normally present on the ICCs. When the genes of these receptor cells are mutated activation take place without stimulation by the respective ligands (constitutive activation). This causes tumour growth.

Imatinib Mesylate (Glivec) is the first effective treatment for GIST. Imatinib binds to the intracellular activation pockets of the KIT and PDGFRA receptors in their inactive position, blocking their binding to ATP and preventing growth signals being sent, which stops disease progression. Drug response is related to the type of mutation of the c-KIT exon. Patients with the more common exon-11 mutation are most sensitive to imatinib [10] whereas patients with the exon-9-mutation, mostly found in those with small intestinal GIST, are the least sensitive [11].

The most commonly reported side effects of imatinib are nausea, diarrhoea, periorbital oedema, muscle cramps, fatigue, rash and headache. The most common serious adverse events are unspecified haemorrhage and neutropenia, each occurring in approximately 5% of patients (see Section 4.1.9 in [2]).

In our patient, imatinib was extremely effective in controlling the disease process. This was most likely a result of the type of mutation (exon-11) that was present in this tumour. The WHO performance status at diagnosis was three. Since September 2002, her WHO performance status has remained at zero. She had suffered from minor side effects of the drug like diarrhoea and watery painful eyes. She was reviewed in the oncology clinic and the change of regime to four weeks on and two weeks off the drug relieved these side effects.

Conclusion

There have been articles published on the effectiveness of imatinib but very few have shown a six-year disease-controlled survival with a good quality of life when extensive spread of the disease was apparent at diagnosis. NICE [2] guidance (see Additional file 2) suggests imatinib should only be used in patients with established metastases, unresectable disease or residual disease following surgery. The effectiveness of this drug is dependent on the type of mutation of the c-KIT exon. Knowledge of this mutation would thus help in assessing the prognosis of treatment. We believe our report supports the view that imatinib is a safe and effective drug in controlling disease progression in advanced metastatic GIST and plays an important role in improving the patient's quality of life.

List of abbreviations

GIST: Gastrointestinal Stromal Tumour, ICC: Interstitial Cells of Cajal, WHO: World Health Organization, HPF: High Power Field, ATP: Adenine Triphosphate

Competing interests

The authors declare that they have no competing interests.

Authors' contributions

SB and AKC were actively involved in the follow-up of the patient, obtained the consent from the patient and prepared the final version of manuscript. SR was the consultant colorectal and GI surgeon under whom the concerned patient was admitted and managed. He has important contributions in preparation of the final version of the manuscript. JM and GM had separately revised the final version of the manuscript before the last submission and had important contribution to the discussion section of the manuscript. All the authors have read and approved the final version of the manuscript.

Consent

Written informed consent was obtained from the patient for publication of this case report. A copy of the written consent is available for review by the Editor-in-Chief of this journal.

Additional material

Additional file 1

WHO scale for assessing the performance status of the patient. The table describes the WHO performance status in patients.

Click here for file

[http://www.biomedcentral.com/content/supplementary/1752-1947-2-110-S1.jpeg]

Additional file 2

NICE guidelines on Imatinib therapy in GIST. The table describes the NICE guidelines for using Imatinib mesylate in GIST patients.

Click here for file

[http://www.biomedcentral.com/content/supplementary/1752-1947-2-110-S2.jpeg]

References

- Sakakura C, Hagiwara A, Soga K, Miyagawa K, Nakashima S, Yoshikawa T, Kin S, Nakase Y, Yamaoka N, Sagara Y, Yamagishi H: Long-term survival of a case with multiple liver metastases from duodenal gastrointestinal stromal tumor drastically reduced by the treatment with imatinib and hepatectomy. World Journal of Gastroenterology 12(17):2793-7. 2006 May 7;
- National Institute for Clinical Excellence: Imatinib for the treatment of unresectable and/or metastatic gastro-intestinal stromal tumours. Technology Appraisal Guidance 86, Guidelines on GIST [http://www.nice.org.uk/TA086guidance].
- Miettinen M, Lasota J: Gastrointestinal stromal tumors: pathology and prognosis at different sites. Seminars in diagnostic pathology 2006, 23(2):70-83.
- 4. Béarzi I, Mandolesi A, Arduini F, Costagliola A, Ranaldi R: Gastrointestinal stromal tumor. A study of 158 cases: clinicopathological features and prognostic factors. Analytical and Quantitative Cytology and Histology/The International Academy of Cytology (and) American Society of Cytology 2006, 28(3):137-47.
- Emile JF, Tabone-Eqlinder S, Theou-Anton N, Lemoine A: Prognostic value of KIT exon II deletions in GISTs. Gastroenterology 2006, 131(3):976-8.
- 6. Martin J, Poveda A, Llombart-Bosch A, Ramos R, Lopez-Guerrero JA, Garcia del Muro J, Maurel J, Calabuig S, Guttierrez A, Gonzalez de Sande JL, Martinez J, De Juan A, Lainez N, Losa F, Alija V, Escudero P, Casado A, Garcia P, Blanco R, Buesa JM, Spanish Group for Sarcoma Research: Deletions affecting codons 557–558 of the c-KIT gene indicate a poor prognosis in patients with completely resected gastrointestinal stromal tumors: a study by the Spanish Group for Sarcoma Research (GEIS). Journal of clinical oncology 23(25):6190-8. 2005 Sep 1;
- Singer S, Rubin BP, Lux ML, Chen CJ, Demetri GD, Fletcher CD, Fletcher JA: Prognostic value of KIT mutation type, mitotic activity and histologic subtype in gastrointestinal stromal tumors. Journal of clinical oncology 20(18):3898-905. 2002 Sep 15;
- Andersson J, Bumming P, Meis-Kindblom JM, Sihto H, Nupponen N, Joensuu H, Oden A, Gustavsson B, Kindblom LG, Nilsson B: Gastrointestinal stromal tumors with KIT exon I I deletions are associated with poor prognosis. Gastroenterology 2006, 130(6):1573-81.
- Heinrich MC, Corless CL, Blanke CD, Demetri GD, Joensuu H, Roberts PJ, Eisenberg BL, von Mehren M, Fletcher CD, Sandau K, McDougall K, Ou WB, Chen CJ, Fletcher JA: Molecular correlates of

- imatinib resistance in gastrointestinal stromal tumors. *Journal of Clinical Oncology* **24(29)**:4764-74. 2006 Oct 10;
- Hornick JL, Fletcher CD: The role of KIT in the management of patients with gastrointestinal stromal tumours. Human Pathology 2007, 38(5):679-87.
- Lasota J, Miettinen M: KIT and PDGFRA mutations in gastrointestinal stromal tumors (GISTs). Seminars in diagnostic pathology 2006, 23(2):91-102.

Publish with **Bio Med Central** and every scientist can read your work free of charge

"BioMed Central will be the most significant development for disseminating the results of biomedical research in our lifetime."

Sir Paul Nurse, Cancer Research UK

Your research papers will be:

- available free of charge to the entire biomedical community
- peer reviewed and published immediately upon acceptance
- cited in PubMed and archived on PubMed Central
- yours you keep the copyright

Submit your manuscript here: http://www.biomedcentral.com/info/publishing_adv.asp

